Opisthorchiasis in the Russian Federation: An urgent public health problem

Rusya Federasyonu'nda opisthorchiasis: Acil bir halk sağlığı sorunu

Oksana BIBIK1 (ID), Mahmoud ABDELHAMID2 (ID), Shimaa SAMEEH3 (ID)

ABSTRACT

This review is to establish the role of opisthorchiasis in health care in the Russian Federation and assess the relevance of histological and histochemical methods in determining the effectiveness of drugs against genus Opisthorchis helminthes - causative agents of opisthorchiasis. The analysis of literature sources, and scientific articles on the study of opisthorchiasis, the spread of its pathogen and its significance for public health have been carried out. In 2018, more than 19 thousand cases of opisthorchiasis were registered in the Russian Federation (an indicator of 12.99 per 100 thousand of the population), which made up 79.5 % of all registered biohelminthiasis in the population. The disease of opisthorchiasis is characterized by a long course, proceeds with frequent exacerbations. The most serious complication is the cancer of the liver, bile ducts, and pancreas. The works of many authors reveal the connection and high incidence of cholangiocarcinoma with the incidence of opisthorchiasis in countries with endemic foci of invasion of representatives of the Opisthorchiidae family. Longterm opisthorchiasis invasion reduces the effectiveness of anthelmintic therapy and leads to the appearance of recurrent forms of the disease. Opisthorchis viverrini was officially recognized as a group one biological carcinogen by the International Agency for Research on

ÖZET

Bu derlemede, Rusya Federasyonu'ndaki sağlık hizmetlerinde opisthorchiasis'in rolü ortaya konulmuş opisthorchiasis'in etkeni olan Opisthorchis helmintlerine karsı ilacların etkinliğini belirlemede histolojik ve histokimyasal yöntemlerin uygunluğu değerlendirilmiştir. Bu Opisthorchiasis çalışmasında, patojeninin yayılması ve halk sağlığı icin önemi hakkındaki bilimsel makalelerin analizi yapılmıştır. 2018 yılında, Rusya Federasyonu'nda 19 binden fazla opisthorchiasis vakası kaydedilmiştir (nüfusun 100 binde 12.99'u), bu da nüfusta kayıtlı tüm biyohelmintiyazların %79,5'ini oluşturmaktadır. Opisthorchiasis hastalığı uzun bir seyir ile karakterizedir, sık alevlenmelerle ilerler. En ciddi komplikasyon karaciğer, safra kanalları ve pankreas kanseridir. Birçok yazarın çalışmaları, Opisthorchiidae ailesinin temsilcilerinin istilasının endemik odakları olan ülkelerde opisthorchiasis insidansı ile kolanjiokarsinomun yüksek insidansını ve bağlantısını ortaya koymaktadır. Uzun süreli opisthorchiasis istilası, antelmintik tedavinin etkinliğini azaltır ve hastalığın tekrarlayan formlarının ortaya çıkmasına neden olur. Opisthorchis viverrini, 2009 yılında Uluslararası Kanser Araştırmaları Ajansı tarafından birinci grup biyolojik kanserojen olarak resmen kabul edilmiştir. Opisthorchis felineus Linnaeus

¹Kemerovo State Medical University, Ministry of Health of the Russian Federation, Kemerovo, Russia ²Aswan University, Faculty of Veterinary Medicine, Department of Parasitology, Aswan, Egypt ³Assiut University, Faculty of Veterinary Medicine, Department of Parasitology, Assiut, Egypt



Iletişim / Corresponding Author: Mahmoud ABDELHAMID
Aswan University, Faculty of Veterinary Medicine, Department of Parasitology, Aswan - Egypt
E-posta / E-mail: mahmoud.ahmed2509@aswu.edu.eg

Geliş Tarihi / Received: 04.11.2021 Kabul Tarihi / Accepted: 12.05.2022 Cancer in 2009. The carcinogenic role of *Opisthorchis felineus* Linnaeus 1758 (Platyhelminthes, Cestodes, Opisthorchiidae) is not well understood. However, the life cycles, morphology, localization in the human body of *O. viverrini* and *O. felineus* are similar. In the list of studied drugs with opisthorchocidal action, special attention, and interest are paid to herbal products. Histological and histochemical methods of research confirmed the effectiveness of such herbal preparations as Ecorsol, Erlim and Artemisin against *Opisthorchis felineus*.

Key Words: Opisthorchiidae, opisthorchiasis, herbal preparations, cholangiocarcinoma, zoonosis, human health, Russia

1758'in (Platyhelminthes, Cestodes, Opisthorchiidae) kanserojen rolü iyi anlaşılmamıştır. Ancak *O. viverrini* ve *O. felineus*'un yaşam döngüleri, morfolojisi, insan vücudundaki lokalizasyonu benzerdir. Opisthorchocidal etkisi olan ilaçlar listesinde, bitkisel ürünlere özel dikkat ve ilgi gösterilmektedir. Histolojik ve histokimyasal araştırma yöntemleri, Ecorsol, Erlim ve Artemisin gibi bitkisel preparatların *Opisthorchis felineus*'a karşı etkinliğini doğrulamıştır.

Anahtar Kelimeler: Opisthorchiidae, opisthorchiasis, bitkisel preparatlar, kolanjiokarsinom, zoonoz, insan sağlığı, Rusya

INTRODUCTION

Foodborne parasites are a source of human parasitic infection. Zoonotic infections of humans arise from a variety of domestic and wild animals, including sheep, goats, cattle, camels, horses, pigs, boars, bears, felines, canids, amphibians, reptiles, poultry, and aquatic animals such as fishes and shrimp (1-4). Opisthorchiasis, from the group of biohelminthiasis, causes considerable damage to the health of the population (5-8). Most of the global area of opisthorchiasis is located on the territory of Russia (9, 10), the boundaries of which are expanding and, therefore, opisthorchiasis remains an urgent socially significant health problem, consistently occupying the 4th - 5th place among parasitic diseases annually (6). The significance of this trematodosis and its complications is determined by the fact that the long course of the disease, rapid in the rate and mass involvement of new contingents of the population in the process, significantly reduce the activity and life potential of the infested. The course of the disease in this nosology is often accompanied by chronicity of the process and irreversible complications, and in

some cases, it is fatal (11).

Opisthorchis viverrini Walb 1758 and Opisthorchis felineus Linnaeus, 1758 (Platyhelminthes, Cestodes, Opisthorchiidae) have long been recognized as the cause of serious problems with human health (12, 13). Opisthorchis viverrini is an endemic helminthiasis in Southeast Asia and a major public health problem in Thailand, Laos, Vietnam, and Cambodia (14, 15). Eight million people in Thailand and two million people in the Laos Democratic Republic have been estimated to be infected with O. viverrini (15). The population of these countries become infected with the causative agent of the disease as a result of eating fish containing larvae - metacercariae. In Thailand, this helminth affects 80% of the population. In the Russian Federation, Ukraine and Kazakhstan, the causative agent of the disease is mainly Opisthorchis felineus, which is confined to river systems (9, 16). According to our hypothesis, an increase in the flow of immigrants, the development of tourist travel and an increase in the import of fishery products contribute to the expansion of the boundaries of these helminthiases.

Infection with the causative agent of opisthorchiasis occurs when eating raw or insufficiently heat-treated infected river fish containing metacercariae of trematodes (17). The main source of *Opisthorchis* spp. eggs is domestic carnivores and omnivores (cats, dogs, and pigs), especially cats and dogs. Cats are considered a good indicator of the opisthorchiasis situation in different territories. Wild animals play an additional role (mink, sable, fox, ferret, wolf, water rat, beavers, muskrat, and bear) (18).

There are several endemic foci of opisthorchiasis morbidity in the Russian Federation. Almost all territories adjacent to the basins of rivers (Ob, Irtysh, Tom) and their tributaries. The basin of the rivers Ob and Irtysh is considered to be a large, tense, the most extensive and intense world focus of opisthorchiasis (19-21). The largest foci of opisthorchiasis morbidity are located in the Khanty-Mansiysk and Yamalo-Nenets Autonomous Okrug, as well as in the Tyumen, Tomsk, Omsk and Novosibirsk regions (22, 23). The reason for this spread lies in the presence of an extremely developed river floodplain, which provides conditions for the circulation of the pathogen and a number of other factors.

The study is devoted to the analysis of literary sources on the establishment of the role of opisthorchiasis in health care and the assessment of the relevance of histological methods in determining the effectiveness of drugs against helminths - the causative agents of opisthorchiasis. The official documentation of the annual reports presented on the official websites has been studied. Moreover, our filed studies and clinical determination of opisthorchiasis in the Russian Federation in relation to histological and histochemical methods of research confirmed the effectiveness of some herbal preparations.

EPIDEMIOLOGY OF OPISTHORCHIASIS IN THE RUSSIAN FEDERATION

According to the State report "On the state of sanitary and epidemiological well-being of the population in the Russian Federation", opisthorchiasis is consistently the leading biohelminthiasis,

remaining an urgent socially significant problem of the country's health (21). In 2018, more than 19 thousand cases of opisthorchiasis were registered in the country (indicator 12.99 per 100 thousand population), which was 79.5 % of the number of all registered biohelminthiasis among the population in 2018 (Fig. 1). When compared with 2017, more than 18.7 thousand cases were registered (12.79 per 100 thousand of the population); there is an increase in the disease of the population with opisthorchiasis in the country. However, the true number of patients with helminthiasis always significantly exceeds the data of official statistics. The high incidence of opisthorchiasis among the population is aggravated by social factors: an increase in the diet of the population of coastal towns and villages in the amount of fish and homecooked fish products (it is not possible to overcome the habits of the local population to eat raw fish); an increase in the number of amateur fishermen. According to laboratory studies, the proportion of detection of helminth larvae in fish in 2018 was 0.77 % and, when compared with previous years, the indicator is decreasing (Fig. 1) (in 2017 - 1.07 %, in 2016 - 1.26 %, in 2012 - 2.7 %, in 2008 - 2.8 %) (24).

The disease of opisthorchiasis is characterized by a long course, proceeds with frequent exacerbations. Chronic opisthorchiasis with a long course of the disease is accompanied by the development of a number of serious complications that require surgical treatment. The most serious complication is the cancer of the liver, bile ducts and pancreas (13, 25). Morphologically, up to 80 % of tumors are cholangiocarcinomas (26). The works of many authors reveal the connection and high incidence of cholangiocarcinoma with the incidence of opisthorchiasis in countries with endemic foci of Opisthorchis viverrini invasion (7, 27-30). This is confirmed by international epidemiological studies, according to which in the northern regions of Thailand, which are endemic foci of O. viverrini invasion, the incidence of cholangiocarcinoma reaches 96 cases per 100 thousand. Cholangiocarcinoma is considered

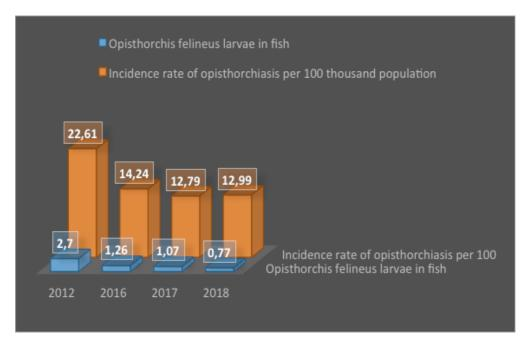

Figure 1. The proportion of detection of Opisthorchis felineus larvae in fish and the incidence rate of opisthorchiasis per 100 thousand populations in the Russian Federation (24).

a fatal tumor and is common in endemic areas where the causative agent of opisthorchiasis is present (31). The occurrence of primary liver cancer correlates with the duration and intensity of opisthorchiasis invasion. Prolonged and especially massive parasitic invasion is accompanied by pronounced dystrophic and necrotic changes in the walls of the biliary and pancreatic systems with pathological intensive regeneration of the epithelium and the formation of adenomatous growths, metaplasia of the epithelium up to cellular and tissue atypism. Cancer can develop 30 - 40 years after infection, and death occurs 3 - 6 months after diagnosis (5). Long-term opisthorchiasis invasion reduces the effectiveness of anthelmintic therapy and leads to the appearance of recurrent forms of the disease. Reinvasions and superinvasions constantly cause additional foci of proliferation and increase the risk of malignant degeneration of the bile duct epithelium. O. viverrini was officially recognized as a group one biological carcinogen by the International Agency for Research on Cancer (IARC) since 1994 (32). The carcinogenic role of *O. felineus* is still insufficiently understood (33). However, the life cycles, morphology, and localization in the human body of *O. viverrini* and *O. felineus* are similar. The mechanisms of induction of carcinogenesis by hepatic flukes have been established.

There are three ways of initiation of carcinogenesis by chronic invasion of Opisthorchis:

1. Immunoinflammatory pathway: in which an inflammatory immune response of the host organism develops in response to *Opisthorchis* antigens (34, 35). Chronic inflammation is characterized by prolonged stimulation of the cells of the immune system, a change in the profile of the cytokines they produce, as well as the migration of activated macrophages and polymorphonuclear leukocytes to the inflammation focus, which produce reactive oxygen species, proteolytic enzymes, and growth factors. The presence of these products in the focus of inflammation leads to the development of cholangiocarcinoma (36).

- 2. A mechanical pathway: Due to the influence of flukes during feeding and movement, which disrupts the integrity of cholangiocytes and contributes to the maintenance of chronic inflammation. The adults of *Opisthorchis* spp. mechanically interfere with the normal outflow of bile, stagnant components, which interact with each other, as well as with reactive oxygen species in the inflammation focus, form endogenous carcinogens that have a mutagenic effect on cholangiocyte DNA (37-39).
- 3. The impact of secretory and excretory products of Opisthorchis on epithelial cells of the bile ducts: Adults of Opisthorchis spp. being near the epithelium of the bile ducts produce low molecular weight metabolic products that interact with the components of bile or with reactive oxygen species, penetrating through the membranes of cells of the epithelium of the bile ducts, have a toxic and carcinogenic effect on the owner. In the process of their vital activity, Opisthorchis spp. secrete many protein products (40). They can contribute to the creation of an oncogenic environment in the body, stimulating the proliferation of host cells, preventing apoptosis, causing hyperplasia and metaplasia of the epithelium of the bile ducts, contributing to the occurrence of cholangiocarcinoma (41, 42). However, the final mechanism of carcinogenesis in opisthorchiasis has not been studied.

At present, Praziquantel (Biltricid) is considered to be the only drug providing effective chemotherapy for opisthorchiasis (35). The effective action of Praziquantel on the *Opisthorchis* organism and their egg production has been confirmed by micromorphological and histochemical studies (6). Histological and histochemical methods make it possible to study in detail the micromorphology and change metabolism in the body of helminths exposed to the drug. These methods make it possible to evaluate the effect of the drug, to identify the ways of its penetration into the body of the parasite and to reveal the mechanism, providing an informative picture and confirming the possibility of its effectiveness against the causative

agent of the disease. The morphofunctional changes in organs and tissues of Opisthorchis felineus after the action of drugs from different chemical groups have been studied in sufficient detail (6, 43). The micromorphological picture of the organs and tissues of Opisthorchis was studied after the action of Chloxyl, Bitin-S, Meniclofolan, Hetolin, Mebendazole, Albendazole, Flubendazole, Mebendazole, Praziquantel, Azinox, Medamine, Biltricide. The authors, who studied the ways of penetration of drugs into the body of Opisthorchis, noted strong changes after the action of anthelmintics in the tegument, parenchyma, intestines and muscles of the suckers of the parasites. Histochemically, revealed a decrease in glycogen in the tissues of trematodes, the redistribution of proteins and fats. There are works to identify the effect of drugs on the body of Opisthorchis viverrini (44).

In the list of studied drugs with against Opisthorchis, special attention and interest is paid to herbal remedies, since when considering the activity of anthelmintics, the attention of researchers is directed not only to their helminthic action, but also to reduce toxicity (45). Herbal preparations have historically been the first remedies for the treatment of helminthiases; their composition does not allow parasites to adapt to them (46). Many anthelmintic herbal preparations can be used for a long time (from 2-3 months to a year) without harming the body of the host, which cannot be said about synthetic agents. Histological and histochemical research methods have confirmed the effectiveness of such herbal preparations as Ecorsol, Erlim and Artemisin against Opisthorchis felineus (24, 47).

Despite the significant advances achieved on theoretical and practical issues of human disease with opisthorchiasis and its causative agent, the tense epidemiological situation of the population for diseases caused by representatives of Opisthorchiidae, their carcinogenic effect on the human body emphasizes the importance of preventing opisthorchiasis, the need for its timely detection, treatment and requires further

research. In this regard, histological, histochemical and morphometric studies of tissues and organs of trematodes remain relevant and helping to elucidate the mechanism of action of anthelmitics allowing to establish the degree of structural disorders and predict their "reversibility " or " irreversibility ".

CONCLUSION

Analysis of literature sources showed that the epidemiological situation of the population for opisthorchiasis is tense and opisthorchiasis remains a serious health problem, not only in Russian

Federation, but also in the world. Representatives of Opisthorchiidae parasitizing in the hepatobiliary tract of the host, producing toxic and immunogenic waste products, disrupting cell metabolism, and are one of the factors contributing to the development of bile duct cancer. Histological and histochemical research methods used to study changes in the body of trematodes (*Opisthorchis*) that occur after the action of anthelmintic drugs are informative and allow you to establish the degree of effectiveness of the drug.

CONFLICT OF INTEREST

The authors declare no conflict of interest.

REFERENCES

- Dyab AK, Marghany ME, Othman RA, Abdelhamid M Abd-ella OH. Taenia saginata in man and cysticercosis in cattle and buffaloes in Aswan Governorate, Egypt. J Egypt Soc Parasitol, 2017; 47: 389-94.
- 2. Dyab AK, Marghany ME, Othman RA, Abdelhamid M, Abd-Ella OH. Hydatidosis of Camels and sheep slaughtered in Aswan governorate, southern Egypt. Russ J Parasitol, 2018; 12: 33-41.
- 3. Zolfaghari E, Purmonen S, Sukura A, Parkkila S. Surveillance and diagnosis of zoonotic foodborne parasites. Food Sci Nutr, 2018; 6: 3-17.
- 4. Sameeh S, Mahmoud AE, Monib MM, Eldeek HE. Latex agglutation test and PCR assays for diagnosis of Toxoplasma gondii infection in red meat producing animals in Aswan governorate, southern Egypt. Slov Vet Zb, 2021; 58 (Suppl 24): 281-88.

- Andrews RH, Sithithaworn P, Petney, TN. Opisthorchis viverrini: an underestimated parasite in world health. Trends Parasitol, 2008; 24: 497-501.
- 6. Bibik OI, Nacheva LV, Nesterok YA. Comparative micromorphlogical investigation of Opisthorchis felineus organs and tissues following the action of Mebendazole and Praziquantel in the experiment. 17th scientific conference on the "Theory and practice of struggle from parasitic diseases": 17-18 May 2016, Moscow, Russia, pp. 71-4.
- 7. Sripa B, Tangkawattana S, Brindley, PJ. Update on pathogenesis of opisthorchiasis and cholangiocarcinoma. Adv. Parasitol, 2018; 102: 97-113.
- 8. Almanfaluthi M, Widodo S, Suttiprapa S, Wongsaroj T, Sripa B. The burden of opisthorchiasis and leptospirosis in Thailand: A nationwide syndemic analysis. Acta Tropica, 20222; 26: 106-227.

- Be'er SA. Biology of the agent of opisthorchiasis. Moscow, KMK Scientific Publishing Partnership, 2005, 336.
- Mordvinov VA, Yurlova NI, Ogorodova LM, Katokhin AV. Opisthorchis felineus and Metorchis bilis are the main agents of liver fluke infection of humans in Russia. Parasitology international, 2012; 61: 25-31.
- **11.** Brazhnikova NA, Tolkaeva MV. Cancer of liver, biliary tracts and pancreas at chronic opisthorchosis. Bull. Sib. Med., 2002; 2: 71-7.
- 12. Saijuntha W, Sithithaworn P, Wongkham S, Laha T, Pipitgool V, Tesana S, et al. Evidence of a species complex within the food-borne trematode Opisthorchis viverrini and possible co-evolution with their first intermediate hosts. Inter J Parasitol, 2009; 37: 695-703.
- **13.** Bogdanov AO, Prokudina DV, Baykov AN, Saltykova IV. Molecular mechanisms that lead to cholangiocarcinoma, during chronic infection of liver flukes. Sib J Oncol, 2015; 6: 83-90.
- 14. Laha T, Sripa J, Sripa B, Pearson M, Tribolet L, Kaewkes S, et al. Asparaginyl endopeptidase from the carcinogenic liver fluke, Opisthorchis viverrini, and its potential for serodiagnosis. Inter J Infec Dis, 2009; 12: 49-59.
- 15. Sithithaworn P, Andrews RH, Petney TN, Saijuntha W, Laoprom N. The systematics and population genetics of Opisthorchis viverrini sensu lato: Implications in parasite epidemiology and bile duct cancer. Parasitol Int, 2012; 61: 32-7.
- Slepchenko S. Opisthorchis felineus as the basis for the reconstruction of migrations using archaeoparasitological materials. J Archaeol Sci, 2020; 33: 102-548.
- 17. Charoensuk L, Ribas A, Chedtabud K, Prakobwong S. Infection rate of Opisthorchis viverrini metacercariae in cyprinoid fish from the markets and its association to human opisthorchiasis in the local community in the Northeast Thailand. Acta tropica, 2022; 225: 106-216.

- **18.** Doanh PN, Nawa Y. Clonorchis sinensis and Opisthorchis spp. in Vietnam: current status and prospects. Trans R Soc Trop Med Hyg, 2016; 110: 13-20.
- Liberman EL, Medvedeva IN. Invasion rate of dominant cyprinid fish from the Lower Irtysh with metacercaria of the Opisthorchiidae family. Bull Astra Stat Tech Uni, 2017; 4: 37-42.
- **20.** Osipov AS, Smolin VV, Smolina NV. Parasitic hazard of the cyprinid fish from the Lower and Middle Ob as fishing targets in 2016. Science, Educational Modeling and time, 2018; 2: 18-25.
- 21. Bibik OI, Kirsanova DV, Barsukova VI. Helminthiasis is much more common than it is customary to think about. "Organism and the environment of life": materials of 2nd interregional scientific-practical conference dedicated to the 205th birthday of Karl Frantsevich Ruleier, 2019, Kemerovo; 9-17.
- 22. Fedorova OS, Kovshirina YV, Kovshirina AE, Fedotova MM, Deev IA, Petrovskiy FI, et al. Opisthorchis felineus infection and cholangiocarcinoma in the Russian Federation: a review of medical statistics. Parasitol Int, 2017; 66: 365-71.
- 23. Maiurova AS, Kustikova MA. Estimation of infection with metacercariae of opisthorchid fishes of the Cyprinidae family in the Khanty-Mansi Autonomous Okrug-Yugra. Russian J Parasitol, 2019; 13: 56-66.
- 24. Bibik OI, Nesterok YA. Drugs of vegetable origin against opistorchosis. The organism and the environment of life (on the 206th anniversary of Karl Frantsevich Ruleier: materials of the III Interregional scientific-practical conference, 2020, Kemerovo; 25-9.
- 25. Deenonpoe R, Chomvarin C, Pairojkul C, Chamgramol Y, Loukas A, Brindley PJ, et al. The Carcinogenic Liver Fluke Opisthorchis viverrini is a Reservoir for Species of Helicobacter. Asian Pac J Cancer Prev, 2015; 16: 1751-58.
- 26. Sripa B, Leungwattanawanit S, Nitta T, Wongkham C, Bhudhisawasdi V, Puapairoj A, et al.. Establishment and characterization of an opisthorchiasis-associated cholangiocarcinoma cell line (KKU-100). World J Gastroenterol, 2005; 11 (22), 3392-97.

- Braconi C, Patel T. Cholangiocarcinoma: new insights into disease pathogenesis and biology. Infec Disease Clinic North Americ, 2010; 24: 871-84.
- 28. Mathema VB, Na-Bangchang K. Current insights on cholangiocarcinoma research: a brief review. Asia Pac J Canc Prev, 2015; 16: 1307-13.
- Yasri S, Wiwanitkit V. Contraception, opisthorchiasis, and cholangiocarcinoma. J Cancer Res Ther, 2018; 14: 820.
- Laithavewat L, Grundy-Warr C, Khuntikeo N, Andrews RH, Petney TN, Yongvanit P, et al. Analysis of a school-based health education model to prevent opisthorchiasis and cholangiocarcinoma in primary school children in northeast Thailand. Glob Health Promot, 2020; 27(1): 15-23.
- **31.** Khan SA, Toledano MB, Taylor-Robinson S.D. Epidemiology, risk factors, and pathogenesis of cholangiocarcinoma. HPB (Oxford), 2008; 10 (2):77-82.
- **32.** Sripa B, Brindley PJ, Mulvenna J, Laha T, Smout MJ, Mairiang E, et al. The tumorigenic liver fluke Opisthorchis viverrini- multiple pathways to cancer. Trends in Parasitol, 2012; 28: 395-407.
- Watanapa P, Watanapa WB. Liver flukeassociated cholangiocarcinoma. British J Surgery, 2009; 89: 962-70.
- **34.** Jing H, Lee S. NF-κB in cellular senescence and cancer treatment. Molec Cell, 2014; 37: 189-95.
- 35. Marcos LA, Terashima A, Gotuzzo E. Update on hepatobiliary flukes: fascioliasis, opisthorchiasis and clonorchiasis. Current Opinio Infect Dis, 2015; 21: 523-30.
- **36.** Pal S, Bhattacharjee A, Ali A, Mandal NC, Mandal SC, Pal M. Chronic inflammation and cancer: potential chemoprevention through nuclear factor kappa B and p53 mutual antagonism. J Inflamm, 2014; 11: 1-28.
- 37. Wonkchalee O, Boonmars T, Kaewkes S, Chamgramol Y, Pairojkul C, Wu Z, Juasook, A, Sudsarn P, Boonjaraspinyo S. Opisthorchis viverrini infection causes liver and biliary cirrhosis in gerbils. Parasitol Res, 2011; 109: 545-51.
- **38.** Jusakul A, Loilome W, Namwat N, Haigh WG, Kuver R, Dechakhamphu S, et al. Liver fluke-induced hepatic oxysterols stimulate DNA damage and apoptosis in cultured human cholangiocytes. Mutation Res, 2012; 731: 48-57.

- **39.** Hughes T, O'Connor T, Techasen A. Opisthorchiasis and cholangiocarcinoma in Southeast Asia: an unresolved problem. Inter J General Med, 2017; 10: 227-37.
- 40. Dechakhamphu S, Pinlaor S, Sitthithaworn P, Nair, Bartsch H, Yongvanit P. Lipid peroxidation and etheno DNA adducts in white blood cells of liver fluke-infected patients: protection by plasma alpha-tocopherol and Praziquantel. Cancer Epidemiol Biom Prev, 2010; 19: 310-18.
- 41. Pinlaor S, Hiraku Y, Yongvanit P, Tada-Oikawa S, Ma N, Pinlaor P, et al. iNOS dependent DNA damage via NF-kappa B expression in hamsters infected with Opisthorchis viverrini and its suppression by the antihelminthic drug Praziquantel. Inter J Cancer, 2006; 119: 1067-72
- **42.** Wehbe H, Henson R, Meng F, Mize-Berge J, Patel T. Interleukin-6 contributes to growth in cholangiocarcinoma cells by aberrant promoter methylation and gene expression. Cancer Res, 2006; 66: 10517-24.
- 43. Nacheva LV, Bibik OI, Nesterok YA. Pathomorphology of Opisthorchis felineus organs and tissues following Biltrycide treatment of golden hamsters at experimental O. felineus infection. Theory and practice of controlling parasitic diseases: materials of the reports of a scientific conference, 2014, Moscow, 15: 179-81.
- **44.** Lovis L, Mak TK, Phongluxa K, Ayé SP, Vonghachack Y, Keiser J. Efficacy of Praziquantel against Schistosoma mekongi and Opisthorchis viverrini: a randomized, single-blinded dosecomparison trial. PLoS One, 2012; 6: 17-26.
- **45.** Babaeva EU, Chernyishova ES, Nikolaeva SA. At helminthic invasion complex use synthetic anthelmintic and herbal preparations. J People & Friendship Univ Medic, 2015; 2: 93-9.
- **46.** Shchekina EG. Helminthiases: a modern view on the problem. Pharmaceutics, 2007; 12: 30-4.
- **47.** Nacheva LV, Bibik OI. The study of the opisthorchocidal action of a phytopreparation Artemisin. Materials of the XXVII inter-university scientific and practical conference on problems of biology and medical parasitology, 2000, St. Petersburg, pp. 5-6.