Spinal accessory nerve palsy following gunshot injury: a case report

Ateşli silah yaralanmasına bağlı spinal aksesuar sinir palsi: Olgu sunumu

Serdar KABATAŞ,¹ Yusuf BAYRAK,² Erdinç CİVELEK,³ Salih Murat İMER,³ Tanju Kemal HEPGÜL³

Injuries to the spinal accessory nerve are rare and mostly iatrogenic. Pain, impaired ability to raise the ipsilateral shoulder, and scapular winging on abduction of the arm are the most frequently noted clinical manifestations. As a seldom case, a 20 year-old male with spinal accessory nerve palsy after penetrating trauma by gunshot was reported. Three months after the injury, he was complaining about left arm pain in abduction to shoulder level and a decreased range of movement. On physical examination, wasting of the left trapezium with loss of nuchal ridge and drooping of the shoulder were found. On neurological examination of the left trapezius and sternomastoid muscles, motor function were 3/5 and wide dysesthesia on the neck, shoulder and arm was present. The bullet entered just above the clavicle and exited from trapezium. Radiological studies were normal, where electromyography (EMG) showed neuropathic changes. Surgical exploration showed the intact nerve lying on its natural course and we performed external neurolysis for decompression. The postoperative period was uneventful. Dysesthesia has diminished slowly. He was transferred to physical rehabilitation unit. In his clinical control after 3 months he had no dysesthesia and neurological examination of the left trapezius and sternomastoid muscles motor function were 4/5. EMG showed recovery in the left spinal accessory nerve.

Key Words: Decompression; gunshot injury; spinal accessory nerve; injury, neurolysis.

Spinal aksesuar sinir yaralanmaları seyrek görülür ve çoğunlukla iyatrojeniktir. Ağrı, aynı taraf omuzun kaldırılmasında güçlük ve kol abdüksiyonunda skapular kanatlanma, en sıklıkla görülen klinik bulgulardır. Ender rastlanan bir olgu olması nedeniyle, 20 yaşında, ateşli silaha bağlı penetran yaralanma sonrasında spinal aksesuar sinir palsili bir erkek olgu sunuldu. Yaralanmadan üç ay sonra, sol kolunu omuz hizasına kadar abdüksiyona getirdiğinde ağrı ve harekette kısıtlılıktan şikayetçiydi. Fiziksel incelemesinde sol trapez kası erimiş ve omuzu düşmüş şekildeydi. Nörolojik incelemede sol trapez ve sternokleidomastoid kaslarının motor fonksiyonları 3/5 idi; boyun, omuz ve kolda yaygın dizestezi vardı. Mermi, klavikulanın üzerinden girip, trapez kasından cıkmıstı, Radvolojik incelemeler normaldi fakat elektromiyelografi'de (EMG) nöropatik değişiklikler saptandı. Cerrahi eksplorasyonda sinirin trasesi boyunca doğal seyirini izlediği görüldü ve dekompresyon amaçlı eksternal nörolizis yapıldı. Ameliyat sonrası sorunsuz geçti. Dizestezi ilerleyen günlerde kayboldu. Fizik tedavi de uygulanan hastanın üç ay sonraki kontrol muayenesinde motor fonksiyonlar 4/5 idi ve EMG'de sol spinal aksesuar sinirde ivilesme saptandı.

Anahtar Sözcükler: Ateşli silah yaralanması; dekompresyon; spinal aksesuvar sinir; yaralanma, nörolizis.

Injury to the spinal accessory nerve is most commonly reported following surgical procedures in or around the posterior triangle of the neck. Many other causes of spinal accessory nerve palsy (SANP) have been reported.^[1]

We report a case of SANP following gunshot injury which has been reported rarely, to our knowledge.

CASE REPORT

A 20-year-old man was referred to outpatients' clinic, with complaints of asymmetry of the shoulders, pain on abducting the left arm to shoulder level and a decreased range of movement. This had developed after gunshot injury three months before. Physical examination demonstrated marked wasting

Departments of 'Neurosurgery and 'Thoracic Surgery, Elazığ Military Hospital, Elazığ, 'Department of Neurosurgery, Istanbul University, Istanbul Faculty of Medicine, Istanbul, Turkey. 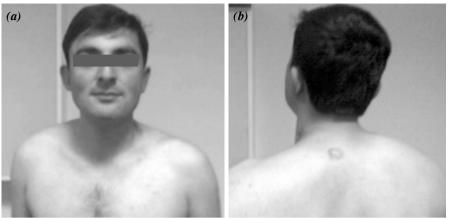

Fig. 1. (a,b) Anterior and posterior perspectives demonstrating wasting of the left trapezius with loss of the nuchal ridge, drooping of the shoulder and the bullet entered just above the clavicle and exited trapezium.

of the left trapezium with loss of the nuchal ridge and drooping of the shoulder. The bullet entered just above the clavicle and exited from trapezium (Fig. 1a, b). Active movements were restricted to 90 abduction and flexion due to pain. He had a full range of passive movements, the rotator cuff was intact and neurological examination of the left trapezium and sternomastoid muscles' motor function were 3/5. He complained of wide dysesthesia on the neck, shoulder and arm. Plain radiographs and magnetic resonance image (MRI) scan were normal. EMG study showed a delay in the motor potentials of the left spinal accessory nerve consistent with neuropathic changes. Surgical exploration showed the intact nerve lying on its natural course and we performed external neurolysis for decompression (Fig. 2). There

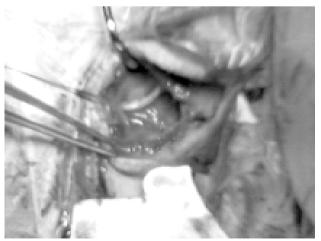

Fig. 2. The intact nerve lying on its natural course on surgical exploration.

was no complication at the postoperative period (Fig. 3). Dysesthesia has diminished following the days after operation. He was discharged after a week. He was transferred the physical rehabilitation unit. In his clinical control after three months he had no dysesthesia and neurological examination of the left trapezius and sternomastoid muscles' motor function were 4/5 (Fig. 4). EMG showed recovery in the left spinal accessory nerve, as well.

DISCUSSION

The accessory nerve arises from two different locations. The cranial component arises from the nucleus ambiguous, and the spinal component arises from the anterior horn cells of the first five cervical spinal root levels. The spinal accessory nerve is solely motor nerve that supplying both the muscles of trapezium and sternocleidomastoid. It's branches are passing deep to the posterior belly of digastric muscle to supply the muscle of sternocleidomastoid. At the junction of the superior and middle thirds of the posterior border of the sternocleidomastoid, it traverses the posterior triangle of the neck superficial to the deep fascia to supply the trapezium. The spinal

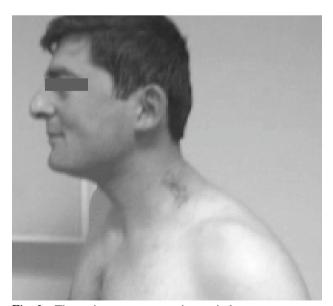

Fig. 3. The patient at postoperative period.

Cilt - Vol. 14 Sayı - No. 1



Fig. 4. The patient's neurological examination three months after the operation.

accessory nerve can be entrapped at various sites along its course. It is vulnerable to injury by tumors at the base of the skull, fractures involving the jugular foramen or blunt/penetrating injuries to the neck. Injuries to the spinal accessory nerve root are rare but well documented. Case reports and series document the commonest cause of accessory nerve palsy as iatrogenic from cervical lymph node biopsy in the posterior triangle.[2] Other causes include penetrating injuries to the neck and amyotrophic neuralgie.[3] The diagnosis may be difficult in the early stage as symptoms are vague and there are few physical signs. Persistent pain and dysfunction around the neck and shoulder six weeks following cervical lymph node biopsy merits electromyography studies. Lacerations in the posterior triangle warrant exploration to exclude nerve injury, as the consequence of a missed lesion is chronic pain and disability.

The prognosis is still unclear and those caused by blunt trauma or of spontaneous onset have a better outcome. Electromyography shows that spontaneous nerve regeneration does occur after complete axonal degeneration from amyotrophic neuralgie or unknown causes, but recovery is incomplete following iatrogenic injuries. The timing of surgical intervention is different. Small surgical series show good recovery from exploration and neurolysis or end to end repair at an average of 3-12 months. Department of physical therapy after surgery. The aims of physical therapy are to decrease pain, to normal-

ize joint range of motion and muscle strength, and to facilitate return of the patient to their premorbid activity level. [1] Some suggest that surgical repair of the nerve is hopeless after 6 months as the paralyzed trapezium is unable to regain sufficient function. Salvage procedures include nerve graft and tendon transfer of levator scapulae and rhomboid major and minor [2,10-12]

In addition, electro diagnostic studies can be used to confirm the clinical diagnosis and to follow recovery of the nerve. ^[1] We also used these techniques to avoid overlooking hinds of trapezium weakness. The results confirm our surgical findings.

We suggest that surgical exploration of spinal accessory nerve palsy may lead to more effective pain relief and a better functional outcome.

REFERENCES

- 1. Bodack MP, Tunkel RS, Marini SG, Nagler W. Spinal accessory nerve palsy as a cause of pain after whiplash injury: case report. J Pain Symptom Manage 1998;15:321-8.
- Ogino T, Sugawara M, Minami A, Kato H, Ohnishi N. Accessory nerve injury: conservative or surgical treatment? J Hand Surg [Br] 1991;16:531-6.
- 3. Vandeweyer E, Goldschmidt D, de Fontaine S. Traumatic spinal accessory nerve palsy. J Reconstr Microsurg 1998;14:259-61.
- 4. Berry H, MacDonald EA, Mrazek AC. Accessory nerve palsy: a review of 23 cases. Can J Neurol Sci 1991;18:337-41.
- 5. Petrera JE, Trojaborg W. Conduction studies along the accessory nerve and follow-up of patients with trapezius palsy. J Neurol Neurosurg Psychiatry 1984;47:630-6.
- 6. Wiater JM, Bigliani LU. Spinal accessory nerve injury. Clin Orthop Relat Res 1999;(368):5-16.
- Novak CB, Mackinnon SE. Treatment of a proximal accessory nerve injury with nerve transfer. Laryngoscope 2004;114:1482-4.
- 8. Kim DH, Cho YJ, Tiel RL, Kline DG. Surgical outcomes of 111 spinal accessory nerve injuries. Neurosurgery 2003;53:1106-13.
- Nason RW, Abdulrauf BM, Stranc MF. The anatomy of the accessory nerve and cervical lymph node biopsy. Am J Surg 2000;180:241-3.
- 10. Harpf C, Rhomberg M, Rumer A, Rainer C, Hussl H. Iatrogenic lesion of the accessory nerve in cervical lymph node biopsy. Chirurg 1999;70:690-3.
- 11. Williams WW, Twyman RS, Donell ST, Birch R. The posterior triangle and the painful shoulder: spinal accessory nerve injury. Ann R Coll Surg Engl 1996;78:521-5.
- 12. Bigliani LU, Compito CA, Duralde XA, Wolfe IN. Transfer of the levator scapulae, rhomboid major, and rhomboid minor for paralysis of the trapezius. J Bone Joint Surg [Am] 1996;78:1534-40.

78 Ocak - *January* 2008