## Pulmonary artery dissection due to idiopathic pulmonary artery aneurysm: computed tomography findings

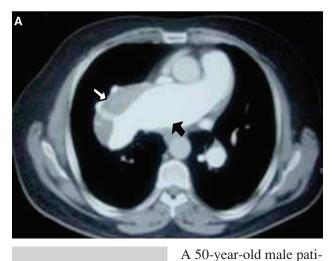

ent admitted to our hos-

pital due to dyspnea,

sweating, and vomiting.

Physical examination re-

vealed a blood pressure of 170/95 mmHg and

heart rate of 115 be-

ats/min which was in si-

nus rhythm . Auscultati-

on also indicated increa-

sed second heart sound.

Respiratory examination showed rhonchus in both

Yalcin Velibey, M.D., Servet Altay, M.D., Nazmi Calik, M.D., Sinan Sahin, M.D.\*

Siyami Ersek Thoracic and Cardiovascular Surgery Training and Research Hospital, Cardiology Clinic, Istanbul; \*Department of Radiology

basal segments of the lungs. Chest x-ray showed also cardiomegaly and significant dilatation of the right pulmonary artery. A serum D-dimer level of 1810 ng/dL (range: 0-350 ng/dL) was found in the blood analysis which was performed in the emergency unit. With these findings, pulmonary embolism was suspected initially. However, the patient was sent to the Cardiovascular Surgery Unit for comprehensive evaluation when the contrast computed tomography showed an aneurysmatic dilatation of 5.8 cm and resulting chronic pulmonary artery dissection (Figures A-C). Patient evaluation showed no need for surgery and the patient was given medical treatment and follow-up in the Cardiovascular Surgery Clinic at a regular basis. İdiyopatik pulmoner arter anevrizması zemininde gelişen pulmoner arter diseksiyonu: Bilgisayarlı tomografi bulguları

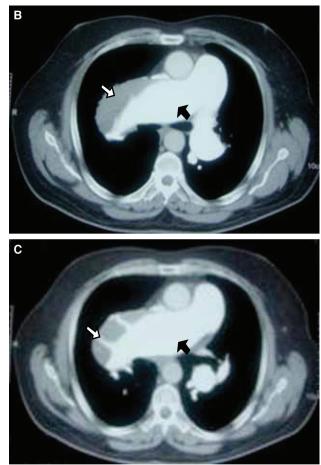

We also did not detect a comborbid congenital heart disease. The patient to whom the medical treatment was given was sent to the Rheumatology Clinic to investigate connective tissue disease. The evaluation showed that Behcet's disease, Hughes-Stovin syndrome, Marfan syndrome and other connective tissue diseases were absent. Evaluation for infectious diseases also eliminated the conditions which were likely to result in pulmonary artery dissection such as syphilis, bacterial endocarditis and tuberculosis. The patient who had no history of trauma was considered to have pulmonary artery dissection due to idiopathic pulmonary artery aneurysm.

**Figures. (A-C)** Contrast computed tomography showing an aneurysmatic dilatation of 5.8 cm in the right main pulmonary artery (black arrows) and resulting chronic pulmonary artery dissection (thrombotic closure of false lumen, white arrows).