Subvalvular pulmonary stenosis, right ventricular hypertrophy and patent foramen ovale

Kapak seviyesi altında pulmoner darlık, sağ ventrikül hipertrofisi ve foramen ovale açıklığı

Orhan Doğdu[#]
Oğuzhan Baran
Ömer Karaduman
Mikail Yarlıoğlues

Department of Cardiology, Medicine Faculty of Erciyes University, Kayseri A 31-year-old woman presented with dyspnea on effort. Her family history and past history were unremarkable. Her blood pressure was 132/78 mmHg and pulse rate was 94/min with a regular rhythm. Physical examination revealed a harsh, grade 2/6 systolic ejection murmur, most prominent over the

fourth intercostal space and left ventricular border. The chest X-ray disclosed mild cardiomegaly (cardiothoracic ratio 55%) without pulmonary congestion, and pulmonary vascularity was normal. Her electrocardiogram and transthoracic echocardiography showed right ventricular hypertrophy. Continuous wave Doppler revealed a maximum velocity of 4.9 m/sec which corresponded to a pressure gradient of 97 mmHg between the right ventricle and the distal portion of the right ventricular outflow tract (RVOT). Transesophageal echocardiography showed obstruction and a systolic jet in the RVOT (Fig. A, B), as well as a patent foramen ovale. Computed tomography angiography showed narrowing of the lower part of the RVOT (Fig. C). The patient refused cardiac catheterization, so medical treatment with a beta-blocker was initiated and she was discharged with follow-up.

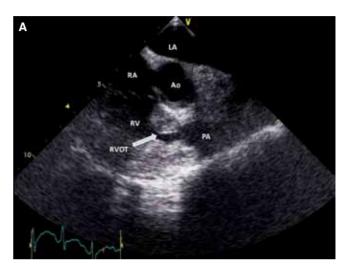

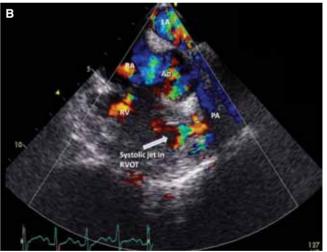

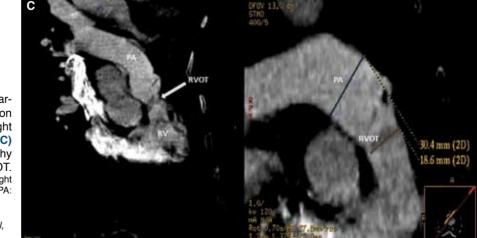

Figures. Transesophageal echocardiograms showing (A) obstruction and (B) a systolic jet in the right ventricular outflow tract (RVOT). (C) Computed tomography angiography showing obstruction in the RVOT. LA: Left atrium; LV: Left ventricle; AA: Right atrium; RV: Right ventricle; Ao: Aorta; PA: Pulmonary artery.

[#]Current affiliation: Yozgat State Hospital, Yozgat