Rapid progression of acquired amegakaryocytic thrombocytopenia to myelodysplastic syndrome: case report

Mehmet Ali ERKURT¹, Emin KAYA¹, Murat BARAN², Ece YİTMEN², Soner ŞENEL², İrfan KUKU¹, İsmet AYDOĞDU¹

¹ Department of Hematology, İnönü University School of Medicine, ² Department of Internal Medicine, Inönü University School of Medicine, Melatva, T

² Department of Internal Medicine, Inönü University School of Medicine, Malatya, TURKEY

Turk J Haematol 2005;22(4): 205-208

Received: 01.03.2005 Accepted: 26.05.2005

ABSTRACT

Acquired amegakaryocytic thrombocytopenia (AAT) is a rare disease characterized by severe thrombocytopenia due to selective reduction or absence of megakaryocytes in the bone marrow. More commonly, patients with AAT have additional hematologic abnormalities such as macrocytosis or dyserythropoiesis, abnormalities which may predict progression to aplastic anemia or myelodysplasia. A 52-year-old female was admitted to hospital with mucosal and gingival bleeding. Megakaryocytes were not seen on the bone marrow aspiration and biopsy. AAT was diagnosed. Although she was treated with immunosuppressive therapy including prednisolone and cyclosporine, her disease progressed to myelodysplastic syndrome. She died at the third month of diagnosis because of cerebral bleeding.

Key Words: Acquired amegakaryocytic thrombocytopenia, Myelodysplastic syndrome.

ÖZET

Akkiz amegakaryositik trombositopeninin miyelodisplastik sendroma hızlı dönüşümü: Olgu sunumu

Kazanılmış amegakaryositik trombositopeni kemik iliğinde megakaryositlerin yokluğu ve periferde izole trombositopeni ile seyreden nadir bir hastalıktır. Kazanılmış amegakaryositik trombositopenili hastalara sıklıkla makrositozis ve diseritropoezis gibi hematolojik anormallikler eşlik eder. Bu anormallikler aplastik anemi ve miyelodisplazi gelişiminin habercisi olabilir. Elliiki yaşındaki kadın hasta mukoza ve diş eti kanamasıyla başvurdu. Kemik iliği aspirasyon ve biyopsi incelenmesinde megakaryositlerin görülmemesi üzerine kazanılmış amegakaryositik trombositopeni tanısı kondu. İmmünsüpresif tedaviye (prednizolon ve siklosporin) cevap vermeyen hastada miyelodisplastik sendrom gelişti. Hasta tanıdan üç ay sonra intrakranial kanama nedeniyle öldü.

Anahtar Kelimeler: Kazanılmış amegakaryositik trombositopeni, Miyelodisplastik sendrom.

INTRODUCTION

Acquired amegakaryocytic thrombocytopenia (AAT) is a rare disease characterized by severe thrombocytopenia due to selective reduction or absence of megakaryocytes in the bone marrow^[1,2]. It may be a primary disorder or may be seen in aplastic anemia (AA), preleukemia, systemic lupus erythematosus (SLE) and nutritional B_{12} deficiency^[3-8].

Acquired clonal cytogenetic abnormalities also lead to AAT and may indicate an **unrare** progression to AA or myelodysplastic syndrome (MDS). Under these circumstances, macrocytosis or dyserythropoiesis often accompanies AAT^[4]. Especially the differentiation from a unilineage MDS seems to be very difficult^[9].

Study trials that evaluated immunosuppressive treatment of AAT with antilymphocyte globulin (ALG) or antithymocyte globulin (ATG) combined with cyclosporine showed effectiveness in patients^[10,11].

We describe a case of AAT that evolved into MDS within three months of initial symptoms.

CASE REPORT

A 52-year-old female who presented in March 2004 was admitted to hospital with oral mucosal and gingival bleeding. She had no pain, fever, chills, or melena. She had recurrent mucosal and nasal bleeding for five years. Medical history revealed diabetes mellitus, and no allergies or B-symptoms (fever, weight lose and sweating). Familial history was unremarkable. There was no history of viral infection, alcohol intake, intoxication, deficiency of vitamin B_{12} , connective tissue disease or other autoimmune diseases. On physical examination, upper mucosal and gingival bleeding were observed. She had no hepatosplenomegaly or lymphadenopathy.

Initial complete blood cell count showed: white blood cell (WBC) count $11,300/\text{mm}^3$ with normal differential, hemoglobin 6.3 g/dL, hematocrit 18.3%, and platelets

 $7,000/\mu L.$ Mean corpuscular volume (MCV) was 109.5 fL, mean corpuscular hemoglobin (MCHb) 37.9 pg, and mean corpuscular hemoglobin concentration (MCHC) 34.6%. Mean platelet volume (MPV) was 7.3 fL, and reticulocyte count was 1.2%.

Peripheral blood smear showed macroovalocytosis, poikilocytosis, and moderate anisocytosis, with rare giant platelets. The bone marrow aspiration and biopsy showed normal cellularity and absence of megakaryocytes. Erythroid and myeloid cell lines showed normal maturation and there was no increase in lymphocytes and also no metastatic cells (Figure 1, x40). The bone marrow aspiration and biopsy were performed from different parts but results were unchanged. Bone marrow biopsy imprint with Prussian blue showed minimal iron collections in the interstitium without ring sideroblasts. Levels of serum folate, vitamin B_{12} , iron, total iron-binding capacity and ferritin were normal. In urine examination with Prussian blue, there was no iron excretion. Liver and renal function tests results were normal. Results of thyroid function tests were all within normal limits. Tests for antibodies to the human immunodeficiency virus (HIV), Epstein-Barr virus (EBV), cytomegalovirus (CMV), parvovirus B19 and serologic tests for hepatitis A, B, C, Salmonella, Brucella, toxoplasmosis, and syphilis were non-reactive. ANA, dsDNA and

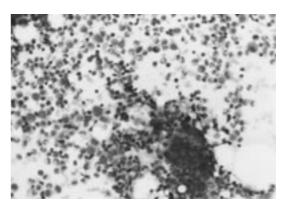

Figure 1. The bone marrow aspiration; normal cellularity and absence of megakaryocytes (wright stain 40x).

Turk J Haematol 2005;22(4):205-208

Coombs, tests were also negative. There was no immunologic destruction of platelets (CCI: $57,000/\mu$ L). Cytogenetic examination could not be performed due to financial problems. These findings led us to the dignosis of AAT.

Initially the patient was treated with methylprednisolone, 1 mg/kg/day, without any improvement in thrombocytopenia. While we proceeded with the prednisolone treatment, reducing it to a maintenance dose of 30 mg/day, after two weeks, treatment with oral cyclosporine was included at a dose of 600 mg/day. Due to the complaints of blurred vision, funduscopy was performed and revealed microhemorrhagia. During the first month, severe thrombocytopenia was still apparent and continuous transfusions of highly concentrated platelets were required. The patient became independent of platelet and red blood cell transfusions so she was discharged with methylprednisolone 32 mg/day and cyclosporine 600 mg/day p.o. One month later, she was readmitted with gingival bleeding and acneiform lesions on her face due to steroid treatment. Platelet count was $10,000/\mu$ L in whole blood. Danazol 400 mg/day was initiated, cyclosporine was decreased to 400 mg/day and steroid was stopped, but gingival bleeding persisted and she died the same night of spontaneous intracranial bleeding.

DISCUSSION

The disease is slightly predominant in the female population, and although it has been reported in a wide range of ages, most occurrences are in middle-aged or elderly patients. Bone marrow aspiration and biopsy specimens from these patients are relatively unremarkable, with the exception of a marked decrease in or absence of megakaryocytes. Clinically, patients have problems with easy bruising and bleeding and lack splenomegaly. Laboratory evaluation often shows normal red blood cell (RBC) count or mild anemia, elevated MCV, normal WBC count, and thrombocytopenia with normal MPV^[1,2]. Our

patient had a typical occurrence of AAT, with severe thrombocytopenia (7,000/µL), markedly decreased megakaryocytes, mucosal bleeding, absence of splenomegaly, macrocytosis, and normal platelet volume. Cause of anemia was explained due to sustained mucosal bleeding. While isolated thrombocytopenia after toxic exposure or with an immunogenic cause is relatively common and immunosuppressive treatment is effective, AAT remains a rare disease in the field of hematologic disorders. But even AAT seems to be, as postulated, more "a syndrome of diverse etiologies" than a singular disease entity^[12]. The pathogenesis of amegakaryocytic thrombocytopenic purpura (ATP) may involve a defect in the early progenitor cell of the megakaryocytic lineage as seen by the deficient number of megakaryocytic colonies that can be grown from the bone marrow aspirates of these patients and by the absence of small platelet glycoprotein bearing mononuclear cells which are progenitors of megakaryocytes^[13,14]. Serum from such patients is reported to contain appropriately enhanced megakaryocyte colony stimulating activity (CFU-M) in some, whereas it contains humoral inhibitor against CFU-M in others^[13,14]. Rapid disease progressions are not uncommon and amegakaryocytosis may impress as an early stage of AA or MDS. Especially the differentiation from an unilineage MDS seems very difficult, though new cytogenetic methods and defined pattern may support the accuracy of discrimination in the future^[9].

In our patient the cellularity of bone marrow was not decreased and erythroid cell line was hypercellular. This was secondary to the compensation of anemia. Thus, AA was excluded in our diagnosis due to the age discordance and unlineage MDS. We could not demonstrate a cytogenetic abnormality to confirm the diagnosis because no cytogenetic confirmation could be performed. In the literature, study trials that have evaluated immunosuppressive treatment of AAT with ALG or ATG, corticosteroids, cyclosporine, and danazol have shown effectiveness in patients^[9,10,12,14-16]. Unfortunately in this patient, there was no response despite the treatment with corticosteroids, cyclosporine and danazol.

This case emphasies the difficulties in the diagnosis of AAT and suggest that MDS AA can ensure in time in these patients and patients should be followed-up in this respect.

REFERENCES

- Gewirtz AM, Hoffman R. Human megakaryocyte production: cell biology and clinical considerations. Hematol Oncol Clin North Am 1990;4:43-64.
- Gewirtz AM, Hoffman R. Primary platelet production disorders. In: Hoffman R, Benz EJ Jr, Shattil SJ, et al (eds). Hematology: Basic Principles and Practice. New York: Churchill-Livingstone, 1991:205-10.
- George JN, Aster RH. Thrombocytopenia due to diminished or defective platelet production. In: Williams WJ, Beutler E, Ersler AJ, Lichtman NA (eds). Haematology. 4th ed. New York: Hill Publishing Co; 1991;1343-13451.
- Stoll DB, Blum S, Pasquale D. Thrombocytopenia with decreased megakaryocytes. Ann Intern Med 1981;94:170-5.
- Griner PH, Hoyer LW. Amegakaryocytic thrombocytopenia in systemic lupus erythematosus. Arch Int Med 1970;125:328-32.
- Nagasawa T, Sakurai T, Kashiwagi H, Abe T. Cellmediated amegakaryocytic thrombocytopenia associated with systemic lupus erythematosus. Blood 1986;67:479-83.
- Sakurai T, Kono I, Kabashima T. Amegakaryocytic thrombocytopenia associated with SLE successfully treated by a high-dose prednisolone therapy. Jpn J Med 1984;23:136-8.
- Ghos K, Sarode R, Verma N. Amegakaryocytic thrombocytopenia of nutritional vitamin B12 deficiency. Trop Geogr Med 1988;40:158-60.

- Felderbauer P, Ritter PR, Mattern D, Schmitz F, Bulut K, Ansorge N, Schmitt-Graeff A, Schmidt WE, Baier JE. Acquired pure megakaryocytic aplasia: a separate haematological disease entity or a syndrome with multiple causes. Eur J Haematol 2004;72:451-4.
- Benedetti F, de Sabata D, Perona G. T suppressor activated lymphocytes (CD8+/DR+) inhibit megakaryocyte progenitor cell differentiation in a case of acquired amegakaryocytic thrombocytopenic purpura. Stem Cells 1994;12:205-13.
- 11. Kurvaki T, Hagiwara T, Kafo T, et al. Presence of autoantibodies that can neutralize the biological activity of thrombopoietin in a patient with amegakaryocytic thrombocytopenic purpura. Blood 1998;92: 472a.
- Trimble MS, Glynn MF, Brain MC. Amegakaryocytic thrombocytopenia of 4 years duration: successful treatment with antithymocyte globulin. Am J Hematol 1991;37:126-7.
- Hoffman R, Bruno E, Elwell J, Mazur E, Gewirtz AM, Dekker P, Denes A, et al. Acquired amegakaryocytic thrombocytopenic purpura: a syndrome of diverse etiologies. Blood 1982;60:1173-8.
- Harjai K, Shah M, Pant A, Kale P, Pathare AV. Amegakaryocytic thrombocytopenic purpura. J Postgrad Med 1992;38:96-7.
- Hill W, Landgraf R. Successful treatment of amegakaryocytic thrombocytopenic purpura with cyclosporine. N Engl J Med 1985;312:1060-1.
- Kashyap R, Choudhry VP, Pati HP. Danazol therapy in cyclic acquired amegakaryocytic thrombocytopenic purpura: a case report; Am J Hematol 1999;60:225-8.

Address for Correspondence:

Mehmet Ali ERKURT, MD

Department of Hematology Inönü University School of Medicine Malatya, TURKEY

e-mail: maerkurt@inonu.edu.tr