

1. Quiz in Hematology

A 3-year-old boy presented with recurrent infections. Physical examination revealed hepatosplenomegaly, bilateral cervical lymphadenopathy, silvery gray hair, and bilateral nystagmus. Giant granules in lymphocytes, monocytes, and granulocytes were seen on blood smear (Figure A). Bone marrow aspirate exhibited erythrophagocytosis and numerous giant granules of predominantly myeloid lineage (Figure B). Examination of the hair showed an irregular distribution of large and small pigment clumps (Figure C).

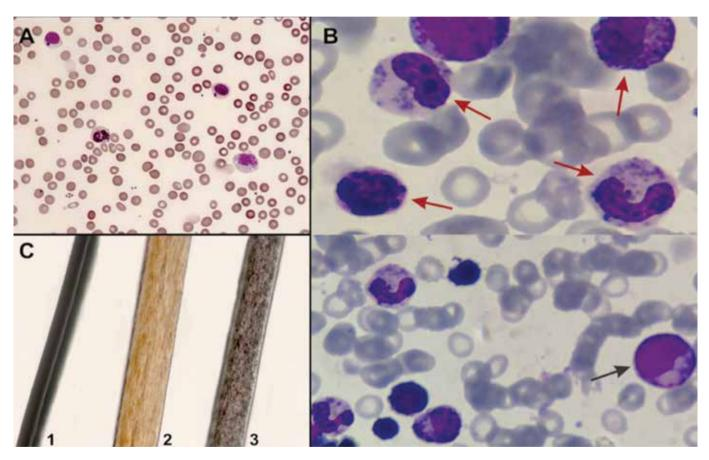

Figure A) Blood smear exhibiting giant granules in granulocytes and lymphocytes.

Figure B) Bone marrow aspirate smears showing giant lysosomal granules within myeloid precursors (red arrows) and hemophagocytosis (black arrow).

Figure C) 1) Normal dark hair, 2) normal blonde hair, 3) patient's hair.

Turk J Hematol 2014;31:209-210 Quiz in Hematology

Lysosomal Vesicles, Giant Granules, and Erythrophagocytosis in Chédiak-Higashi Syndrome Chediak-Higashi Sendromunda Lizozomal Veziküller, Dev Granüller ve Eritrofagositoz

Chédiak-Higashi syndrome (CHS) is a rare autosomal recessive disorder characterized by partial oculocutaneous albinism, recurrent infections, and mild bleeding tendency [1]. Mutations in the lysosomal trafficking regulator gene (LYST) localized to chromosome 1q42-q44 are responsible for the disease [2]. Lysosomes of hematopoietic cells, particularly granulocytes and monocytes, are enlarged to form vesicles [3]. Giant inclusions in hematopoietic cells are the most reliable diagnostic clinical criterion for CHS. The main differential diagnosis is Griscelli syndrome, a rare autosomal recessive disorder caused by mutations in the MYO5A or RAB27A genes. This syndrome also manifests with partial albinism and immunodeficiency and it progresses towards the accelerated phase as in CHS, but it differs from CHS in view of the absence of giant intracytoplasmic granules in the leukocytes or by genetic analysis [4,5]. Approximately 85% of CHS patients develop a lymphoproliferative infiltration called "accelerated phase" compatible with hemophagocytic lymphohistiocytosis [1].

Key Words: Chediak-Higashi syndrome, Giant granules, Erytrophagocytosis Anahtar Sözcükler: Chediak-Higashi sendromu, Dev granüller, Eritrofagositoz

Burçin Beken, Şule Ünal, Fatma Gümrük

Hacettepe University Faculty of Medicine, Department of Pediatrics, Ankara, Turkey

Phone: +90 90312 215 01 89 E-mail: burcinbeken@gmail.com

Received/Geliş tarihi : June 18, 2013 Accepted/Kabul tarihi : June 20, 2013

References

- Introne WJ, Westbroek W, Golas GA, Adams D. Chediak-Higashi syndrome. In: Pagon RA, Bird TD, Dolan CR, Stephens K, Adam MP, editors. GeneReviews™ [Internet]. Seattle, University of Washington, 1993-2014.
- Barbosa MD, Barrat FJ, Tchernev VT, Nguyen QA, Mishra VS, Colman SD, Pastural E, Dufourcq-Lagelouse R, Fischer A, Holcombe RF, Wallace MR, Brandt SJ, de Saint Basile G, Kingsmore SF. Identification of mutations in two major mRNA isoforms of the Chediak-Higashi syndrome gene in human and mouse. Hum Mol Genet 1997;6:1091-1098.
- 3. Introne W, Boissy RE, Gahl WA. Clinical, molecular, and cell biological aspects of Chediak-Higashi syndrome. Mol Genet Metab 1999;68:283-303.

- 4. Mancini AJ, Chan LS, Paller AS. Partial albinism with immunodeficiency: Griscelli syndrome: report of a case and review of the literature. J Am Acad Dermatol 1998;38:295-300.
- 5. Ménasché G, Pastural E, Feldmann J, Certain S, Ersoy F, Dupuis S, Wulffraat N, Bianchi D, Fischer A, Le Deist F, de Saint Basile G. Mutations in RAB27A cause Griscelli syndrome associated with hemophagocytic syndrome. Nat Genet 2000;25:173-176.