Turkish Journal of Cerebrovascular Diseases 2020; 26(3): 278-281 Turk | Cereb Vasc Dis doi: 10.5505/tbdhd. 2020.07769

Türk Beyin Damar Hastalıkları Dergisi 2020; 26(3): 278-281

CASE REPORT

OLGU SUNUMU

COVID-19 MAY INCREASE THE RISK OF ISCHEMIC STROKE: A CASE REPORT

Taskin GUNES

VM Maltepe Medicalpark Hospital, Neurology Clinic, Istanbul, TURKEY

ABSTRACT

A 72-year-old patient with well-controlled HT and a risk factor such as a coronary stent 20 years ago. In the 3rd week of the Corona virus infection, he had a stroke in the unusual localised micro-embolic watershed nature. However, no cardioembolic or cerebrovascular risk factor was detected in the etiological investigation of stroke, and there were no cerebrovascular complaints until this event. In the literature, there is a relationship between many viruses, especially varicella, and stroke in embolic nature. This case suggests that COVID-19 infection may also cause stroke or increase risk of stroke.

Keywords: Covid-19, coronavirus, ischemic stroke, microembolism.

COVID-19 İSKEMİK İNME RİSKİNİ ARTTIRMAKTA: OLGU BİLDİRİMİ

ÖZ

72 vasında, iyi kontrollü HT ve 20 yıl önce koroner stent gibi bir risk faktörü olan hasta. Corona yirüsü enfeksiyonunun 3. haftasında dağınık lokalizasonlu mikroembolik natürde borderzon tipte inme geçirdi. Ancak inmenin etyolojik arastırmasında herhangi bir kardiyoembolik yeya serebroyasküler risk faktörü saptanmadı, ayrıca bu olaya kadar herhangi bir serebrovasküler sikayeti de voktu. Literatürde basta varisella olmak üzere bircok virüs ile embolik natürde inme arasında ilişki saptanmıştır. Bu vaka COVID-19 enfeksiyonunun da inmeye neden olabileceği veya inme riskini arttırabileceğini düşündürmektedir.

Anahtar Sözcükler: Covid-19, koronavirus, iskemik inme, mikroemboli.

INTRODUCTION

As known viruses can cause temporary ischemic attacks or stroke (1). SARS-CoV-2 (2019nCoV) highly contagious and mortal pathogenic coronavirus and the growing evidence shows that coronaviruses can also invade the central nervous system and causes neurological diseases. In the presented case, he had an unusual localized embolic stroke in the 3rd week of corona virus infection, although he had no cardioembolic risk factor and no cerebrovascular complaints (TIA, amarosis fugax, stroke etc.) until this event.

CASE REPORT

A 72-year-old male patient has a history of coronary stent in 2000 and HT for 20 years. He uses metoprolol 25 mg 1x1 po, furosemide 40mg 1x1 po and clopidogrel 75 mg 1x1 po. The patient who had no previous respiratory complaints (asthma, COPD, etc.) applied to the hospital a few days after coming from France on February 21, due to cough and blood in sputum. In the Torax CT taken here, a mass lesion was detected in the right lower lobe of the lung (Figure 1a and 1b), levofloxacine 500 mg 1x1 and clarithromsyn 500

Address for Correspondence: Taskin Gunes MD. VM Maltepe Medicalpark Hospital, Neurology Clinic, Istanbul, Turkey.

Received: 07.04.2020

ORCID ID: Taskin Gunes 0000-0002-9343-0573.

This article should be cited as following: Gunes T. COVID-19 may increase the risk of ischemic stroke: A case report. Turkish Journal of Cerebrovascular Diseases 2020; 26(3): 278-281. doi: 10.5505/tbdhd.2020.07769

Phone: +90216 225 49 49 E-mail: taskingns@gmail.com Accepted: 13.05.2020

Gunes

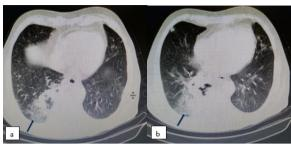

Figure 1a-b. A mass lesion extending to different levels of the lower right lobe of the lung (Ia and Ib) in Thoracic CT taken on February 22.

mg 2x1 were started, and biopsy was recommended due to possible cancer risk.

When fever and respiratory distress increased, thorax CT was requested again on March 19. In that thorax CT new glass view style lesions was added in the left (Figure 2a) and right (Figure 2b) upper lung lobe and CRP: 23.6 (0-0.5 mg/dl), sedimentation: 89 (0-15mm), amylase: 182 (20-160U/l), WBC: 13.9 (When 3.5-10 K/ul), lymphosite 7.7% (15-50%) in laboratuary results. Nature of new lesions and disease progression rate was resemble of Coronavirus disease-2019 (COVID-19). Then RNA PCR was performed for coronavirus and it result as positive.

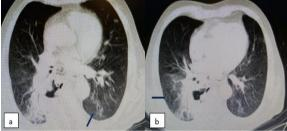

Figure 2a-b. New glass view style lesions was added in the left upper lung lobe (Ia) and right upper lung lobe (Ib) in Thoracic CT taken on March 19.

Hydroxichloroquine 200 mg 2x1 po+moxifloxasine 400 mg 1x1 IV theraphy+meropenem 1 gr 2x1 IV therapy started for coronavirus pneumonia. Later, on March 20, there was a short loss of consciousness while performing a tru-cat lung biopsy for the mass lesion that in right lower lung lobe. Glucose: 104 mg/dl, ECG: 87 beats/minute, sinus rhythm and BP: 130/85 mmHg were observed at the time of loss of consciousness. After awakening, weakness was detected in his left arm and leg of the patinets, and the right capsula interna, splenium, anterior cerebral artey (ACA) cerebral and middle artery (MCA) and

Turkish Journal of Cerebrovascular Diseases 2020; 26(3): 278-281

lenticlostriate arteries (LSA) and MCA (Figure 3a) and MCA and posterior cerebral artery (PCA) (Figure 3b) watersheed infarct (WS) area was detected in the diffusion weighted MRI (Figure 3c). In the first neurological evaluation the motor examination revealed 3/5 strength in the upper left extremity and 2/5 strength in the lower left extremity. In Torax CT taken on March 25, the lesion in the right lower lobe (Figure 4a) and right and left upper lobe (Figure 4b) lobe were regressed. Heart rate was recorded 100 beats/minute with sinus rhythm by 12 lead ECG and 24-hours 12 lead-ECG holter was in normal range, Echocardiographi was normal, carotisvertebral doppler USG flow was sufficient, and there was not stenosis. Then carotis and serebral MR angiogram performed and it was in normal range too. Glucose: 92mg/dl, LDL: 115.9 mg/dl, VLDL: 31,49 mg/dl, TG: 157 mg/dl, HDL: 24 mg/dl. COVID PCR turn to negative on March 28. And he had had very mild paresis in right side (-5/5 and 4/5) in last neurolgical examination. Of note. informed consent was signed by the patient for this report.

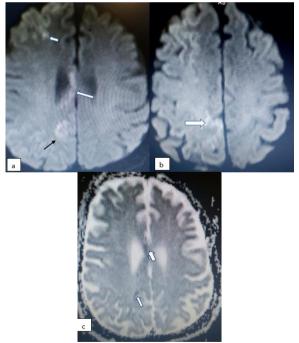

Figure 3a-b-c. In diffusion weighted MRI, right capsula interna and splenium(long white arrow), anterior cerebral artey (ACA) and middle cerebral artery(MCA) (short white arrow), lenticlostriate arteries (LSA) and MCA (blac arrow) (IIIa), MCA and posterior cerebral artery (PCA) (IIIb) watersheed infarct area was detected. Reduction areas seen in apparent diffusion coefficient (ADC) (IIIc).

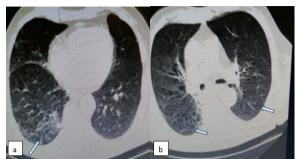

Figure 4a-b. In Torax CT taken on March 25, the lesion in the right lower lobe (IVa), right and left upper lobe (IVb) were regressed.

DISCUSSION AND CONCLUSION

Although there were some atherosclerotic risk factors (HT, coronary stent) in this case, the baseline cardiac rhythm was sinus echocardiographic evaluation and cerebrovascular evaluation (Doppler USG and MR angiogram) was normal and there was not any cerebral ischemic events history before. In addition, the type and distribution of the infarct had unusual pattern as multiple cortical watershed (CWS) infarcts and deep watershed area such as the capsular interna. While both embolic and hemodynamic mechanisms can cause CWS (2), hemodynamic impairment (HDI) mostly cause deep watershed (DWS) infarction, and this is most common in the rosary-like pattern in the centrum-semioval (2,3). These case made us think that the underlying coronavirus infection may be a primary factor or secondary facilitator in stroke. As it is known, stroke is one of the most common causes of mortality and morbidity in the World (4).

While diabetes, arteriosclerotic disease and hypertension are the most common causes of stroke, viruses can also cause temporary ischemic attacks and stroke (1). We are an important cause of stroke, especially in severe carotid disease (5), and both microembolism (ME) and HDI are considered to have a role in that infarcts (6).

SARS-CoV-2 (2019-nCoV) highly contagious and mortal pathogenic coronavirus, which appeared in Wuhan in December 2019. The growing for evidence this shows that coronaviruses are not always limited to the respiratory tract and can also invade the central nervous system that causes neurological diseases. In some patients with this COVID-19, neurological symptoms such as headache, nausea, anosmia and vomiting have been observed besides respiratory

diseases (7). SARS-CoV-2 (2019-nCoV) has many similiarities with viruses such as severe acute respiratory syndrome coronavirus (SARS-CoV) and Middle East respiratory syndrome coronavirus (MERS-CoV). SARS-CoV infection has also been reported to be severely infected in the brain stem from both patients and experimental animals in the brain (7).

When respiratory viruses can cause neurological damage by creating dysfunction of the cardiorespiratory center in the brain stem (8). Some coronaviruses have also been shown to spread in the lungs and lower respiratory tract to the medullary cardiovascular center via a mechanoreceptors and chemoreceptors synapseassociated route (7).

The old coronavirus type SARS - CoV enters human host cells via angiotensin converting enzyme 2(ACE2), which is expressed in the human airway epithelium, lung parenchyma, vascularendothel, kidney cells and small intestine cells. It is believed that a similar receptor is used in SARS - CoV2 (9). There are some finding as an increase of 3.5% for cardiac arrest and 2.4% for hemorrhagic stroke in MERS virüs infection (10).

Among the most well-known neuropathological viruses, human respiratory syncytial virus (hRSV), influenza virus (IV), coronavirus (CoV) and human metapneumovirus (hMPV) can cause febrile or non-febrile seizures, status epilepticus, encephalopathy and encephalitis. VZV, CMV and HIV has also been associated with stroke. VZV is the only virus with definitive evidence of ischemia or infarction in the cerebral arteries (11). While HIV and CMV have been found to infect smooth muscle cells in the coronary or renal arteries, it has been suggested that they may also be related to ischemia of the cerebral arteries (11). Mao et al. found that among severe COVID-19 patients, about 88% (78/88) had neurological symptoms such as acute cerebrovascular diseases and impaired consciousness in a 214-patient cohort (12).

As a result, a patient with advanced age, wellcontrolled HT and a risk factor such as coronary stent 20 years ago. But we could not find any cardiembolic or cerebrovascular risk faktor in work up and he had not any cerebrovascular complaints until this event. Herein, this case had unusual localized watershed stroke in the 3rd week of corona virus infection. And the lesions were mostly microembolic CWS type more than

Turkish Journal of Cerebrovascular Diseases 2020; 26(3): 278-281

Gunes

rosary-like DWS type, that more significant for HDI. This suggests that COVID-19 infection can cause or predispose to stroke especially in CWS type.

REFERENCES

- 1. Nagel M, Mahalingam R, Cohrs R, et al. Virus vasculopathy and stroke: An under-recognized cause and treatment target. Infect Disord - Drug Targets 2010; 10(2): 105-111.
- 2. Momjian Mayor I, Baron J.C. The Pathophysiology of watershed infarction in internal carotid artery disease. Stroke 2005; 36: 567–577.
- 3. Isaka Y, Nagano K, Narita M, et al. High signal intensity on T2-weighted magnetic resonance imaging and cerebral hemodynamic reserve in carotid occlusive disease. Stroke 1997; 28: 354–357.
- Lloyd Jones D, Adams R, Carnethon M, et al. Heart disease and stroke statistics - 2009 update. A report from the American heart association statistics committee and stroke statistics subcommittee. Circulation 2009;119(3):480-486.
- Ringelstein EB, Zeumer H, Angelou D. The pathogenesis of strokes from internal carotid artery occlusion. Diagnostic and therapeutical implications. Stroke 1983; 14(6): 867-875.
- Caplan LR, Hennerici M. Impaired clearance of emboli (washout) is an important link between hypoperfusion, embolism, and ischemic stroke. Arch Neurol 1998; 55(11): 1475-1482.
- Li YC, Bai WZ, Hashikawa T. The neuroinvasive potential of SARS-CoV2 may play a role in the respiratory failure of COVID-19 patients. J med virol 2020; 92(6): 552-555.

- 8. Matsuda K, Park CH, Sunden Y, et al. The vagus nerve is one route of transneural invasion for intranasally inoculated influenza A virus in mice. Vet Pathol 2004; 41(2): 101-107.
- Hamming I, Timens W, Bulthuis MLC, et al. Tissue distribution of ACE2 protein, the functional receptor for SARS coronavirus. A first step in understanding SARS pathogenesis. J Pathol 2004; 203(2): 631-637.
- Lee SY, Khang YH, Lim HK. Impact of the 2015 middle east respiratory syndrome outbreak on emergency care utilization and mortality in South Korea. Yonsei Med J 2019; 60(8): 796–803.
- Bohmwald K, Gálvez NMS, Ríos M, et al. Neurologic alterations due to respiratory virus infections. Front Cell Neurosci 2018; 26(12): 386.
- Mao L, Wang M, Chen S, et al. Neurological manifestations of hospitalized patients with COVID-19 in Wuhan, China: A retrospective case series study. medRxiv 2020; 77(6): 683-690.

Ethics

Informed Consent: Informed consent form was signed by the patient.

Copyright Transfer Form: Copyright Transfer Form was signed by the author.

Peer-review: Internally peer-reviewed.

Authorship Contributions: Surgical and Medical Practices: TG, Concept: TG, Design: TG, Data Collection or Processing: TG, Analysis or Interpretation: TG, Literature SearchTG, Writing: TG.

Conflict of Interest: No conflict of interest was declared by the author.

Financial Disclosure: The author declared that this study received no financial support.

Copyright © 2020 by Turkish Cerebrovascular Diseases Society Turkish Journal of Cerebrovascular Diseases 2020; 26(3): 278-281