

Robotic thoracic esophagectomy with radical lymphadenectomy: A preliminary study

✉ Afag Aghayeva,¹ ✉ İsmail Ahmet Bilgin,¹ ✉ Ebru Kırbyık,¹ ✉ Ahmet Demirkaya,²
✉ Erman Aytaç,¹ ✉ İsmail Hamzaoğlu,¹ ✉ Tayfun Karahasanoğlu,¹ ✉ Bilgi Baca¹

¹Department of General Surgery, Acibadem Mehmet Ali Aydınlar University Faculty of Medicine, İstanbul, Turkey

²Department of Thoracic Surgery, Acibadem Mehmet Ali Aydınlar University Faculty of Medicine, İstanbul, Turkey

ABSTRACT

Introduction: Esophagectomy with the maximal number of harvested lymph nodes remains the mainstay for esophagus cancer (EC) treatment. The present study aims to evaluate the short and long-term outcomes of patients with EC who underwent robotic esophagectomy (RE) with thoracic radical lymphadenectomy.

Materials and Methods: Between April 2015 and April 2018, consecutive patients who underwent RE were retrieved from a prospectively maintained registry. Patient demographics, operative variables and postoperative outcomes were assessed.

Results: In this study, there were 22 (10 females) patients (mean age was 60.3±8.9 years). The mean operative time and estimated blood loss was 456±71.85 minutes and 213±157 mL, respectively. The mean number of harvested lymph nodes was 24.5±9.96. The overall 30-day complication rate was 36% (n=8). OS was calculated as 87% during 25.6 (range, 12-51) months of mean follow-up time.

Conclusion: According to our limited number of patients, robotic technology was safe and feasible in esophageal cancer surgery. Comparative studies with the robotic approach are needed.

Keywords: Esophageal cancer; esophagectomy; Ivor Lewis; lymphadenectomy; robot.

Introduction

Esophagectomy is the primary treatment for esophageal cancer.^[1] With controversies remaining between the conventional open technique and minimal invasive technique. Conventional open esophagectomy (OE) is an invasive surgical procedure with high morbidity and mortality rates.^[2] OE has 5-10% perioperative mortality and 30-40% morbidity rates.^[3] Minimal invasive esophagectomy (MIE) has superiority in decreasing the 30-day mortality and morbidity over OE.^[4,5] Studies about MIE reported better recovery

period, less postoperative pain and less cardiopulmonary complication rates.^[6-9] Some technical limitations of laparoscopic approach led to the development of the robotic platform. Rigid instruments with limited range of motion, unstable retraction and assistant-dependent visualization is overcome by the robotic platform. There were some publications about the initial effectiveness and safety of the RE with short-term outcomes.^[10-12]

The therapeutic value of high number of harvested lymph



Received: 26.08.2020 Accepted: 18.09.2020

Correspondence: Afag Aghayeva, M.D., Department of General Surgery, Acibadem Mehmet Ali Aydınlar University Faculty of Medicine, İstanbul, Turkey

e-mail: aghayeva@gmail.com



This work is licensed under a Creative Commons Attribution-NonCommercial 4.0 International License.

nodes was demonstrated as significant for overall survival after esophagectomy.^[13] It is more difficult to make extended lymphadenectomy thoracoscopically because of the location of vital structures in the mediastinum. However, technical advantages of the robotic platform can ease a careful and safe lymphatic dissection in the mediastinum. It could be assumed that with the help of polyarticular fine maneuver of the robotic platform there could be less recurrent laryngeal nerve palsy.

The aim of this article was to evaluate the short and long-term outcomes of the patients with esophageal cancer who underwent RE with thoracic radical lymphadenectomy and clarify the details of our technique.

Materials and Methods

Patients

After obtaining the approval from the Institutional Review Board (Decision No: 2020-01/42), medical records of 22 patients undergoing RE between April 2015 and April 2018 were reviewed retrospectively from a prospective registry. Data was obtained from research electronic data capture (REDCap) program. Inclusion criteria were age ranging from 18 to 75 years, patients with resectable and non-metastatic esophageal cancer and patients with histologically verified malignancy. All patients signed the informed consent.

Data were evaluated relative to demographics, perioperative parameters (operative time, estimated blood loss, conversion rate), postoperative short-term (postoperative 30-day complications, length of hospital stay, harvested number of lymph nodes, R0 resection rate, mortality rate) and long-term outcomes (long-term complications, overall survival, disease free survival) were retrieved. Postoperative 30-day complications included cardiopulmonary complications, venous thromboembolism, sepsis, surgical site infections, anastomotic leak and bleeding. Overall survival time was calculated from the date of operation until the date of death.

For preoperative work-up: endoscopic biopsy, endoscopic ultrasonography to evaluate local invasion and lymph node involvement, and to determine stage contrast-enhanced computed tomography scan was performed. T3/T4 and any N positive patient underwent neoadjuvant chemoradiotherapy (NCCN Guidelines Version 2.2019). Follow-up was performed every 3-6 mo for 1-2 y, every 6-12 mo for 3-5 y, then annually.

Operative technique

Thoracic phase of the operation was performed robotically and the abdominal part was open/robotic. Patient was placed in left lateral decubitus position for thoracic phase. For the procedure, three 8 mm robotic trocars and one 5mm assistant trocar for bedside surgeon were used (Fig. 1). Later, the 5-mm assistant trocar was changed with a 12-mm robotic trocar. Single docking was done. The robot (da Vinci Xi, Intuitive Surgical Inc, Sunnyvale, CA) was set from the patient's right. The dissection routinely starts with identification of the Azygos vein (Fig. 2) and transection of it with an endoscopic vascular stapler. The esophagus was mobilized together with periesophageal lymph nodes. Esophagus is liberated off the aorta (Fig. 3). Care should be taken not to damage the recurrent laryngeal nerve (RLN) during dissection of the superior part of the esophagus (Fig. 4). Generally, lymph nodes around RLNs are removed en-bloc with the esophagus.

For the abdominal phase, either robotic or open approach was used. After the mobilization of stomach, a gastric conduit was constructed with a linear stapler, then pulled



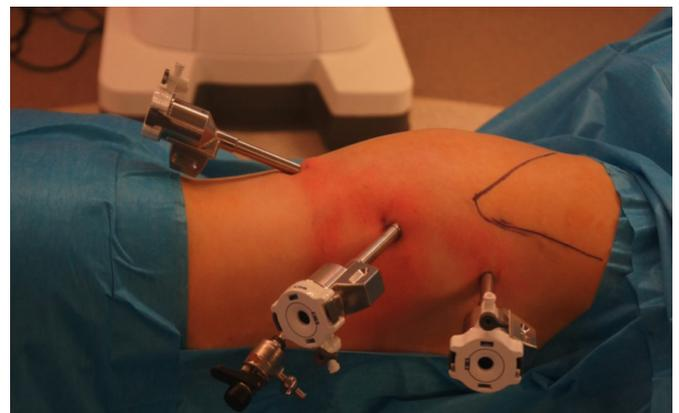

Figure 1. Trocar positions.

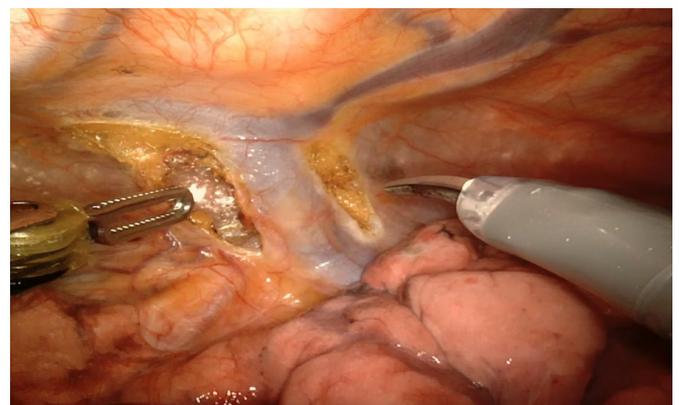

Figure 2. Appearance of the Azygos vein.

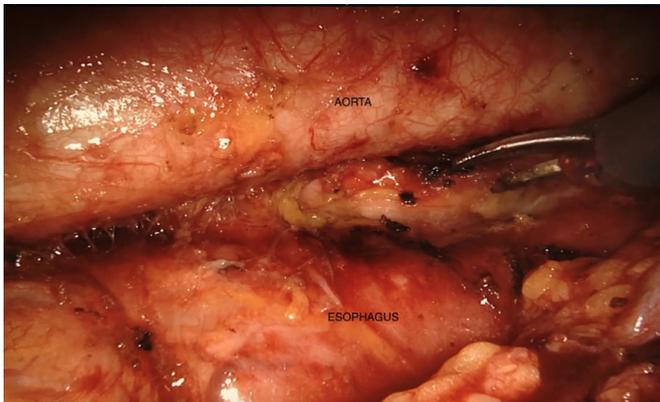

Figure 3. Appearance of the aorta during paraesophageal lymph node dissection.

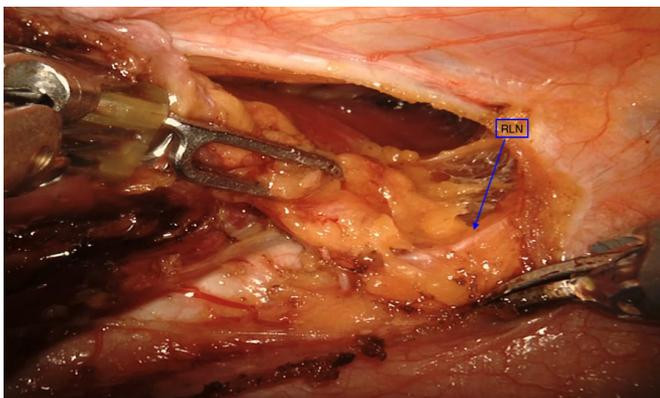

Figure 4. Appearance of the recurrent laryngeal nerve.

up to the cervical region through the mediastinum and gastroesophageal/gastropharyngeal anastomosis was performed with 3/0 Vicryl suture.

If the tumor was located at the distal part of the esophagus, then Ivor Lewis procedure was performed. For Ivor Lewis procedure, both abdominal and thoracic phases were performed robotically. The operation was started with the abdominal phase. Gastric conduit was constructed with a stapler at the level of incisura angularis and pyloroplasty was performed. After the completion of abdominal phase, position of the patient was changed into the left lateral decubitus position for the thoracic phase. Port positions were the same with the total esophagectomy procedure. The azygos vein was not ligated in this procedure. Paratracheal, paraesophageal, subcarinal and celiac lymphadenectomy were performed. Transection of the esophagus at the level of azygos vein was performed with a robotic stapler and intracorporeal esophagogastric anastomosis was performed. The specimen was extracted within an endo-bag via enlargement of the 12-mm robotic trocar site.

Results

A total of 22 patients with esophageal cancer underwent RE during the study period. Patient demographics and clinical characteristics are delivered on Table 1. The mean age of patients was 60.3 ± 8.9 years and of the 22 patients, there were 12 male and 10 females with a mean BMI of 26.5 ± 6.64 kg/m². Previous thoraco-abdominal operation rate was 13% (n=3) (one laparoscopic cholecystectomy and two thoracotomy for benign pulmonary diseases). Fifteen patients underwent neoadjuvant chemoradiotherapy for locally advanced esophageal cancer.

Operative outcomes and postoperative findings were provided in Table 2. Eleven out of 22 patients underwent totally robotic procedure (thoracic and abdominal stages were performed robotically). Of them, three patients underwent Ivor Lewis and 19 patients underwent total esophagectomy and gastric pull-up procedures. Estimated blood loss (EBL) was 213 ± 157 mL. There were no perioperative complications. There was no conversion. The overall 30-day complication rate was 36% (n=8). Anastomotic leakage rate was 13.6% (n=3) and all anastomotic leakages were managed conservatively. There was vocal cord paralysis in one patient. There was one chylothorax and was managed by Lipiodol® Ultra Fluid embolization of the ductus thoracicus.

Table 1. Patient demographics and clinical characteristics

Age, years, mean±SD	60.3±8.9
Gender, n (%)	
Female	10 (45)
Male	12 (55)
BMI, kg/m ² , mean±SD	26.5±6.64
ASA score, n (%)	
ASA I	18 (82)
ASA II	4 (18)
History of smoking, n (%)	
Yes	1 (5)
No	21 (95)
Previous thoracoabdominal surgery, n (%)	3 (13)
Tumor location, n (%)	
Middle thoracic	4 (18)
Lower thoracic	18 (82)
Neoadjuvant therapy, n (%)	15 (68)

Continuous variables are described as mean±standard deviation, categorical variables are described as n (%).

Histopathological results were given in Table 2. R0 resection was achieved in all patients. Mean number of harvested lymph nodes was 24.5 ± 9.96 . The mean number of metastatic lymph nodes was 0.95 ± 1.61 . Final pathology of six patients revealed T3N1-2 adenocarcinoma and these patients underwent adjuvant chemotherapy and the rest were followed without any additional treatment.

Mean follow-up time was 25.6 ± 13.07 months and during this period there were three mortalities, one recurrence in the abdominal lymph nodes and two distant multiple metastases in the liver and lung, respectively. One year overall survival (OS) and disease free survival (DFS) rate was 91% (n=20). OS was calculated as 87% during 25.6 (range, 12-51) months of mean follow-up time.

Table 2. Operative outcomes

Operative time, minutes, mean \pm SD	456 \pm 71.85
Estimated blood loss, mL, mean \pm SD	213 \pm 157
Conversion, n (%)	0 (0)
Postoperative complications, n (%)	
Anastomotic leak	3 (13)
Vocal cord paralysis	1 (4)
Pneumonia	0 (0)
Atelectasis	2 (9)
Pleural effusion	1 (4)
Chylothorax	1 (4)
Tumor size, pT stage	
T0	7 (32)
T1	5 (23)
T2	2 (9)
T3	8 (36)
pN stage, n (%)	
N0	14 (64)
N1	5 (23)
N2	3 (13)
Pathology, n (%)	
Adenocarcinoma	12 (55)
Squamous cell carcinoma	10 (45)
Number of harvested lymph nodes, mean \pm SD	24.5 \pm 9.96
Length of hospital stay, days, mean \pm SD	12 \pm 9.94
Length of ICU stay, days, mean \pm SD	2.7 \pm 6.14

Continuous variables are described as mean \pm standard deviation, categorical variables are described as n (%); ICU: intensive care unit.

Discussion

According to the results of this study, it was seen that with the help of the robotic technology esophagectomy can achieve good oncologic resections and acceptable long-term outcomes.

MIE is not routinely performed worldwide due to a steep learning curve and high technical complexity. In one meta-analysis, it was reported that there were no statistically significant differences between MIE and RE regarding R0 resection rate, some complications, mortality rate, operative time, hospital stay, and harvested lymph nodes. However, in the same study, it was seen that intraoperative blood loss and vocal cord palsy rate was less in RE when compared to MIE.^[14] Theoretically, robotic surgery with its enhanced dexterity and increased range of motion facilitates meticulous dissection and thus may accelerate the learning curve. What we learned from rectal surgery is that, the robotic platform had a superiority over laparoscopy in performing precise dissection in narrow spaces. Since the mediastinum also has a limited space, then it could be proposed that the robotic platform could also have some advantages in this area.

In our study, median operative time was 450 minutes and this was comparable to the literature with median operative times between 335-490 minutes.^[11, 15-17] Weksler et al.^[11] and Suda et al.^[16] reported that the operative time of MIE was longer when compared to the RE because of faster thoracic mobilization. Short-term postoperative outcomes of MIE and RE were found superior than open procedures with decreasing 30-day mortality-morbidity, lower postoperative pain, better short-term quality of life and better short-term postoperative functional recovery.^[4,18]

Mean estimated blood loss in this study was 213 ± 157 mL, concordant with the amounts reported in the literature as 92-462 mL and 102-466 mL for RE and MIE, respectively.^[14]

In a population-based study from the Netherlands that included 2698 patients, reported that high harvested lymph nodes (at least 15) were associated with higher overall survival in patients with esophageal cancer.^[13] In our study, mean harvested number of lymph nodes was 24.5 ± 9.96 and it was comparable with the literature. The ROBOT trial showed that robotic surgery was comparable to open surgery in retrieval of adequate amount of lymph nodes.^[18] Similarly, other studies also confirmed these results.^[4,19,20] On the other hand, some studies reported higher number of harvested lymph nodes during MIE compared to OE.^[21,22]

Routinely, performing paratracheal lymphadenectomy is still under debate and is considered to be technically challenging during esophagectomy. Because of the location of nearby vital structures like superior vena cava, membranous part of the trachea and RLN in paratracheal region, many surgeons fear to damage these structures, so perform paratracheal lymph node dissection for patients with proximal or mid-esophageal cancers. However, in a recent study it was found that dissection of paratracheal lymph nodes in a patient with mid-to distal esophageal tumors has a high therapeutic importance in terms of long-term survival.^[23] To overcome the disadvantages of laparoscopic transhiatal esophagectomy in upper mediastinal lymphadenectomy Fujiwara et al, developed single-port mediastinoscopic transcervical technique.^[24,25] However, in the same study vocal cord palsy rate was more frequent (33%). Lymphadenectomy around the RNL needs innovative dexterities to avoid the nerve palsy, which results as pneumonia. Technical advantages of robotic platform can provide a careful and safe dissection in this dangerous anatomical area. There are studies reporting that achieving a higher number of dissected lymph nodes along RLN were significant in robotic group than laparoscopy.^[12,15,17,26] Our team generally makes en-bloc esophagectomy with lymphadenectomy (with paratracheal lymph nodes) regardless of the location of the tumor (distal, middle or upper).

Oncologic outcomes of our study include R0 resection rate, harvested lymph node number, disease free and overall survival. In Wullstein et al.'s^[27] study, R0 resection rate was found as 92% in MIE and 84% in OE. It was shown that RE could facilitate the resection of cT4b tumors after down-staging by chemoradiotherapy.^[28] Radiotherapy may lead to a severe fibrosis between esophagus and the surrounding structures and this may cause a challenging dissection. Nevertheless, with the help of robotic platform, precise exploration of the anatomical planes were achieved and this could help in avoiding damages to the vital structures while preserving the surgical margins.

Postoperative complication rates (anastomotic leak, pneumonia, chylothorax, empyema, and arrhythmia) were not observed as statistically significant between RE and MIE.^[14] It was demonstrated that pulmonary complications were lower in MIE than OE.^[5,29-32] However, there was no statistically significant difference regarding the anastomotic leak rate between MIE and OE.^[5,29,31,32] On the other hand, there was no statistically significant differ-

ence between MIE and RE regarding postoperative early complication rates other than vocal cord palsy.^[14] Vocal cord palsy incidence was higher in MIE than RE.^[14] The most potentially lethal complication during the postoperative period is anastomotic leakage and can range from 0 to 19% in MIE and is comparable with OE.^[20,33-35] In our study, anastomotic leakage rate was 13.6% (n=3) and this finding was in line with literature. In a propensity-matched analysis, anastomotic leakage was diagnosed in 12% of RE and 18% of MIE.^[36]

In our study, median follow-up time was 23.5 (range, 12-51) months, and one-year and three-year OS rates were 91% (n=20) and 86% (n=6), respectively. Park et al.,^[37] analyzed the long-term survival and demonstrated that the 5-year OS difference was not statistically significant between RE and MIE. Osugi et al.,^[19] reported comparable 3-year survival rates between hybrid MIE and OE.

The present study has some limitations, most of which arise from the nature of the retrospective study, non-comparative design, and small sample size. However, the high case experience, our strict selection criteria and presence of the long-term outcomes strengthen its clinical value.

Conclusion

According to our limited sample size of experience, robotic technology was safe and feasible in esophageal cancer surgery. Besides, robotic approach provided oncologically comparable specimens with a high number of harvested lymph nodes and improved survival. Further comparative studies are needed.

Disclosures

Ethics Committee Approval: The Ethics Committee of Acibadem Mehmet Ali Aydinlar University provided the ethics committee approval for this study (09.01.2020-2020-01/42).

Peer-review: Externally peer-reviewed.

Conflict of Interest: None declared.

Authorship Contributions: Concept – B.B., I.H., A.A.; Design – E.K., I.A.B., E.A.; Supervision – A.D., I.A.B., T.K.; Materials – A.A., I.A.B.; Data collection and/or processing – A.A., I.H., T.K.; Analysis and/ or interpretation – E.K., A.A., E.A.; Literature search – A.A., B.B., E.A.; Writing – A.D., E.K., A.A., E.A.; Critical review – A.D., B.B., I.H., A.A.

References

1. Torre LA, Bray F, Siegel RL, Ferlay J, Lortet-Tieulent J, Jemal A. Global cancer statistics, 2012. *CA Cancer J Clin* 2015;65:87108. [CrossRef]
2. DeSantis CE, Lin CC, Mariotto AB, Rebecca L Siegel, Kevin D Stein, Joan L Kramer, et al. Cancer treatment and survivorship statistics, 2014. *CA Cancer J Clin* 2014;64:25271.
3. Wu PC, Posner MC. The role of surgery in the management of oesophageal cancer. *Lancet Oncol* 2003;4:4818. [CrossRef]
4. Biere SSAY, van Berge Henegouwen MI, Maas KW, Bonavina L, Rosman C, Garcia RJ et al. Minimally invasive versus open oesophagectomy for patients with oesophageal cancer: a multicentre, open-label, randomised controlled trial. *Lancet* 2012;379:1887–92. [CrossRef]
5. Yibulayin W, Abulizi S, Lv H, Sun W. Minimally invasive oesophagectomy versus open esophagectomy for resectable esophageal cancer: a meta-analysis. *World J Surg Oncol* 2016;14:304. [CrossRef]
6. Luketich JD, Pennathur A, Awais O, Levy RM, Keeley S, Shende M, et al. Outcomes after minimally invasive esophagectomy: review of over 1000 patients. *Ann Surg* 2012;256:95103.
7. Levy RM, Pennathur A, Luketich JD. Randomized trial comparing minimally invasive esophagectomy and open esophagectomy: early perioperative outcomes appear improved with a minimally invasive approach. *Semin Thorac Cardiovasc Surg* 2012;24:1534. [CrossRef]
8. Levy RM, Trivedi D, Luketich JD. Minimally invasive esophagectomy. *Surg Clin North Am* 2012;92:126585. [CrossRef]
9. Mallipeddi MK, Onaitis MW. The contemporary role of minimally invasive esophagectomy in esophageal cancer. *Curr Oncol Rep* 2014;16:374. [CrossRef]
10. Espinoza-Mercado F, Imai TA, Borgella JD, et al. Does the approach matter? comparing survival in robotic, minimally invasive, and open esophagectomies. *Ann Thorac Surg* 2019;107:378–85. [CrossRef]
11. Weksler B, Sharma P, Moudgill N, Chojnacki KA, Rosato EL. Robot-assisted minimally invasive esophagectomy is equivalent to thoracoscopic minimally invasive esophagectomy. *Dis Esophagus* 2012;25:403–9. [CrossRef]
12. Deng HY, Huang WX, Li G, Li SX, Luo J, Alai G, et al. Comparison of short-term outcomes between robot-assisted minimally invasive esophagectomy and video-assisted minimally invasive esophagectomy in treating middle thoracic esophageal cancer. *Dis Esophagus* 2018;31. [CrossRef]
13. Visser E, van Rossum PSN, Ruurda JP, van Hillegersberg R. Impact of Lymph Node Yield on Overall Survival in Patients Treated With Neoadjuvant Chemoradiotherapy Followed by Esophagectomy for Cancer: A Population-based Cohort Study in the Netherlands. *Ann Surg* 2017;266:863–9. [CrossRef]
14. Jin D, Yao L, Yu J, Liu R, Guo T, Yang K, et al. Robotic-assisted minimally invasive esophagectomy versus the conventional minimally invasive one: A meta-analysis and systematic review. *Int J Med Robot* 2019;15:e1988. [CrossRef]
15. Park S, Hwang Y, Lee HJ, Park IK, Kim YT, Kang CH. Comparison of robot-assisted esophagectomy and thoracoscopic esophagectomy in esophageal squamous cell carcinoma. *J Thorac Dis* 2016;8:2853–61. [CrossRef]
16. Suda K, Ishida Y, Kawamura Y, Inaba K, Kanaya S, Teramukai S, et al. Robot-assisted thoracoscopic lymphadenectomy along the left recurrent laryngeal nerve for esophageal squamous cell carcinoma in the prone position: technical report and short-term outcomes. *World J Surg* 2012;36:1608–16.
17. He H, Wu Q, Wang Z, Zhang Y, Chen N, Fu J, et al. Short-term outcomes of robot-assisted minimally invasive esophagectomy for esophageal cancer: a propensity score matched analysis. *J Cardiothorac Surg* 2018;13:52. [CrossRef]
18. van der Sluis PC, van der Horst S, May AM, Schippers C, Brosens LA, Joore HCA, et al. Robot-assisted Minimally Invasive Thoracoscopic Esophagectomy Versus Open Transthoracic Esophagectomy for Resectable Esophageal Cancer: A Randomized Controlled Trial. *Ann Surg* 2019;269:621–30. [CrossRef]
19. Osugi H, Takemura M, Higashino M, Takada N, Lee S, Kinoshita H. A comparison of video-assisted thoracoscopic oesophagectomy and radical lymph node dissection for squamous cell cancer of the oesophagus with open operation. *Br J Surg* 2003;90:108–13. [CrossRef]
20. Smithers BM, Gotley DC, Martin I, Thomas JM. Comparison of the outcomes between open and minimally invasive esophagectomy. *Ann Surg* 2007;245:232–40. [CrossRef]
21. Dantoc M, Cox MR, Eslick GD. Evidence to support the use of minimally invasive esophagectomy for esophageal cancer: a meta-analysis. *Arch Surg* 2012;147:768–76. [CrossRef]
22. Markar SR, Wiggins T, Antonowicz S, Zacharakis E, Hanna GB. Minimally invasive esophagectomy: Lateral decubitus vs. prone positioning; systematic review and pooled analysis. *Surg Oncol* 2015;24:212–9. [CrossRef]
23. Miyata H, Sugimura K, Yamasaki M, Makino T, Tanaka K, Morii E, et al. Clinical impact of the location of lymph node metastases after neoadjuvant chemotherapy for middle and lower thoracic esophageal cancer. *Ann Surg Oncol* 2019;26:200–8.
24. Fujiwara H, Shiozaki A, Konishi H, Otsuji E. Mediastinoscope and laparoscope-assisted esophagectomy. *J Vis Surg* 2016;2:125. [CrossRef]
25. Fujiwara H, Shiozaki A, Konishi H, et al. Single-Port Mediastinoscopic Lymphadenectomy Along the Left Recurrent Laryngeal Nerve. *Ann Thorac Surg* 2015;100:1115–7. [CrossRef]
26. Chao Y-K, Hsieh M-J, Liu Y-H, Liu H-P. Lymph Node Evaluation in Robot-Assisted Versus Video-Assisted Thoracoscopic Esophagectomy for Esophageal Squamous Cell Carcinoma: A Propensity-Matched Analysis. *World J Surg* 2018;42:590–8. [CrossRef]
27. Wullstein C, Ro-Papanikolaou H-Y, Klingebiel C, Ersahin K, Carolus R. Minimally invasive techniques and hybrid operations for esophageal cancer. *Viszeralmedizin* 2015;31:331–6. [CrossRef]
28. van Hillegersberg R, Seesing MFJ, Brenkman HJF, Ruurda JP. Robot-assisted minimally invasive esophagectomy. *Chirurg* 2017;88:7–11. [CrossRef]

29. Xiong W-L, Li R, Lei H-K, Jiang Z-Y. Comparison of outcomes between minimally invasive oesophagectomy and open oesophagectomy for oesophageal cancer. *ANZ J Surg* 2017;87:165–70. [\[CrossRef\]](#)
30. Nagpal K, Ahmed K, Vats A, Yakoub D, James D, Ashrafian H, et al. Is minimally invasive surgery beneficial in the management of esophageal cancer? A meta-analysis. *Surg Endosc* 2010;24:1621–9. [\[CrossRef\]](#)
31. Guo W, Ma X, Yang S, Zhu X, Qin W, Xiang J, et al. Combined thoracoscopic-laparoscopic esophagectomy versus open esophagectomy: a meta-analysis of outcomes. *Surg Endosc* 2016;30:3873–81. [\[CrossRef\]](#)
32. Lv L, Hu W, Ren Y, Wei X. Minimally invasive esophagectomy versus open esophagectomy for esophageal cancer: a meta-analysis. *Onco Targets Ther* 2016;9:6751–62. [\[CrossRef\]](#)
33. Maas KW, Biere SSAY, Scheepers JJG, Gistbertz SS, Rordrigues VTT, van der Peet DL, et al. Minimally invasive intrathoracic anastomosis after Ivor Lewis esophagectomy for cancer: a review of transoral or transthoracic use of staplers. *Surg Endosc* 2012;26:1795–802. [\[CrossRef\]](#)
34. Takeuchi H, Kawakubo H, Kitagawa Y. Current status of minimally invasive esophagectomy for patients with esophageal cancer. *Gen Thorac Cardiovasc Surg* 2013;61:513–21. [\[CrossRef\]](#)
35. van der Sluis PC, Ruurda JP, Verhage RJJ, van der Host S, Haverkamp L, Siersema PD, et al. Oncologic Long-Term Results of Robot-Assisted Minimally Invasive Thoraco-Laparoscopic Esophagectomy with Two-Field Lymphadenectomy for Esophageal Cancer. *Ann Surg Oncol* 2015;22 Suppl 3:S1350-6. [\[CrossRef\]](#)
36. Tagkalos E, Goense L, Hoppe-Lotichius M, Ruurda JP, Babic B, Kneist W, et al. Robot-assisted minimally invasive esophagectomy (RAMIE) compared to conventional minimally invasive esophagectomy (MIE) for esophageal cancer: a propensity-matched analysis. *Dis Esophagus* 2019. [\[CrossRef\]](#)
37. Park SY, Kim DJ, Do YW, Suh J, Lee S. The Oncologic Outcome of Esophageal Squamous Cell Carcinoma Patients After Robot-Assisted Thoracoscopic Esophagectomy With Total Mediastinal Lymphadenectomy. *Ann Thorac Surg* 2017;103:1151–7. [\[CrossRef\]](#)