10.4274/jcrpe.galenos.2023.2023-4-6

Case report

A 15-year-old Girl with a Lateral Neck Mass Turning Out to Be Papillary Thyroid Carcinoma-Lateral Ectopic Papillary Thyroid Carcinoma or Lymph Node Metastasis?

Kremer M.E.B. et al. Ectopic Papillary Thyroid Carcinoma in a Child

Marijke E.B. Kremer¹, A. S. Paul van Trotsenburg², Anton F. Engelsman³, Esther Edelenbos⁴, Arantza Farina-Sarasqueta⁵, Joost van Schuppen⁶, José C.C. Koppes⁶, Joep P.M Derikx¹, Christiaan F. Mooij²

¹Department of Pediatric Surgery, Emma Children's Hospital, Amsterdam University Medical Centers, University of Amsterdam and V University, Amsterdam, The Netherlands

²Department of Pediatric Endocrinology, Emma Children's Hospital, Amsterdam University Medical Centers, University of Amsterdam, Amsterdam, The Netherlands

³Department of Surgery, Amsterdam University Medical Centers, University of Amsterdam and VU University, Amsterdam, The Netherlands

⁴Department of Pediatric Oncology, Emma Children's Hospital, Amsterdam University Medical Centers, University of Amsterdam, Amsterdam, The Netherlands

⁵Department of Pathology, Amsterdam University Medical Centers, University of Amsterdam, Amsterdam, The Netherlands ⁶Department of Radiology and Nuclear Medicine, Amsterdam University Medical Centers, University of Amsterdam, Amsterdam, The Netherlands

What is already known of this topic?

Lateral neck lesions in children are common and involve various etiologies. A rather unusual cause of a lateral neck mass is the presence of ectopic thyroid tissue. Malignant degeneration of ectopic thyroid tissue located lateral in the neck is an absolute rarity that has been sparsely reported in literature. It can be challenging to distinguish a lymph node metastasis from primary thyroid carcinoma located in ectopic thyroid tissue, especially when no primary tumor is localized within the thyroid gland"

What this study adds?

We report on a 15-year-old girl in whom papillary thyroid carcinoma was found in a lateral neck lesion without a primary thyroid tumor. We discuss the diagnostic and therapeutic challenges in this case, and compare our experience with existing literature thereby adding knowledge to the very scarce available evidence in pediatric cases.

Abstract

Lateral neck lesions in children are common and involve various infectious or inflammatory etiologies as well as embryological remnants such as branchial cleft cysts.

Although unusual, ectopic thyroid tissue can also present as a lateral neck mass. Here, we present an unusual case of a 15-year-old girl treated for an asymptomatic lateral neck mass that after surgical removal was found to be papillary thyroid carcinoma (PTC). However, after removal of the thyroid gland, no primary thyroid tumor was found. The question arose whether the lateral neck lesion was a lymph node metastasis without identifiable primary tumor (at histological evaluation) or rather malignant degeneration of ectopic thyroid tissue. Total thyroidectomy was performed with postoperative adjuvant radioactive jodine ablation. Even though PTC in a lateral neck mass without a primary thyroid tupor has been described previously, pediatric cases have not been reported. In this report we share our experience on diagnosis, treatment and follow-up, and review the existing literature. Keywords: Thyroid dysgenesis, thyroid papillary carcinoma, cervical neck mass

Christiaan F. Mooij MD, Department of Pediatric Endocrinology, Emma Children's Hospital, Amsterdam University Medical Centers, University of Amsterdam, Amsterdam, The Netherlands

c.mooij@amsterdamumc.nl 0000-0001-7977-6271 16.05.2023 26.07.2023

Published: 09.08.2023

Introduction

Lateral neck lesions in children are common and involve a variety of etiologies, including infectious- or inflammatory diseases as well as embryological remnants such as branchial cleft cysts. A rather unusual cause of a lateral neck mass is an abnormal thyroid gland or a remnant of its embryological development. Ectopic thyroid tissue occurs in approximately seven percent of the adult population (75% women), based on previous cadaver studies. (1-3) The ectopic thyroid tissue can be the only thyroid tissue with simultaneous absence of the thyroid gland itself. (4) Ectopic thyroid tissue is most likely situated in the midline and is unusual in the lateral neck compartment with an incidence of one in 100.000. (2, 5, 6) Midline ectopic thyroid tissue is the consequence of an incomplete or aberrant descending of the thyroid that normally follows the tract from (what later becomes) the base of the tongue through the thyroglossal duct to its final position at the anterior tracheal wall. (7) Failure of duct obliteration may give rise to thyroglossal duct cysts of which up to 45% contain normal ectopic thyroid tissue. (8) Lateral ectopic thyroid tissue seems to be the consequence of inadequate fusion of the medial thyroid anlage, which gives rise to the thyroid parenchyma, and the lateral thyroid anlage, that is part of the fourth branchial cleft. Thereby normal thyroid tissue is entrapped. (7, 9) Others have reported benign thyroid follicular inclusions in cervical lymph nodes as underlying etiology of lateral cervical ectopic thyroid tissue. (10) Degeneration of ectopic thyroid tissue of any location forms less than one percent of all thyroid carcinomas, with the majority of cases degeneration into PTC. (2, 11, 12)

Herein we report on our experience of a 15-year-old girl in whom a primary papillary thyroid carcinoma (PTC) was found in a lateral neck lesion without a primary thyroid tumor.

Case Report

A 15-year-old girl with an unremarkable medical history presented at the outpatient pediatric department with a nonpainful palpable lateral neck swelling, firstly noticed a year earlier. Over time, limited growth was recognized without any additional symptoms, in particular no B-symptoms as a sign of a possible underlying malignancy. Her family history was unremarkable concerning thyroid disorders and/or malignancies. An infectious cause was ruled out by serological laboratory testing. No lymphadenopathy was found during physical examination.

Cervical ultrasound was performed showing a clearly distinguishable atypical lesion of 1.3x2x2cm positioned ventrally of the sternocleidomastoid muscle with several calcifications, a cystic component and slightly enhanced vascular flow (*Figure 1*). Apart from the calcifications there were no ultrasound findings associated with malignancy. The thyroid itself was normal-sized and no cervical lymphadenopathy was recognized. As there was no certain radiological diagnosis, surgical excision of the lesion was performed under the presumption of an embryological remnant. During surgery the lesion was located medially from the sternocleidomastoid muscle without any connection to surrounding structures or the skin. On gross examination the lesions' appearance mostly resembled a lymph node, during surgery it opened and fluid was relieved.

Histological examination revealed a cystic lesion built from papillae lined by follicular epithelium with papillary nuclear features consistent with papillary thyroid carcinoma (PTC; *Figure 2 and 3*). Surrounding the lesion there was lymphoid tissue. No other epithelial structures like ciliated epithelium or squamous epithelium were seen. Immunohistochemistry of the lesion showed positivity for thyroglobulin, PAX-8 (paired-box gene 8) and TTF1 (thyroid transcription factor-1). BRAF mutation was ruled out. Results of immunohistochemistry confirmed the diagnosis of PTC. It was hard to distinguish if the lesion was a lymphatic metastasis of a primary thyroid carcinoma or if the lesion was primary ectopic PTC as only a small rim of lymphoid tissue was found at the edge of the histological specimen (*Figure 4*). After the unexpected histological diagnosis of PTC, the pediatric endocrinologist was consulted. The patient did not report any symptoms of thyroid dysfunction and biochemical evaluation showed an euthyroid status (*Table 1*). In the further search for the primary tumor thyroid ultrasound was repeated and there was a suspicion of a four-millimeter node in the left thyroid lobe with benign appearance. There were no findings suspicious for metastatic disease. A cervical magnetic resonance imaging (MRI) scan could neither reveal a primary thyroid tumor or lymphatic metastases, nor a connection of the thyroid with the area of the previously resected PTC. Although additional diagnostic work-up showed no primary thyroid tumor, the presence of a primary thyroid microcarcinoma could not be ruled out. Therefore, the multidisciplinary team advised to perform a total thyroidectomy as treatment for pediatric PTC. During surgery close to the thyroid, a single lymph node overlying the thyroid gland was resected. Histological examination of the complete thyroid showed no evidence of a primary tumor during and there reveal a primary tumor during and there was a subjecine of a primary thyroid microcarcinoma could not be rul

Based on the pathology findings of the lateral lesion and the thyroid gland it was difficult to distinguish between a primary PTC in ectopic lateral thyroid tissue, or a lymphatic neck metastasis of primary thyroid tumor, since no primary tumor was found and the lesion showed only a small edge of lymphoid tissue. To specify further treatment, we decided to classify the lateral neck lesion as an extra thyroidal localization of the thyroid tumor (T3bN0Mx) instead of classifying it as a nodular lesion (pT0N1bMx) based on both the absence of any signs of a primary tumor within the normally located thyroid gland at histological evaluation, and the absence of additional signs of other lymphatic metastases.

Subsequently to the surgical resection, postoperative adjuvant ablative radioactive iodine treatment (3667 MBq) was given according to current national pediatric guideline on thyroid cancer. (13) After finishing this course, thyroxine hormone supplementation was started. Scintigraphy post radioactive iodine therapy showed no signs of radioactive iodine avid metastases. Further follow-up was uneventful. **Discussion**

Papillary thyroid carcinoma is the most common subtype of thyroid cancer in children, even though its incidence is low with approximately three cases per million people below the age of 14 years increasing to eleven cases in the age group of the 15-17 years old. (14) Several cases of PTC arising in a thyroglossal cyst or in lateral branchial cleft cysts have been reported in literature, however only a few cases report on the finding of PTC in a lateral neck mass, and to our best knowledge, none have been reported in pediatric patients. In a case comparable to ours, even though in a 53-years-old man, an ectopic PTC was found in the clavicular head of the sternocleidomastoid muscle, without evidence of a primary thyroid tumor. No evidence of branchial cleft tissue or lymphatic tissue could be found. Clinically there were no signs of lymph node involvement. (15) In this patient a total thyroidectomy was performed along with a central and selective neck dissection. Histological neither malignancy in the thyroid gland nor in lymph nodes was detected. The patient received ablative radioactive iodine treatment postoperatively. (15)

Others reported on a 30-year-old woman diagnosed with Hashimoto's thyroiditis three years before presenting with a lateral neck mass that turned out to be PTC. After the initial removal of the lateral neck mass she was treated with total thyroidectomy and partial neck dissection. The histopathological examination found thyroid gland without tumor, but with tissue around the thyroid showing carcinomatous infiltration. The resected neck mass contained neoplastic PTC cells within lymph node parenchyma with extra capsular invasion. In two of the resected neck lymph nodes metastatic PTC was found. The findings in this patient was interpreted as ectopic PTC with metastatic disease. (16) El Bouhmadi and colleagues reported on their experience with a 36-years-old female treated for hypothyroidism for one year. She presented with PTC of the thyroid with extra capsular extension and with a lateral neck mass revealing PTC in lateral ectopic thyroid tissue. No lymph node tissue and no lymph node metastasis were found and the patient received ablative radioactive iodine treatment after total thyroidectomy. (17)

In the present case the question was whether the lateral neck mass could represent a lymph node metastasis, even if the primary thyroid tumor could not be found. The finding of a lymph node metastasis in absence of a thyroid tumor has been reported previously. Yamshita and colleagues shared the case of a 66-year-old woman who presented with a swelling of the right upper neck, just below the parotid in the absence of a primary thyroid tumor. Fine-needle aspiration revealed a PTC that was treated with total thyroidectomy, excision of the neck mass together with the superficial lobe of parotid gland along with extended lymph node dissection. Pathological examination revealed that the neck mass was a fusion of two lateral lymph nodes with metastasis of PTC. No papillary carcinoma was found in the five-millimeter slices of the thyroid. Based on a hyalinized image the possibility of spontaneous disappearance of the papillary thyroid microcarcinoma was postulated. Supported by the pathological report she was diagnosed with lymph node metastasis of a micro-PTC. Adjuvant ablative radioactive iodine treatment was given and no recurrence or metastasis was reported 24-month after surgery. (18) Li and colleagues also found lymph node metastasis of a PTC without a primary thyroid tumor. They reported on a 27-year-old woman who underwent left thyroidectomy and lymph node resection of a for malignancy suspected thyroid node and enlarged cervical lymph nodes. Intraoperative frozen section examination as well as the final histological examination of the suspected nodule in the left thyroid only showed benign thyroid, whereas two of the 15 resected lymph nodes showed to be PTC metastasis. Subsequent right thyroidectomy was refused, but the reported follow-up of two years was uneventful.

There are reports of tumor regression in PTC, thereby probably explaining the missing primary thyroid tumor in metastasized PTC. Shim and colleagues confirm the thesis of spontaneous remission of PTC even in lymphatic metastasis with their presentation of a 58-year old woman already treated with total thyroidectomy along with adjuvant ablative radioactive iodine for PTC without lymph node involvement. During her follow-up she presented with enlarged cervical lymph nodes and fine-needle aspiration confirmed metastatic PTC. As she refused to undergo surgery she was followed-up. One year later no abnormal lymph nodes could be identified. During the next nine years no abnormalities were identified and the follow-up was uneventful. (19)

The present case along with the mentioned case reports illustrates the dilemma of diagnosing a thyroid malignancy without a primary thyroid tumor as it is difficult to distinguish between ectopic malignancy and metastatic disease. However, this distinction is important because metastatic disease necessitates additional treatment.

In the present case, a total thyroidectomy was performed as this is the cornerstone of the treatment of pediatric PTC. In addition, pathological examination may show the presence of a thyroid microcarcinoma that was missed in the diagnostic process. In our opinion total thyroidectomy is necessary in the case of histological confirmed PTC, regardless its localization, as imaging modalities can miss microcarcinoma within the thyroid gland. Furthermore, additional thyroid stimulating hormone suppression therapy as well as follow-up with serum thyroglobulin measurements will only be therapeutically reasonable if a total thyroidectomy has been performed. In the present case we did not perform a lymph node dissection. In some adult cases of ectopic PTC in thyroglossal or branchial cleft cysts, cervical lymph node dissection in various extents were performed. (7, 12, 20) In these cases clinical examination was not suspicious for lymph node involvement and histological analysis of the resected lymph nodes could not detect any lymphatic spread. Lymphatic spread of ectopic PTC is possible, but in our opinion, a preventive neck dissection without any clinical or radiological indication of lymph node involvement should not be performed, especially not in children, as additional lymph node dissection is a known risk factor for permanent post-operative hypoparathyroidism. (21) The decision not to perform a lymph node dissection in our patients was supported by the fact that scintigraphy post radioactive iodine therapy did not show any signs of (lymphatic) metastases. However, ultrasound to follow-up lymph node status and measurement of thyroglobulin levels should be included in the follow-up of these patients. (13)

Even though the current Dutch guideline for the treatment of differentiated thyroid cancer in children clearly states the indication for possurgery adjuvant ablative radioactive iodine treatment in all patients, its application in the present case is arguable.(13) In thyroid carcinomas of less than one centimeter limited to the gland without signs of lymphatic metastasis postoperative radioactive iodine ablation can be omitted in close consultation with the multidisciplinary team. (13) However, no matter whether the papillary carcinoma in the lateral net lesion is classified as a T4 tumor extending outside the thyroid gland or as lymphatic metastasis, in both cases there would be an indication for post-surgery adjuvant ablative radioactive iodine treatment.

Conclusion

In conclusion, we report on a 15-year-old girl in whom an asymptomatic lateral neck mass turned out to be a PTC without (histological) evidence of a primary carcinoma in the thyroid gland. In absence of a primary tumor, we hypothesized that the PTC found in the lateral neck mass emerged from lateral ectopic thyroid tissue or alternatively could be a lymph node metastasis of a now gone primary thyroid tumor. The treatment consisted of a total thyroidectomy followed by postoperative adjuvant ablative radioactive iodine treatment. Cases presenting with an inconclusive lateral neck mass should be discussed in a multidisciplinary manner and should be treated with caution taking the possibility of thyroid related etiologies into account.

References

- Prado H, Prado A, Castillo B. Lateral ectopic thyroid: a case diagnosed preoperatively. Ear Nose Throat J. 2012;91(4):E14-8. 1. Santangelo G, Pellino G, De Falco N, Colella G, D'Amato S, Maglione MG, et al. Prevalence, diagnosis and management of 2 ectopic thyroid glands. Int J Surg. 2016;28 Suppl 1:S1-6.
- 3. Ellis PD, van Nostrand AW. The applied anatomy of thyroglossal tract remnants. Laryngoscope. 1977;87(5 Pt 1):765-70.

4.

Nakayama DK. Lateral Ectopic Thyroid in a Teenaged Girl. Am Surg. 2018;84(9):e348-e9. Yildiz K, Koksal H, Ozoran Y, Muhtar H, Telatar M. Papillary carcinoma in a thyroglossal duct remnant with normal thyroid 5. gland. J Laryngol Otol. 1993;107(12):1174-6.

Liu GS, Berry GJ, Desai K, Megwalu UC. Benign Ectopic Thyroid in the Lateral (Level II) Neck Compartment. Cureus. 6. 4(2):e22140. 2022:1

Sanchez Fuentes MN, Miguelena Bobadilla JM, Casamayor Franco MC, Barranco Dominguez JI, Dobon Rascon MA. Lateral 7. neck tumour: Ectopic thyroid vs metastasis of a differentiated thyroid carcinoma. Cir Esp. 2015;93(9):e115-7.
8. Pollock WF, Stevenson EO. Cysts and sinuses of the thyroglossal duct. Am J Surg. 1966;112(2):225-32.

Ohri AK, Ohri SK, Singh MP. Evidence for thyroid development from the fourth branchial pouch. J Laryngol Otol. 9 1994;108(1):71-3.

Nicastri AD, Foote FW, Jr., Frazell EL, Benign thyroid inclusions in cervical lymph nodes. JAMA. 1965;194(1):1-4. LiVolsi VA, Perzin KH, Savetsky L. Carcinoma arising in median ectopic thyroid (including thyroglossal duct tissue). Cancer. 10. 11. 1974;34(4):1303-15.

Agosto-Vargas Y, Gutierrez M, Martinez JH, Mangual-Garcia M, Palermo C, Velez-Maymi S, et al. Papillary Thyroid 12. Carcinoma: Ectopic Malignancy versus Metastatic Disease. Case Rep Endocrinol. 2017;2017:9707031. 13. Lebbink CA, Dekker BL, Bocca G, Braat A, Derikx JPM, Dierselhuis MP, et al. New national recommendations for the treatment

of pediatric differentiated thyroid carcinoma in the Netherlands. Eur J Endocrinol. 2020;183(4):P11-P8.

14. Lebbink CA, van den Broek MFM, Kwast ABG, Derikx JPM, Dierselhuis MP, Kruijff S, et al. Opposite Incidence Trends for Differentiated and Medullary Thyroid Cancer in Young Dutch Patients over a 30-Year Time Span. Cancers (Basel). 2021;13(20).

Barrea L, Fonderico F, C DIS, Pugliese G, G DEA, Mascolo M, et al. Papillary thyroid carcinoma arising in ectopic thyroid tissue 15. within sternocleidomastoid muscle: a review of current literature. Minerva Endocrinol. 2020;45(4):318-25.

Kola E, Musa J, Guy A, Kola I, Horjeti E, Filaj V, et al. Ectopic Thyroid Papillary Carcinoma with Cervical Lymph Node 16. Metastasis as the Initial Presentation, Accompanied by Benign Thyroid Gland. Med Arch. 2021;75(2):154-7. 17. El Bouhmadi K, Oukessou Y, Rouadi S, Abada R, Roubal M, Mahtar M. Lateral neck ectopic thyroid carcinoma: Rare location

for ectopic malignancy. Int J Surg Case Rep. 2021;89:106628.

Yamashita G, Kondo T, Okimura A, Nakatsugawa M, Hirano H, Takeda A, et al. Occult Papillary Thyroid Carcinoma without 18 Detection of the Primary Tumor on Preoperative Ultrasonography or Postoperative Pathological Examination: A Case Report. Case Rep Oncol. 2020;13(1):105-12.

Shim J, Rao J, Yu R. Spontaneous Regression of Metastatic Papillary Thyroid Cancer in a Lymph Node. Case Rep Endocrinol. 19 2018;2018:5873897.

Ruhl DS, Sheridan MF, Sniezek JC. Papillary Thyroid Carcinoma in a Branchial Cleft Cyst without a Thyroid Primary: 20 Navigating a Diagnostic Dilemma. Case Rep Otolaryngol. 2013;2013:405342.

van Rooijen JJ, van Trotsenburg ASP, van de Berg DJ, Zwaveling-Soonawala N, Nieveen van Dijkum EJM, Engelsman AF, et al. Complications After Thyroidectomy in Children: Lymph Node Dissection Is a Risk Factor for Permanent Hypocalcemia. Front Endocrinol (Lausanne). 2021;12:717769.

Figure 1. Sonography of the lateral neck mass showing calcifications

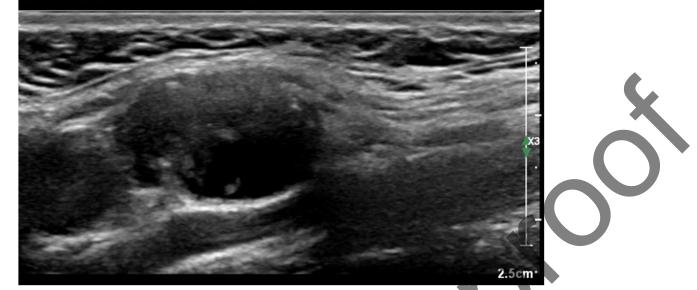

Figure 2. Psammoma bodies found in the resected lateral neck mass characteristic for papillary thyroid carcinoma

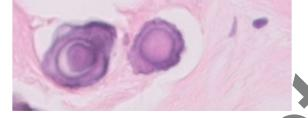

Figure 3. Nuclear pseudo-inclusion confirming papillary thyroid carcinoma

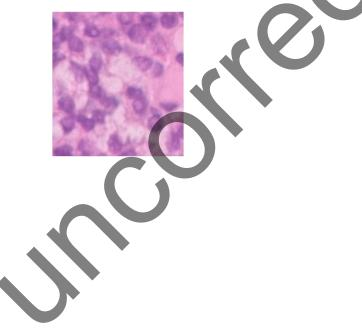

Figure 4. Histological presentation of a part of the resected lesion showing the papillary architecture characteristic for papillary thyroid carcinoma with some lymphoid tissue at the outer edge

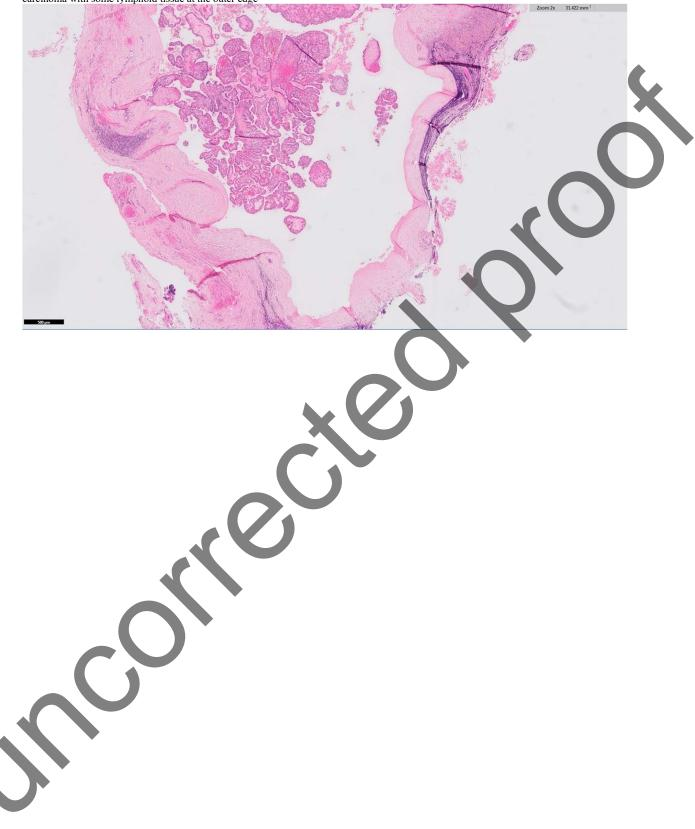

Table 1: Laboratory findings and anthropometric data preoperative to thyroidectomy

uole 1. Europraiory finances and animopomente auta preoperative to infromeetomy			
	Patient values	Local reference values and units	
Anti-thyroglobulin	< 4,1 IU/mL	< 10 IU/mL	
Free T4 (Thyroxine)	14.8 pmol/	12.0 – 22.0 pmol/L	
Thyroglobulin (Tg)	61.7 pmol/L	0 - 60 pmol/L	
Thyroid stimulating hormone (TSH)	1.6 mU/L	0.5 - 5 mU/L	
Height	172.5 cm (+0.66 SDS)		
Weight	81.55 kg (+2.10 SDS for height)		

Abbreviations: IU/mL international units per milliliter, pmol/L picomoles per liter, mU/L milliunits per liter, SDS standard deviation score