HAYDARPAŞA NUMUNE MEDICAL JOURNAL

DOI: 10.14744/hnhj.2022.79069 Haydarpasa Numune Med J 2023;63(4):479–483

ORIGINAL ARTICLE



Fisher Grade and Lamina Terminalis Fenestration on Hydrocephalus in Patients with Bleeding Subarachnoidal Hemorrhage

Eyüp Varol

Department of Neurosurgery, Umraniye Training and Research Hospital, İstanbul, Türkiye

Abstract

Introduction: Incidence of shunt-dependent chronic hydrocephalus after aneurysmal subarachnoid hemorrhage (aSAH) is variable between 6% and 67%. LTF is an alternative intra-operative procedure which can be used in patients with aSAH which bleeds into ventricles. It allows the reorganization of the cerebrospinal fluid (CSF) circulation and decreases the CSF pressure and increases cerebral perfusion pressure. The aim of this study was to assess the short-term effects of LTF on hydrocephalus in patients with SAH.

Methods: 105 patients with a diagnosis of aSAH treated in Ümraniye Research and Training Hospital which underwent surgical clipping were included in our study. Some patients underwent LTF with an intraoperative decision. Our results were evaluated with regard to the presence of hydrocephalus, external ventricular drainage, and/or ventriculoperitoneal shunt need. **Results:** 105 patients with aSAH were included in the study. According to first CT imaging of these patients, Fisher scores were given. Thirty-one patients had scored 1, 24 scored 2, 24 scored 4, and 26 scored 4. In 25 of 55 patients with Fisher Scores 1–2, LTF was applied, and shunt-dependent hydrocephalus was observed in two of them in the long term. In 38 of 50 patients with Fisher Scores 3–4, LTF was applied, and shunt-dependent hydrocephalus was observed in 16 of them.

Discussion and Conclusion: Risk of hydrocephalus in LTF-applied patients was lower in Fisher Grade 1–2 patients when compared to Grade 3–4 patients. LTF is an easy and efficacious procedure that allows cerebral relaxation before surgical clipping and decreases the risk of developing hydrocephalus after clipping. Since it decreases the risk of developing hydrocephalus both in lower and higher Fisher Grade groups, although the decrease in risk is more in lower grade group, we recommend that LTF should be applied.

Keywords: Fenestration; fisher; hydrocephalus; lamina terminalis; subarachnoid hemorrhage.

A neurysmal subarachnoid hemorrhage (aSAH) is an A important subgroup of cerebral hemorrhagic strokes with 2–32 cases per 100.000 population every year^[1]. Most of the cases of SAH (>85%) are caused by ruptured aneurysms^[2]. aSAH is a fatal condition, in which 15% of patients die at the scene of incidence and other 40% die in the following month^[3]. To isolate the aneurysmal space

from the parental artery, surgical clipping and endovascular coiling with or without stent placement can be done and are the choices of treatment.

Hydrocephalus is an emergent surgical condition which hampers the clinical improvement of SAH patients^[4]. It can occur in the following hours acutely, or it can be a chronic complication^[5]. Acute hydrocephalus basically occurs due

Submitted Date: 05.10.2022 Revised Date: 11.10.2022 Accepted Date: 24.10.2022

Haydarpaşa Numune Medical Journal

OPEN ACCESS This is an open access article under the CC BY-NC license (http://creativecommons.org/licenses/by-nc/4.0/).



to the obstruction of CSF circulation in the early hours, whereas the time course for chronic hydrocephalus is variable. In patients with acute hydrocephalus, external ventricular drainage (EVD) is done to divert the cerebrospinal fluid (CSF) flow outside of the ventricles. Most of these patients can tolerate clamping of the EVD before discharge, whereas 30% of them need permanent shunt applications. [6] Chronic hydrocephalus cases requiring shunt surgery is reported to be higher than 20%^[7]. Thus, hydrocephalus is a common complication after aSAH. According to the recent studies, incidence of hydrocephalus after aSAH is between 17.2 and 31.2%^[8]. Furthermore, hydrocephalus is an independent factor to predict worse functional long-term outcomes after aSAH^[9]. Conventionally, ventriculoperitoneal shunt (VPS) is the treatment of choice after hydrocephalus. Lamina Terminalis Fenestration (LFT) allows free CSF flow from third ventricle to basal cisterns. It is a procedure which allows the cerebrum to relax in the conditions of increased intracranial pressure, especially in surgical clipping of aneurysms. Furthermore, it allows better CSF circulation, clearing of blood in the basal cisterns and enhances CSF dynamics, thus preventing hydrocephalus^[10]. Yaşargil is the first surgeon to apply LTF in anterior circulation as a part of neurovascular surgery^[11]. LTF is an alternative intra-operative procedure which can be used in patients with aSAH which bleeds into ventricles. It allows reorganization of the CSF circulation, decreases the CSF pressure, and increases cerebral perfusion pressure^[11,12]. The aim of this study to assess the short-term effects of LTF on hydrocephalus in patients with SAH.

Materials and Methods

105 patients with a diagnosis of aSAH treated in Ümraniye Research and Training Hospital that underwent surgical clipping of an aSAH were included in our study. Vital signs and consciousness of our patients were followed at a level one intensive care unit. Seizure prophylaxis was done with anti-epileptics, pain palliation was done with narcotic analgesics, and nimodipine was used to prevent vasospasm. In patients in with an aneurysm detected on diffusion subtraction angiography, imaging studies and operation were planned. Pre-operative hydrocephalus was treated with EVD. EVD was stopped before the operation and was continued intra-operatively, if required. According to post-operative CT scanning, EVD management was planned. Some patients underwent LTF with an intra-operative decision. If an LTF applied patient had and EVD, after clearing SAH, EVD was stopped, and ventricular enlargement was checked. If there was enlargement, a VPS operation was planned. Our results were evaluated with regard to the presence of hydrocephalus, EVD, and/or VPS need.

Radiologic Assessment

CT imaging was done at the time of admission, just after the operation and post-operative 48–72 h. In patients with rapidly deteriorating clinics, CT scans were done earlier.

Surgical Technique

Carotid and optic cisterns were dissected widely in both groups. Blood products in the ipsilateral Sylvian fissure and carotid cistern were cleared. Gyrus rectus resection was not done routinely and was only applied in cases where anterior communicating artery complex was not reachable with routine approaches. After opening carotid and optic cisterns, ipsilateral optic nerve was followed and dissected until reaching the frontal lobe. Then, frontal lobe was retracted, and lamina terminalis was seen. A 1 cm long incision of the avascular midline portion of lamina terminalis was done with a number 11 scalpel while securing neurovascular structures (Figs. 1 and 2). Patency of the perforation was proven with the observation of adequate CSF

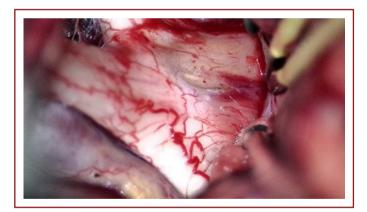

Figure 1. View of the lamina terminalis during surgery.

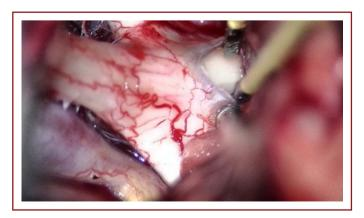

Figure 2. View of the lamina terminal opened during the operation.

flow. Then, Liliequist membrane was opened, and clots were removed from the interpeduncular cistern. In every case, at least 30 min before the closure of all anatomic layers, a 3% papaverine applied Gelfoam[®] sponge was placed on the clipped aneurysm.

This study was conducted in accordance with the Declaration of Helsinki and ethics committee approval was obtained from the institution where the study was conducted. (B.10.1.TKH.4.34.H.GP.0.01/378 – 23.06.2022).

Statistical Analysis

Student's T-test (parametric), Mann–Whitney Test (non-parametric), Chi-square test, and multivariate analyses were used to compare data. P<0.05 was considered statistically significant.

Results

105 patients with aSAH were included in the study. The mean age of the patients was 50.5. Forty-nine of the patients were male, and 56 of them were female. According to first CT imaging of these patients, Fisher scores were given. Thirty-one patients had scored 1, 24 scored 2, 24 scored 4, and 26 scored 4.

17 patients (12 females and 5 males) showed clinical signs of vasospasm. 20 cases (13 females and seven males) of hydrocephalus were detected at the time of admission and were treated with EVD perioperatively.

WFNS scores of these patients according to CT scans at admission were as follows: WFNS 1; 55 patients, WFNS 2; 19 patients, WFNS 3; 7 patients, WFNS 4; 15 patients; and WFNS 5; 9 patients.

Hunt-Hess Gradings were as follows: HH Grade 1; 34 patients, HH Grade 2; 43 patients, HH Grade 3; 10 patients, HH Grade 4; 11 patients; and HH Grade 5; 7 patients.

In 25 of 55 patients with Fisher Scores 1–2, LTF was applied, and shunt-dependent hydrocephalus was observed in two of them in the long term. In 38 of 50 patients with Fisher Scores 3–4, LTF was applied, and shunt-dependent hydrocephalus was observed in sixteen of them. In 4 patients with Fisher Scores 3–4, LTF was not done, and shunt-dependent hydrocephalus was observed. These data are summarized in Table 1.

Discussion

Incidence of shunt-dependent chronic hydrocephalus after aSAH is variable and reported between 6% and 67%^[4].

Yaşargil is the first surgeon to apply LTF as a part of neurovascular surgery in anterior circulation aneurysms^[11]. Tomasello et al.^[13] evaluated LTF's effect on preventing hydrocephalus. In 52 patients included, only 2 of them (4.2%) were reported to develop hydrocephalus in 12- and 60-month follow-ups. In 2002, Komotar et al.^[14] reported a decrease in hydrocephalus incidence in more than 80% of patients with a big cohort (582 cases) and underlined the significance LTF. Furthermore, LTF was not only associated with decreased incidence of hydrocephalus but also associated with lesser vasospasm and better clinical outcome^[15]. Thus, LTF was advised as a routine procedure in SAH patients^[1,11,16–19].

Nevertheless, therapeutic role of LTF has been questioned in the recent studies. Komotar et al.^[14] have failed to fine a significant difference between LFT applied and non-LFT applied patients since hydrocephalus rates were 25% and 20%, respectively. Negative results were also reported by other researchers. Cholan et al.^[20] applied an intraventricular contrast agent to evaluate the functional patency of LTF. In their report, CSF flow followed the physiologic pathway instead of draining into basal cisterns. To define the controversial role of LTF, a systematic review of 11 studies including 1973 patients was done. In these studies, hydrocephalus incidence in patients with and without LTF was 10% and 14%, respectively, and this difference lacked significance^[14]. However, baseline data of two groups were incoherent, and especially in the first group (LFT applied), there were more patients with worse clinical status at admission. High-grade SAH is a risk factor for shunt-dependent hydrocephalus,^[8,21] and because of that the question on effectivity of LTF is left unanswered. To answer this guestion, a well-organized randomized clinical trial was needed.

In the literature review we had done, there was only one RCT done on the topic to answer these controversies^[22]. This study including 50 patients, reported no significant difference between LTF applied and non-applied patients (24% against 16%). However, low-grade SAH patients were

 Table 1. Analysis of patients included in the study according to Fisher grade and hydrocephalus status

Fisher Score/Patient Count	Patient Count	LTF applied	Shunt-dependent hydrocephalus	LTF non-applied with shunt dependent hydrocephalus
Fisher 1–2	55	25	2	-
Fisher 3–4	60	38	16	4

over 90% and about 60% of patients were Fisher Grade 1–2. Since lower Hunt-Hess grades and Fisher grades have decreased chance of developing hydrocephalus, this cohort was inadequate to detect the efficacy. In addition, this study was clearly limited with a small sample size.

In our study, Fisher Grade 1–2 patients had a lower risk of developing hydrocephalus when compared to Fisher Grade 3–4. When patients with lower Fisher Grades were separately evaluated, LFT applied patients had significantly lower frequency of hydrocephalus. Therefore, as it lowers the hydrocephalus rates, we recommend LTF for patients with lower (Grade 1–2) and higher (Grade 3–4), while emphasizing its efficacy in lower Fisher Grade group.

Limitation of our study is the limited number of cases and its retrospective nature. Because of this, it is important that prospective randomized studies with large cohorts should be planned. Moreover, at the early pre-operative period, patency of LTF and adequacy of CSF flow should be checked with a CSF flow MRI.

Conclusion

The risk of hydrocephalus in LTF-applied patients was lower in Fisher Grade 1–2 patients when compared to Grade 3–4 patients. LTF is an easy and efficacious procedure that allows cerebral relaxation before surgical clipping and decreases the risk of developing hydrocephalus after clipping. LTF decreases the risk of developing hydrocephalus both in low and high Fisher Grade groups, although the decrease in risk is more in lower grade group, we recommend that LTF should be applied to both.

Ethics Committee Approval: This study was conducted in accordance with the Declaration of Helsinki and ethics committee approval was obtained from the institution where the study was conducted. (B.10.1.TKH.4.34.H.GP.0.01/378 – 23.06.2022).

Peer-review: Externally peer-reviewed.

Acknowledgment: I would like to thank Dr. Abuzer GÜNGÖR, whose knowledge, skills, and experience I benefited from in the realization of the operations in our article.

Conflict of Interest: None declared.

Financial Disclosure: The authors declared that this study received no financial support.

References

 Connolly ES Jr, Rabinstein AA, Carhuapoma JR, Derdeyn CP, Dion J, Higashida RT, et al; American Heart Association Stroke Council; Council on Cardiovascular Radiology and Intervention; Council on Cardiovascular Nursing; Council on Cardiovascular Surgery and Anesthesia; Council on Clinical Cardiology. Guidelines for the management of aneurysmal subarachnoid hemorrhage: A guideline for healthcare professionals from the American Heart Association/American Stroke Association. Stroke 2012;43:1711–37.

- Elhadi AM, Zabramski JM, Almefty KK, Mendes GA, Nakaji P, McDougall CG, et al. Spontaneous subarachnoid hemorrhage of unknown origin: Hospital course and long-term clinical and angiographic follow-up. J Neurosurg 2015;122:663–70.
- 3. Nieuwkamp DJ, Setz LE, Algra A, Linn FH, de Rooij NK, Rinkel GJ. Changes in case fatality of aneurysmal subarachnoid haemorrhage over time, according to age, sex, and region: A meta-analysis. Lancet Neurol 2009I;8:635–42.
- 4. Chen S, Luo J, Reis C, Manaenko A, Zhang J. Hydrocephalus after subarachnoid hemorrhage: pathophysiology, diagnosis, and treatment. Biomed Res Int 2017;2017:8584753.
- 5. Danière F, Gascou G, Menjot de Champfleur N, Machi P, Leboucq N, Riquelme C, et al. Complications and follow up of subarachnoid hemorrhages. Diagn Interv Imaging 2015;96:677–86.
- Lin CL, Kwan AL, Howng SL. Acute hydrocephalus and chronic hydrocephalus with the need of postoperative shunting after aneurysmal subarachnoid hemorrhage. Kaohsiung J Med Sci 1999;15:137–45.
- Gruber A, Reinprecht A, Bavinzski G, Czech T, Richling B. Chronic shunt-dependent hydrocephalus after early surgical and early endovascular treatment of ruptured intracranial aneurysms. Neurosurgery 1999;44:503–9.
- 8. Jabbarli R, Bohrer AM, Pierscianek D, Müller D, Wrede KH, Dammann P, et al. The CHESS score: A simple tool for early prediction of shunt dependency after aneurysmal subarachnoid hemorrhage. Eur J Neurol 2016;23:912–8.
- Taki W, Sakai N, Suzuki H; PRESAT Group. Determinants of poor outcome after aneurysmal subarachnoid hemorrhage when both clipping and coiling are available: Prospective Registry of Subarachnoid Aneurysms Treatment (PRESAT) in Japan. World Neurosurg 2011;76:437–45.
- 10. Lu J, Ji N, Yang Z, Zhao X. Prognosis and treatment of acute hydrocephalus following aneurysmal subarachnoid haemorrhage. J Clin Neurosci 2012;19:669–72.
- 11. Mao J, Zhu Q, Ma Y, Lan Q, Cheng Y, Liu G. Fenestration of lamina terminalis during anterior circulation aneurysm clipping on occurrence of shunt-dependent hydrocephalus after aneurysmal subarachnoid hemorrhage: Meta-analysis. World Neurosurg 2019;129:e1–5.
- Kuo LT, Huang AP. The pathogenesis of hydrocephalus following aneurysmal subarachnoid hemorrhage. Int J Mol Sci 2021;22:5050.
- Tomasello F, d'Avella D, de Divitiis O. Does lamina terminalis fenestration reduce the incidence of chronic hydrocephalus after subarachnoid hemorrhage? Neurosurgery 1999;45:827– 31.
- 14. Komotar RJ, Olivi A, Rigamonti D, Tamargo RJ. Microsurgical fenestration of the lamina terminalis reduces the incidence of shunt-dependent hydrocephalus after aneurysmal subarach-

noid hemorrhage. Neurosurgery 2002;51:1403–12.

- 15. Andaluz N, Zuccarello M. Fenestration of the lamina terminalis as a valuable adjunct in aneurysm surgery. Neurosurgery 2004;55:1050–9.
- 16. Akyuz M, Tuncer R. The effects of fenestration of the interpeduncular cistern membrane arousted to the opening of lamina terminalis in patients with ruptured ACoA aneurysms: A prospective, comparative study. Acta Neurochir Wien 2006;148:725–3.
- 17. Tao C, Fan C, Hu X, Ma J, Ma L, Li H, et al. The effect of fenestration of the lamina terminalis on the incidence of shunt-dependent hydrocephalus after aneurysmal subarachnoid hemorrhage (FISH): Study protocol for a randomized controlled trial. Medicine Baltimore 2016;95:e5727.
- Giussani C, Di Cristofori A. Lamina terminalis fenestration: An important neurosurgical corridor. Handb Clin Neurol 2021;180:217–26.

- Mao J, Zhu Q, Ma Y, Lan Q, Cheng Y, Liu G. Fenestration of lamina terminalis during anterior circulation aneurysm clipping on occurrence of shunt-dependent hydrocephalus after aneurysmal subarachnoid hemorrhage: Meta-analysis. World Neurosurg 2019;129:e1–5.
- 20. Chohan MO, Carlson AP, Hart BL, Yonas H. Lack of functional patency of the lamina terminalis after fenestration following clipping of anterior circulation aneurysms. J Neurosurg 2013;119:629–33.
- 21. Tso MK, Ibrahim GM, Macdonald RL. Predictors of shunt-dependent hydrocephalus following aneurysmal subarachnoid hemorrhage. World Neurosurg 2016;86:226–32.
- 22. Hatefi M, Azhary S, Naebaghaee H, Mohamadi HR, Jaafarpour M. The effect of fenestration of lamina terminalis on the vasospasm and shunt-dependent hydrocephalus in patients following subarachnoid haemorrhage. J Clin Diagn Res 2015;9:15–8.