

# Assessment of Quality of Root Canal Filling with C Point, Guttacore and Lateral Compaction Technique: A Confocal Laser Scanning Microscopy Study

🔟 Sudha YADAV, ២ Ruchika Roongta NAWAL, ២ Sarika CHAUDHRY, ២ Sangeeta TALWAR

## ABSTRACT

**Objective:** The purpose of this in vitro study was to compare the quality of root canal filling of C Point, GuttaCore and lateral compaction using confocal laser scanning microscopy.

**Methods:** Ninety recently extracted human mandibular incisors with single canal were selected. Canals were prepared with ProTaper instruments to size F3 and obturated using C Point, GuttaCore or lateral compaction technique. Endosequence BC sealer was labeled with Rhodamine B dye to allow analysis under a confocal microscope. The percentages of gutta-percha filled area (PGFA), sealer filled area (PSFA), voids (POV) and interfacial adaptation (IA) was assessed at 2, 5 and 8 mm from the apex, using image analysis software. Kruskal–Wallis followed by Mann Whitney U tests were used for data analysis, and the P value was set at 0.05 (P=0.05).

**Results:** No significant difference was seen among the three groups at 2 mm level for PGFA, PSFA and voids (P>0.05). At 5 and 8 mm levels, canals filled with GuttaCore had significantly higher PGFA and lower PSFA than lateral compaction and C Point. Highest POV was seen for lateral compaction group followed by C Point and GuttaCore.

**Conclusion:** Out of the three techniques examined, best results in terms of quality of root canal filling were observed for GuttaCore. C Point system was found to be associated with internal defects such as tears and delamination which may adversely affect the long term performance of this system.

**Keywords:** C point, confocal laser, GuttaCore, gutta percha filled area, inter facial adaptation, scanning microscopy (CLSM)

# HIGHLIGHTS

- This study compared the quality of obturation of C Point, GuttaCore and lateral compaction technique using CLSM and found that Guttacore obturations were most homogeneous at all the evaluated levels (2, 5 and 8mm from the apex).
- C Point obturation system was able to provide good apical seal but was found to be associated with internal defects.

### INTRODUCTION

Complete three-dimensional filling of the root canal system is an important requisite for successful endodontic treatment (1). Several root canal filling techniques have been developed over the years to achieve the goal of providing fluid tight seal. These include traditionally developed lateral compaction technique, single cone technique and techniques using thermo plasticized gutta percha. Thermo plasti-

cized gutta percha based root canal filling techniques include warm vertical compaction and carrier based root canal filling system. Several studies indicated that Carrier based systems produce better root canal fills compared to lateral condensation technique (2, 3). Guttacore (GC) is a recently introduced core-carrier system (Dentsply Maillefer, Ballaigues, Switzerland). Even though several developments have been made in core-carrier systems, Thermafil (TF) still remains the gold standard carrier based technique. Long term studies assessing the clinical outcomes of teeth filled with carrier based obturation system have shown high survival and success rate (4, 5). However, the presence of plastic carrier in TF made the retreatment and post space preparation difficult. In contrast, the core of GC is made up of special thermoset cross linked gutta percha which can endure high temperature generated by Thermaprep oven. The distinct advantages of GC over Thermafil are its ability to provide three dimensional filling of root canal system, easier retreatment and post space preparation (6).

Please cite this article as: Yadav S, Nawal RR, Chaudhry S, Talwar S. Assessment of Quality of Root Canal Filling with C Point, Guttacore and Lateral Compaction Technique: A Confocal Laser Scanning Microscopy Study. Eur Endod J 2020; 3: 236-41

From the Department of Conservative Dentistry and Endodontics (S.Y. ⊠ sudhayadav2788@gmail.com, R.R.N., S.C., S.T.) Maulana Azad Institute of Dental Sciences, New Delhi

Received 17 January 2020, Accepted 10 May 2020

Published online: 09 November 2020 DOI 10.14744/eej.2020.62534

This work is licensed under		
a Creative Commons		
Attribution-NonCommercial	$\bigcirc$	ക
4.0 International License.	$\bigcirc$	

All the above mentioned techniques of root filling use GuttaPercha (GP). However, GP presents certain inherent disadvantages such as lack of rigidity, poor adaptation to canal walls and a limited ability to fill canal irregularities/lateral canals (7). C Point is a recently introduced hygroexpandable nylon polymer based single cone root canal filling material. It is made up of a central polyamide core comprising of two nylon polymers and the outer layer is cross linked co polymer of acrylonitryl and vinylpyrrolidone (8). When in contact with moisture, the outer layer of C point undergoes radial non isotropic expansion which pushes the accompanying sealer in close proximity to canal wall, allowing it to adapt to canal irregularities.

The accompanying sealer (i.e. Endosequence BC Sealer, Brasseler, Savannah, GA, USA) is a premixed, injectable calcium silicate based sealer which sets in the presence of moisture. BC sealer has gained good reputation because of its biocompatibility, bioactivity and antibacterial properties. In the presence of biological fluids, calcium and phosphate ions present in BC sealer can precipitate to form apatite. This apatite forming ability is responsible for its bioactivity and excellent sealing ability (9). Furthermore, BC sealer undergoes slight expansion (0.2%) on setting which can further improve the seal (10). The only limitation with calcium silicate based sealers is that they might make retreatment procedure difficult (11).

With this background, the aim of this study was to compare the percentage of gutta-percha filled area (PGFA), sealer filled area (PSFA), voids (POV) and interfacial adaptation (IA) in mandibular incisors obturated with C point, GC or lateral compaction technique using confocal laser scanning microscopy (CLSM). The null hypothesis tested was that there is no difference in the quality of root canal filling in terms of PGFA, PSFA, POV and IA among the three experimental groups.

# MATERIALS AND METHODS

Ninety mandibular incisors with straight single canals were selected after confirming with bucco-lingual and mesio-distal radiographic views. Access to the root canal system was made. The working length was determined by deducting 1 mm from the tooth length, which had been determined by inserting a size 10 file into the canal until the tip of the file was just visible at the major apical foramen.

### **Root canal preparation**

After establishment of a glide path using ProGlider file (Dentsply Tulsa Dental, Tulsa, OK), ProTaper rotary files (Dentsply Tulsa Dental, Tulsa, OK) were used to clean and shape the root canals. During preparation and between each file, 1 mL of 5.25% sodium hypochlorite was used as an irrigant. All canals were prepared to F3 ProTaper file. After completion of instrumentation, all specimens were irrigated with 5 mL of 17% EDTA following the manufacturer's instructions and dried with paper points. Following this the specimens were randomly divided into 3 groups (n=30).

## **Root canal filling**

Endosequence BC sealer (Brasseler USA, Savannah, GA, USA) was mixed with Rhodamine B dye to an approximate concentration of 0.1% in order to allow visualization under confocal microscope (12). Using a size 30 lentulo spiral, Rhodamine

sealer mixture was applied thoroughly into the root canal keeping the instrument 2 mm short of apex.

Group 1: Lateral compaction - A size 30, 0.02 taper GP cone (Dentsply Maillefer) with tug back was selected. The master cone was coated with sealer and placed into the canal. A size 20 endodontic finger spreader (Dentsply Maillefer) was inserted 2 mm short of the working length. Accessory gutta-percha cones of size 20, 0.02 taper (Dentsply Maillefer) were inserted until the entire length of the root canal was filled. The cones were sectioned with a heated instrument at the level of canal orifice and compacted with plugger.

Group 2: GC - 30/.04 Obturator was heated in a GC oven (Dentsply Maillefer, Ballaigues, Switzerland). Sealer was applied with the help of lentulo spiral and the Obturator was inserted slowly into the canal until it reached the working length. Excess of GP was removed with a heated plugger after breaking the carrier by twisting.

Group 3: C Point - A F3 C point (EndoTechnologies, LLC, Shrewsbury, MA, USA) with tug back was selected. After being lightly coated with a sealer it was inserted into the prepared root canal to the working length. Excess material was removed at the level of canal orifice using bur in a slow speed handpiece without water.

In all the groups, access cavity was sealed with 3 mm thick provisional restorative material (Coltosol F; Coltene) after root canal filling. A single operator performed all the clinical procedures. All the specimens were stored at 37°C and 100% humidity for 1 week to allow the materials to set completely. The specimens were sectioned horizontally at 2, 5 and 8 mm from the apex using a 0.3 mm lsomet saw at 200 rpm under continuous water cooling to prevent generation of frictional heat. Then, the surfaces were polished using sandpaper under running water to eliminate debris from the cutting procedure.

### **CLSM Evaluation**

Images were recorded at 100X using an Olympus FV1000 confocal microscope (Olympus FluoView<sup>™</sup> FV1000). Image analysis was performed using Adobe Photoshop 7.0 (Adobe Systems, San Jose, CA). From the images obtained, total canal area, sealer filled area and void occupied area was measured in mm<sup>2</sup>. For calculating gutta percha filled area, following equation was used:

Gutta percha filled area=Total canal area-(sealer filled area+void filled area)

Next, the percentages of gutta-percha, sealer and voids in each section were calculated. The measurements were repeated twice to ensure reproducibility. To evaluate interfacial adaptation, all sealer-dentine interfaces were checked for gap containing region. The interface adaptation was determined by calculating the ratio between the gap-containing regions and total sealer/dentine interface at 2, 5 and 8 mm.

Statistical analysis was performed using the nonparametric Kruskal–Wallis test followed by Mann Whitney U test (P<0.05) in the SPSS 17 software (SPSS Inc. Chicago, USA).

#### RESULTS

From the 90 teeth, 270 sections were evaluated. No significant differences were found amongst the groups for the interfacial adaptation and percentage of voids in all the evaluated levels (P>0.05). The median and range of the percentage of the evaluated criteria are shown in Table 1.

The results in terms of PGFA, PSFA and POV at the 2 mm level revealed that the gutta-percha, sealer and voids area were similar amongst the three groups. At 5 and 8 mm levels, GC had significantly more gutta-percha and less sealer percentages than lateral compaction and C Point. Overall, lateral compaction technique had a higher incidence of voids. Coronal sections showed greater percentage of voids as compared to apical and middle sections for all the groups. Figures 1, 2 and 3 show representative sections of the gutta-percha filled area

and sealer filled area in lateral compaction, GC and C Point group, respectively. Figure 4a and 4b show the presence of void and a gap containing region at sealer-dentine interface, respectively.

Internal defects were observed in root canals obturated with C Point; in some of the samples tears in outer hydrogel layer of C point (Fig 5a) and delamination between the outer hydrogel and sealer layer (Fig 5b) was also observed.

#### DISCUSSION

In the present study, gutta percha and sealer filled area were taken as the parameters for assessing quality of root canal filling of two novel materials (i.e. GC and C Point). In past, the quality of root canal filling was usually assessed by measuring apical or coronal leakage. However, the clinical significance

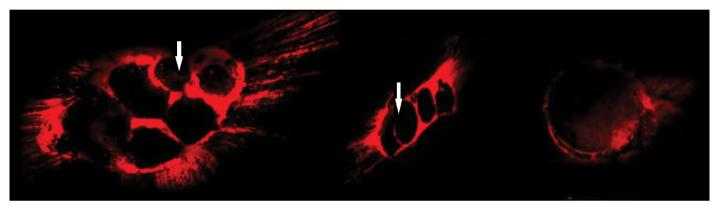

Figure 1. Representative CLSM images taken at 2, 5 and 8 mm levels in lateral compaction group. The presence of accessory cones can be easily appreciated in 5 and 8 mm level sections (marked with arrow)

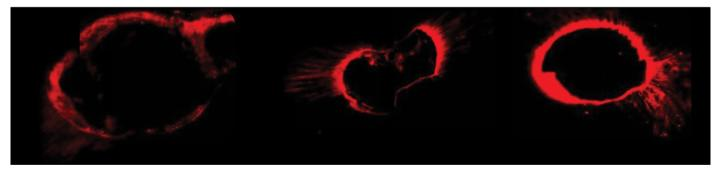

Figure 2. Representative CLSM images taken at 2, 5 and 8 mm levels in Guttacore group. Dense filling with minimum sealer thickness can be noted at all the levels

	2 mm		5 mm			8 mm						
Group	IA	PGFA	PSFA	POV	IA	PGFA	PSFA	POV	IA	PGFA	PSFA	POV
Lateral compaction	<b>0</b> ª	88.25ª	9.35ª	<b>0</b> ª	7.15ª	67.3ª	28.25ª	1.05ª	7.9ª	70.9ª	26.15ª	1.85ª
	(0-24)	(49.5-96.1)	(3.7-43.3)	(0-13.2)	(0-26.4)	(41.9-82.8)	(17.2-45.8)	(0-17.2)	(0-23.8)	(50.1-89.6)	(10.4-36.9)	(0-25.6)
GC	<b>0</b> <sup>a</sup>	93.2 <sup>b</sup>	6.8ª	<b>0</b> <sup>a</sup>	1.45ª	81.25 <sup>♭</sup>	17.25 <sup>b</sup>	<b>0</b> ª	2.95ª	82.3 <sup>b</sup>	16.4 <sup>b</sup>	<b>0</b> <sup>a</sup>
	(0-16.5)	(64.9-98.5)	(1.5-33.8)	(0-5.9)	(0-20.6)	(61.1-92.4)	(7.6-31.5)	(0-10.5)	(0-19.4)	(65.4-93.8)	(6.2-27.1)	(0-10.9)
C Point	<b>0</b> <sup>a</sup>	94.2 <sup>b</sup>	5.55ª	<b>0</b> <sup>a</sup>	1.25ª	77.85°	21.05°	0.5ª	2.2ª	78.4 <sup>b</sup>	18.85°	0.6ª
	(0-10.3)	(76.2-97.6)	(1.3-23.6)	(0-8.1)	(0-20.7)	(53.2-89.4)	(10.6-37.4)	(0-13.6)	(0-21.7)	(56.2-92.6)	(7.4-27.9)	(0-17.8)
P value	0.061	0.006	0.038	0.009	0.281	<0.001	<0.001	0.038	0.075	<0.001	<0.001	0.204

TABLE 1. Values for interfacial adaptation (IA), PGFA, PSFA and POV at 2, 5 and 8 mm sections

Values represent median and range. Different letter in each column indicates statistically significant differences (P<0.05). IA: Interfacial adaptation, PGFA: Percentages of gutta-percha filled area, PSFA: Percentages of sealer filled area, POV: Percentages of voids



Figure 3. Representative CLSM images taken at 2, 5 and 8 mm levels in C Point group

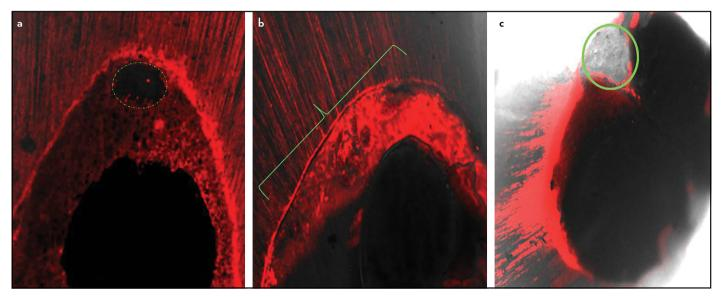

Figure 4. (a) Voids can be appreciated within the sealer mass (circled area). (b) Presence of gap at sealer-dentine junction (bracket) is clearly distinguishable. (c) Unclean debris filled area (circled) in the root canal cross section which can be readily appreciated in CLSM images

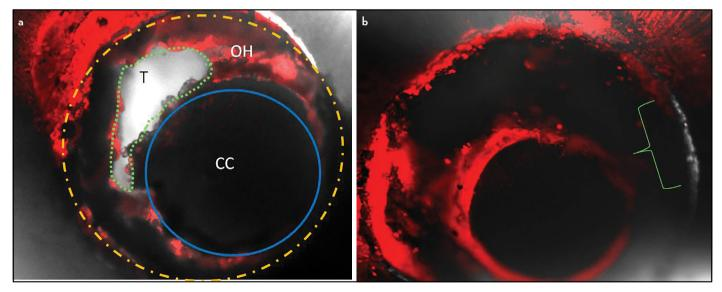

Figure 5. (a) The two layers of C point i.e central core (CC) and outer hydrogel (OH) are clearly distinguishable in CLSM images. Non uniform expansion of OH layer is also evident. One accidental finding was the presence of tear/rupture (T) seen in OH layer. (b) Delamination between the OH layer and sealer layer can be observed

of these methodologies is doubtful (13). The techniques that measure the PGFA or PSFA are often preferred because of their reliability. It is based on the fact that most of the sealers show

some sort of solubility with time, and also shrinks on setting, whereas gutta-percha is comparatively more dimensionally stable (14). Hence, a good quality root canal filling should comprise of maximum amount of gutta percha and minimal sealer thickness.

Stereomicroscopy, scanning electron microscopy (SEM), transmission electron microscopy (TEM) and CLSM are the most commonly used techniques to assess PGFA (15, 16). CLSM offers several advantages over SEM. It doesn't require special specimen processing, and observations are made under near normal conditions. Compared to SEM, CLSM specimen processing is nondestructive and is associated with lesser artifacts (17). Also presence of debris in some of the root canal sections could also be easily appreciated in CLSM (Fig 4c). Both voids and debris filled areas appear as dark zones, and it is not possible to discern between the two in other modes of image acquisition such as stereomicroscopy.

In the present study, GC and C point represented the carrier based technique and single cone technique, respectively. These two techniques were compared to lateral compaction technique which is still considered a gold standard technique (18). It has been proven in several studies that GC results in high quality homogeneous canal filling as compared to single cone obturation systems (19, 20). But to the best of knowledge, no study has compared GC and C Point in terms of quality of root canal filling using CLSM. That's why the current study was designed to compare the quality of root filling using GC and C Point.

BC sealer was used with both warm and cold canal filling technique in our study. It has been documented in the literature that properties of calcium silicate based sealers are adversely affected by heating (21), and hence, it should not be used with warm canal filling techniques. However, a recent study has shown that properties of BC sealer are superior to resin based sealer when used with warm root canal filling techniques (22).

No significant difference was observed in terms of PGFA and PSFA at 2 mm level (P>0.05). The results are in accordance with several studies which have concluded that single cone filling technique can effectively fill the apical third (23, 24). Although C Point is technically used in a single-cone obturation technique, this material uses the property of hygroscopic expansion to fill the gaps present between canal wall and obturation point.

At 5 and 8 mm levels, canals filled with GC produced significantly higher PGFA and lower PSFA than that in the other groups (P<0.05). Even after hygroscopic expansion, C Point was not able to provide effective seal at 5 mm and 8 mm level and was found to be heavily dependent on sealer. These results are in agreement with previous studies (24, 25) which concluded that single cone filling techniques are often associated with lower PGFA and higher PSFA.

Percentage of voids was least for canals filled with GC at all assessed levels. This observation substantiates the results of a micro computed tomography and SEM analysis done by Li et al in 2014 (26), which concluded that GC filling was associated with lesser number of voids as compared to lateral compaction (26). Maximum percentage of voids was found for lateral compaction group followed by C Point. This could be attribut-

ed to the limitation of the lateral compaction technique to allow a homogeneous layer of sealer in the entire root canal walls as previously shown (27). The results for C point are in accordance with previous studies which state that single cone filling techniques are heavily dependent on sealer particularly in middle and coronal third leading to greater number of voids within the sealer mass (25, 28).

Internal defects (tears and delamination) are one accidental finding observed in this study with C Point root canal filling. A study done by Didato et al investigated the percentage change in C Point diameter when in contact with water, and concluded that C Point undergoes a maximum of 14.4% increase in diameter within first 20 minutes of water immersion (29). This huge amount of expansion might result in rupture of the cross linked polymer present in hydrogel layer. Presence of tearing defects and delamination in C Point filling was also confirmed by Phase Contrast-enhanced Micro-Computed Tomographic study done by Moinzadeh et al (30). Presence of such defects might result in microleakage and can potentially reduce the long term performance of C Point root filling.

In future, research should be done to study the impact of internal defects seen in C Point filling on the long term clinical performance of this material. Also C Point undergoes a large amount of expansion within a very short period of time (29). Whether such rapid expansion leads to crack initiation in the radicular dentine needs to be evaluated in the future investigations.

#### CONCLUSION

Within the limitations of this study, it can be concluded that root canal filled with GC exhibited homogenous filling with high PGFA and lower voids at all the evaluated levels. In case of C Point, the unique property of hygroscopic radial expansion could not translate into better root canal filling quality. The presence of internal defects in C Point root canal filling system is a matter of concern and needs further investigation.

#### Disclosures

**Conflict of interest:** None declared.

**Ethics Committee Approval:** Ethical clearance was obtained from institutional Ethical Committee (Date: 02 September 2016 Number: MAIDS/ethical committee/15).

Peer-review: Externally peer-reviewed.

Financial Disclosure: None declared.

Authorship contributions: Concept – S.Y., R.R.N., S.C., S.T.; Design – S.Y., R.R.N., S.C., S.T.; Supervision – S.Y., R.R.N., S.C., S.T.; Funding - R.R.N., S.C., S.T.; Materials - S.Y.; Data collection &/or processing – S.Y.; Analysis and/or interpretation – S.Y.; Literature search – S.Y., R.R.N., S.C., S.T.; Writing – S.Y., R.R.N.; Critical Review – S.Y., R.R.N., S.C., S.T.

#### REFERENCES

- 1. Schilder H. Filling root canals in three dimensions. Dent Clin North Am 1967; 723–44.
- Soo WK, Thong YL, Gutmann JL. A comparison of four gutta-percha filling techniques in simulated C-shaped canals. Int Endod J 2015; 48(8):736–46.
- 3. Clark DS, ElDeeb ME. Apical sealing ability of metal versus plastic carrier Thermafil obturators. J Endod 1993; 19(1):4–9. [CrossRef]

- Pirani C, Zamparini F, Peters OA, Iacono F, Gatto MR, Generali L, et al. The fate of root canals obturated with Thermafil: 10-year data for patients treated in a master's program. Clin Oral Investig 2019; 23(8):3367–77.
- Atav Ates A, Dumani A, Yoldas O, Unal I. Post-obturation pain following the use of carrier-based system with AH Plus or iRoot SP sealers: a randomized controlled clinical trial. Clin Oral Investig 2019; 23(7):3053–61.
- Beasley RT, Williamson AE, Justman BC, Qian F. Time required to remove guttacore, thermafil plus, and thermoplasticized gutta-percha from moderately curved root canals with protaper files. J Endod 2013; 39(1):125-8.
- Gesi A, Raffaelli O, Goracci C, Pashley DH, Tay FR, Ferrari M. Interfacial strength of Resilon and gutta-percha to intraradicular dentin. J Endod 2005; 31(11):809–13. [CrossRef]
- Arora S, Hegde V. Comparative evaluation of a novel smart-seal obturating system and its homogeneity of using cone beam computed tomography: In vitro simulated lateral canal study. J Conserv Dent 2014; 17(4):364–8. [CrossRef]
- Zamparini F, Siboni F, Prati C, Taddei P, Gandolfi MG. Properties of calcium silicate-monobasic calcium phosphate materials for endodontics containing tantalum pentoxide and zirconium oxide. Clin Oral Investig 2019; 23(1):445–57. [CrossRef]
- 10. Kossev D, Stefanov V. Ceramics-based sealers as new alternative to currently used endodontic sealers. Roots 2009; 1:42–8.
- 11. Hess D, Solomon E, Spears R, He J. Retreatability of a bioceramic root canal sealing material. J Endod 2011; 37(11):1547–9. [CrossRef]
- D'Alpino PH, Pereira JC, Svizero NR, Rueggeberg FA, Pashley DH. Use of fluorescent compounds in assessing bonded resin-based restorations: a literature review. J Dent 2006; 34(9):623–34. [CrossRef]
- Wu MK, Wesselink PR. Endodontic leakage studies reconsidered. Part I. Methodology, application and relevance. Int Endod J 1993; 26(1):37–43.
- Kontakiotis EG, Wu MK, Wesselink PR. Effect of sealer thickness on long-term sealing ability: a 2-year follow-up study. Int Endod J 1997; 30(5):307–12. [CrossRef]
- Imura N, Kato AS, Hata GI, Uemura M, Toda T, Weine F. A comparison of the relative efficacies of four hand and rotary instrumentation techniques during endodontic retreatment. Int Endod J 2000; 33(4):361–6.
- Betti LV, Bramante CM. Quantec SC rotary instruments versus hand files for gutta-percha removal in root canal retreatment. Int Endod J 2001; 34(7):514–9. [CrossRef]
- Kok D, Húngaro Duarte MA, Abreu Da Rosa R, Wagner MH, Pereira JR, Só MV. Evaluation of epoxy resin sealer after three root canal filling techniques by confocal laser scanning microscopy. Microsc Res Tech 2012; 75(9):1277–80. [CrossRef]

- Peng L, Ye L, Tan H, Zhou X. Outcome of root canal obturation by warm gutta-percha versus cold lateral condensation: a meta-analysis. J Endod 2007; 33(2):106–9. [CrossRef]
- Neuhaus KW, Schick A, Lussi A. Apical filling characteristics of carrierbased techniques vs. single cone technique in curved root canals. Clin Oral Investig 2016; 20(7):1631–7. [CrossRef]
- Schäfer E, Schrenker C, Zupanc J, Bürklein S. Percentage of Gutta-percha Filled Areas in Canals Obturated with Cross-linked Gutta-percha Corecarrier Systems, Single-Cone and Lateral Compaction Technique. J Endod 2016; 42(2):294–8. [CrossRef]
- 21. Heran J, Khalid S, Albaaj F, Tomson PL, Camilleri J. The single cone obturation technique with a modified warm filler. J Dent 2019; 89:103181.
- Al-Hiyasat AS, Alfirjani SA. The effect of obturation techniques on the push-out bond strength of a premixed bioceramic root canal sealer. J Dent 2019; 89:103169. [CrossRef]
- Nica LM, Didilescu A, Rusu D, Bacila A, Stratul SI. Photomicrographic evaluation of the apical sealing capacity of three types of gutta-percha master cones: an in vitro study. Odontology 2012; 100(1):54–60. [CrossRef]
- 24. Al-Hadlaq SM, Al-Jamhan A, Alsaeed T. Comparison of the single cone and cold lateral compaction techniques in sealing 0.04 taper root canal preparations. Gen Dent 2010; 58(5):e219–22.
- Schäfer E, Köster M, Bürklein S. Percentage of gutta-percha-filled areas in canals instrumented with nickel-titanium systems and obturated with matching single cones. J Endod 2013; 39(7):924–8. [CrossRef]
- Li GH, Niu LN, Selem LC, Eid AA, Bergeron BE, Chen JH, et al. Quality of obturation achieved by an endodontic core-carrier system with crosslinked gutta-percha carrier in single-rooted canals. J Dent 2014; 42(9):1124–34. [CrossRef]
- 27. Wu MK, Ozok AR, Wesselink PR. Sealer distribution in root canals obturated by three techniques. Int Endod J 2000; 33(4):340–5. [CrossRef]
- Crasta SA, Nanjundasetty JK, Panuganti V, Marigowda JC, Kumar S, Kumar A. Volumetric analysis of root canals obturated with cold lateral condensation, single-cone and thermoplasticized gutta-percha techniques using spiral computed tomography: An in vitro study. Saudi Endod J 2014; 4(2):64–9. [CrossRef]
- 29. Didato A, Eid AA, Levin MD, Khan S, Tay FR, Rueggeberg FA. Time-based lateral hygroscopic expansion of a water-expandable endodontic obturation point. J Dent 2013; 41(9):796–801. [CrossRef]
- Moinzadeh AT, Farack L, Wilde F, Shemesh H, Zaslansky P. Synchrotronbased Phase Contrast-enhanced Micro-Computed Tomography Reveals Delaminations and Material Tearing in Water-expandable Root Fillings Ex Vivo. J Endod 2016; 42(5):776–81. [CrossRef]