A Rare Cause of Acute Renal Failure: Leriche Syndrome

Akut Böbrek Yetmezliginin Nadir Bir Sebebi: Leriche Sendromu

Seydahmet Akın¹, Sinan Kazan¹, Bilge Kalkan², Mehmet Aliustaoğlu¹

Dr. Lütfi Kırdar Kartal Eğitim ve Araştırma Hastanesi, İç Hastalıkları Kliniği, Istanbul, Turkey.
Dr. Lütfi Kırdar Kartal Eğitim ve Araştırma Hastanesi, Aile Hekimliği Kliniği, Istanbul, Turkey.

ABSTRACT

Leriche Syndrome is characterized with occlusive atherom plaques at aortic bifurcation obstructing iliac arteries. Renal arteries are involved in only 10% of patients. Renal artery involvement may be a rare cause of renal impairment. We report a Leriche sydrome case presenting with acute renal failure.

Key Words: atherosclerosis, Leriche syndrome, Renal insufficiency.

ÖZET

Leriche Sendromu iliak arterlerde tıkanıklığa sebep olan aortik bifurkasyonda oklüzif aterom plakları ile karakterizedir. Renal arterler sadece %10 hastada tutulabilir. Renal arter tutulumu akut böbrek yetmezliğinin nadir bir sebebidir. Akut böbrek yetmezliği ile başvuran bir Leriche sendromu olgusunu bildiriyoruz

Anahtar Kelimeler: ateroskleroz, Leriche sendromu, Renal yetmezlik.

İletişim Bilgileri

Sorumlu Yazar: Mehmet Ali Ustaoğlu Yazışma Adres: Dr. Lütfi Kırdar Eğitim ve Araştırma Hast. İç Hastalıklar Kliniği Kartal. İstanbul Tel: +90 542 422 47 00 E-posta: mehmetaliustaoglu@yahoo.com Makale Gönderi: 19.12.2013 Makale Kabul: 17.02.2014

INTRODUCTION-PURPOSE

Leriche Syndrome (LS), first defined by a French surgeon Rene Leriche, is characterized with claudication, pain during rest, necrosis at skin and distal sites and impotence resulted from gradual progression of atherosclerosis and subsequent occlusive atherom plaques at aortic bifurcation obstructing iliac arteries (1, 2). Ninety Percent of obstuction is localized at infrarenal region, although renal arteries are involved in only 10% of cases. It is frequently seen in males at the ages between 40 to 60 (3, 4). Here we present a report of an acute renal failure case caused by LS involving renal arteries.

CASE REPORT

Fifty-two year old male presenting fa-tigue and oliguria was admitted to the emer-gency room. Lab work up (Table 1) showed increased serum urea-creatinine levels and the patient was referred to the internal medicine department. Patient was conscious and coopera-tive with mild distress. His medical history was significant with hypertension and 60 package/ year smoking. Blood pressure measured from the left and right arms were 130/80 mmHg and 140/00 mmHg. 140/90 mmHg, respectively. Body temperature was within normal limits (36,6 C⁰-axillary). Peripheral pulses were abnormal with the lack of bilateral femoral as well as their distal pulses. The rest of the physical exam was unremarkable. One year ago, abdominal aorta angiography was done at another center in order to evaluate the etiology of acute severe abdominal pain (Figure 1); and it revealed complete occlusion at infrarenal region; moreover, claudication and impo-tence were accompanied to the complete occlu-sion, therefore LS was diagnosed at that time. Clinicians considered surgical management; however, patient had claudication for each 500-600 meters of walking distance, so symptomatic approach was decided. We investigated acute renal failure on the patient; nausea, vomiting or diarrhea were absent, there were no exposure of potential renotoxic medications and procedures including non-steroid antiinflammatory drugs, antibiotics, herbal remedies, contrast-enhanced imaging. Two months prior to presentation, renal functions were within normal limits. Following renal Doppler ultrasound imaging demonstrated atrophic left kidney, tri-phasic flow pattern in right renal artery. Renal artery magnetic reso-nance angiography was also performed and complete occlusion at left renal artery and 30% obstruction at left left artery were seen. Patient was then consulted to cardiovascular surgery and aorta-bifemoral bypass procedure was planned and he was referred to cardiovascular surgery for the operation.

Test	Result	Normal Range
WBC	7,3 x103/µL	4,4-10,4 ×103/µ
Hb	13,9 gr/dl	14-18 gr/dl
PLT	213 x103/µL	150-450 x103/µL
Urea	196 mg/dl	17-50 mg/dl
Creatinine	4,96 mg/dl	0,6-1,1 mg/dl
AST	27 U/lt	0-45 U/lt
ALT	34 U/lt	0-45 U/lt
Na+	139 mmol/lt	136-146 mmol/lt
K+	5,0 mmol/lt	3,5-5,1 mmol/lt
CI-	103 mmol/lt	95-115 mmol/lt
Ca+2	8,6 mg/dl	8,4-10,5 mg/dl
Albumin	3,5 gr/dl	3,5-5,2 gr/dl
Total Billirubin	0,9 mg/dl	0,3-1,2 mg/dl

Tablo 1. Lab Values at Presentation.

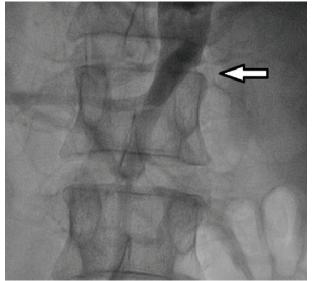

Figure 1. Complete aortic occlusion in angiography one year prior to presentation

DISCUSSION

LS is an atherosclerotic complication and mostly encountered by cardiovascular surgery. Initial symptoms are claudication, erectile dysfunction and weight loss and coronary artery disease or chronic renal faiure may co-exist (3). Even at the level of complete distal aortic occlusion, life can be sustained with several anastomoses, most importantly with superior and inferior epigastric arteries (5). Sugimoto et al followed up 29 patients with LS with a mean age 60.7, and recommend anatomic bypass as a therapeutic approach (6). Advanced age of this patient population requires techniques with lower perioperative mortality; endovascular surgery has therefore been preffered method recently (7). Marrocco et al reported that 3-8.5% of aorto-ileal occlusive diseases are infrarenal aortic occlusion (8). infrarenal aortic occlusions are grouped as distal or proximal; distal type is presented with classical LS symptomatology; where as proximal type may effect renal artery and may cause acute renal failure, as seen in our case. Proximal lesions may also cause intestinal infarcts, or as Akhaddar et al reported, it may result in paraplegias (9). Occasionally, gradual progression may lead to chronic renal failure (10). Diehm et al suggested that ankle brachial index may be used to screen

LS, as it is used as a screening method for other peripheral artery diseases (11). LS might be considered in patients presented with acute renal failure to internal medicine or nephrology clinics; particularly in patients having rapid disease progression with advanced age and history of diabetes, hypertension and coronary artery disease. Moreover, renovascular hypertension is a concern for LS cases which angiotensin converting enzyme inhibitors may be contraindicated because they may cause acute renal injury (12). Cautious selection of antihypertensive agents and thorough follow up in renal functions are essential in this patient group. Increased life expectancy, improvements in management of cardio-metabolic diseases as well imaging procedures may be related to an increase in LS incidence.

REFERENCES

1. Treska V, Certík B, Cechura M, Molácek J, Sulc R, Houdek K. Leriche's syndrome. Rozhl Chir. 2013 Apr;92(4):190-3.

2. Leriche R, Morel A. The syndrome of thrombotic obliteration of the aortic bifurcation. Ann Surg 127: 193-206, 1948.

3. Keller K, Beule J, Oliver Balzer J, Coldewey M, Munzel T, Dippold W, Wild P. A 56-year-old man with coprevalence of Leriche syndrome and dilated cardiomyopathy: case report and review. Wien Klin Wochenschr. 2013 Dec 17. [Epub ahead of print]

4. Erskine JM, Gerbode FL, French SW, 3rd, Hood RM. Surgical treatment of thrombotic occlusion of aorta and iliac arteries; the Leriche syndrome. AMA Arch Surg. 1959;79(1):85–93. [PubMed]

5. Ellis H. René Leriche: the Leriche syndrome. J Perioper Pract. 2013 Jun;23(6):147-8.

6. Sugimoto T, Ogawa K, Asada T, Mukohara N, Higami T, Obo H, Gan K, Kitano I, Izumi Y. Leriche syndrome. Surgical procedures and early and late results. Angiology. 1997 Jul;48(7):637-42.

7. Setacci C, Galzerano G, Setacci F, De Donato G, Sirignano P, Kamargianni V, Cannizzaro A, Cappelli A .Endovascular approach to Leriche syndrome .J Cardiovasc Surg (Torino). 2012 Jun; 53(3):301-6.

8. Marrocco-Trischitta MM, Bertoglio L, Tshomba Y, Kahlberg A, Marone EM, Chiesa R. The best treatment of juxtarenal aortic occlusion is and will be open surgery. J Cardiovasc Surg (Torino). 2012 Jun; 53(3): 307-12.

9. Akhaddar A, Eljebbouri B, Saouab R, Boucetta M. Acute paraplegia revealing Leriche syndrome. Intern Med. 2012;51(8):981-2. Epub 2012 Apr 15.

10. Song K, Qiu B, Chen C, Shi X, Shi Y. Leriche syndrome masquerading as chronic kidney disease. Clin Nephrol. 2013 Apr 16 [Epub ahead of print].

11. Diehm C, Schuster A, Allenberg JR, Darius H, Haberl R, Lange S, Pittrow D, Stritzky B, Tepohl G, Trampisch HJ. High prevalence of peripheral arterial disease and co-morbidity in 6880 primary care patients: cross-sectional study. Atherosclerosis. 2004;172(1):95–105. doi: 10.1016/S0021-9150(03)00204-1. [PubMed] [Cross Ref]

12. Hricik DE, Dunn MJ. Angiotensin-converting enzyme inhibitor-induced renal failure: causes, consequences, and diagnostic uses. J Am Soc Nephrol. 1990;1(6):845– 58. [PubMed].