

# Renal Hücreli Kanser Nedeniyle Nefrektomi Yapılan Olguda 16 yıl Sonra Gelişen İzole Beyin Metastazı

# Solitary Cerebral Metastases from Renal Cell Carcinoma 16 years After Nephrectomy

Özge Gümüşay<sup>1</sup>, Mustafa Benekli<sup>1</sup>, Efnan Algın<sup>2</sup>, Onur Ertunç<sup>3</sup>, Ömer Uluoğlu<sup>3</sup>, Aydın Paşaoğlu<sup>4</sup>, Yusuf Öner<sup>5</sup>, Ahmet Özet<sup>1</sup>

<sup>1</sup>Gazi Üniversitesi, Tıp Fakültesi, Tıbbi Onkoloji Bilim Dalı, Ankara, Türkiye
<sup>2</sup>Numune Eğitim ve AraştırmaHastanesi, Tıbbi Onkoloji Kliniği, Ankara, Türkiye
<sup>3</sup>Gazi Üniversitesi, Tıp Fakültesi, Patoloji Ana Bilim Dalı, Ankara, Türkiye
<sup>4</sup>Gazi Üniversitesi, Tıp Fakültesi, Beyin Cerrahisi Ana Bilim Dalı, Ankara, Türkiye
<sup>5</sup>Gazi Üniversitesi, Tıp Fakültesi, Radyoloji Ana Bilim Dalı, Ankara, Türkiye

Received: 14.07. 2014 Accepted:09.08.2014 DOI: 10.5505/aot.2014.47966

#### ÖZET

Tanıdan 10 yıl sonar gelişen local nüks ve uzak metastaz, renal hücreli kanserin (RCC) geç rekkürrensi olarak adlandırılır. Geç rekürrens %4.7-11 oranında görülmektedir. Bu olgu sunumunda RCC nedeniyle nefrektomi yapılan ve 16 yıl sonra soliter beyin metastazı gelişen 54 yaşındaki kadın hastayı tartışmayı amaçladık. İntrakranial tumor nedeni ile gross total eksizyon yapıldı. Patolojik tanısı RCC metastazı olarak saptandı. Yapılan immune histokimyasal incelemede beyin metastazı ile 16 yıl once yapılan nefrektomi patolojisinin aynı olduğu saptandı. Postoperatif hastaya gamma-knife uygulandı. Hastaya interferon başlandı. Erken evre RCC hastalarında da yıllık kontrollerin >10 yıl sonra da devam edilmesi ile nüksün erken saptanması ile cerrahi rezeksiyon şansı sağlayabilir. Gelecekte yapılan çalışmalarla, gerçekkürens gelişiminde rolalan risk faktörlerinin belirlenmesi uzun takip süresi gereken hastalaları belirleme de katkı sağlayacaktır.

Anahtar Kelimeler: Geç Rekürrens; Renal Hücreli Kanser; Beyin Metastazı

### **ABSTRACT**

Late recurrence of RCC was described as developing local recurrence or distant metastasis with a latency period of more than 10 years after nephrectomy. The rate of late recurrence after nephrectomy ranges from 4.7% to 11%. Here we report the case of a 54 year-old white female with RCC who developed brain metastasis 16 years after nephrectomy. Gross total resection of intracranial tumor was performed. Histologic examination and immunohistochemical profile of the primary renal tumor and metastatic cranial tumor showed identical morphology and immunophenotype. She was treated with gamma knife stereotactic radiosurgery. Postoperatively, the patient received interferon. Long term surveillance in RCC could be important for earlier detection of recurrence and provide chance for surgical resection. Future studies and long follow up are needed to identify risk factors for late recurrence in patients with RCC.

Key Words: LateRecurrence; Renal Cell Carcinoma; Brain Metastasis.

## Introduction

Brain metastasis in patients with renal cell carcinoma (RCC) is associated with poor prognosis(1). Single brain metastasis of RCC is very rare with a reported incidence of 0.6-2.5% in large autopsy series(2). Late recurrence of RCC was described as developing local recurrence or distant metastasis with a latency period of more than 10 years after nephrectomy (3). The rate of late

recurrence after nephrectomy ranges from 4.7% to 11% (1,4). Primary tumor size, stage and histologic subtype were reported as predictive factors associated with late recurrence (5). Here we report the case of a 54 year-old white female with RCC who developed brain metastasis 16 years after nephrectomy.



### **Case Presentation**

A 54 year-old caucasian female was referred to the neurology department complaining of a 8month history of amnesia. Neurological examination was performed. No sensory or motor deficits were appreciated. She had previously had a right nephrectomy due to RCC 16 years ago. The kidney tumor which was removed in 1998 showed a grade 1 clear cell RCC. The tumor diameter was 4 cm and limited to kidney without lymph node involvement or metastases to distant organs. On magnetic resonance imaging, an intensely enhancing metastatic mass, with some cystic appearing areas in the right temporal lobe compressing the temporal horn of the right lateral ventricle was observed (Fig. 1).

Gross total resection of intracranial tumor was performed. Histologic examination yielded a diagnosis of clear cell RCC (Fig. 2). Histologic examination and immune histochemical profile of the primary renal tumor and metastatic cranial tumor showed identical morphology and immune phenotype. A complete work up, including computed tomography (CT) scans of chest and abdomen, and positron emission tomography (PET) proved to be negative in detecting other tumoral lesion. any Subsequently, she was treated with gamma knife stereotactic radiosurgery. Postoperatively, the patient received interferon- alpha.

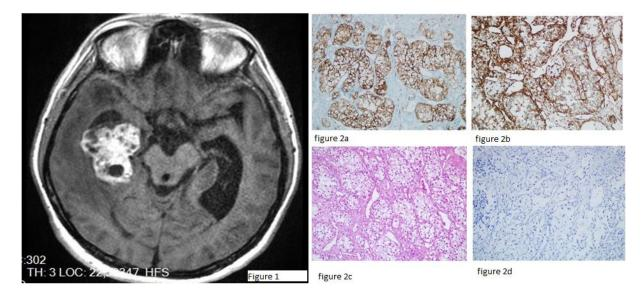

**Figure 1**) Postcontrast T1 weighted image in the axial plane shows an intensely enhancing metastatic mass, with some cystic appearing areas in the right temporal lobe compressing the temporal horn of the right lateral ventricle. Note the slight uncal herniation due to the mass effect and accompanying edema. **2**) Immunohistochemical profile of the metastatic cranial tumor

## **Discussion**

Approximately 30-40% of patients with early stage RCC will develop local or distant recurrence after surgery. Of them only 1.5% to 3.5% have a solitary metastasis (6,7). Surgical resection is appropriate in selected patients with metastatic RCC. The biologic behavior of RCC is unique and different. The late recurrence is one of the specific entity with a rate of 10.5%-21.6% at 15 and 20 years respectively (8). Nakona et al. revealed that two (4.3%) of 43 patients had late recurrence 10 years after nephrectomy (9). McNichols et al. reported that the incidence of late

recurrence was 11% in patients with RCC (3). A retrospective study including 470 patients was reported in 2011. Of the 470 patients who underwent curative surgery without recurrence within 10 years after the initial treatment, 30 (6.4%) had late recurrence. The most common late recurrence sites were lung (n=16), and bone (n=6). Only four patients developed brain metastasis (8).

Data on the risk factors for late recurrence is limited. A retrospective review of 1454 patients reported by Kim SP et al. demonstrated that 4.3% patients developed late recurrence (>5 years). Primary tumor size

Available at www.actaoncologicaturcica.com





(increasing tumor size), stage (pT3-4 versus pT1-2), histologic subtype (clear cell or collecting duct histologic features) were predictive factors associated with late recurrence (5).

A long disease free interval was considered to be a favorable prognostic factor in metastatic RCC (10). The overall survival was affected by the age at initial nephrectomy, not by late recurrence itself. The nephrectomy bed, the lung and the bone were the most common sites of late recurrences. The treatment options for curing late recurrence were surgery, molecular targeting therapies (11,12). Previous studies revealed that patients with brain metastasis of RCC respond well to the surgery and stereotactic radiosurgery. The role of interferon- alpha and tyrosine kinase inhibitors after solitary metastasectomy is Follow-up guidelines unknown. recommended for surveillance of patients with early stage RCC. The risk factors associated

with late recurrence were important. But the predictive factors and clinical course of the late recurrence have not been determined yet. Miyao N et al. suggested that follow up of RCC ≥10 years after nephrectomy. Abdominal tomography or abdominal ultrasonography and pulmonary examination with chest x-ray or tomography should be recommended annually (8). For brain and bone metastases symptoms based follow up is important.

After an initial 5-year postoperative disease free interval the late recurrence rate was reported as 6-20% (8,13). The most recurrences were distant rather than local. Long-term surveillance in RCC could be important for earlier detection of recurrence and provide chance for surgical resection. Future studies and long follow up are needed to identify risk factors for late recurrence in patients with RCC. Our case emphasizes the importance of lifelong follow up after initial diagnosis of RCC.

### References

- Roser F, Rosahl SK, Samii M. Single cerebral metastasis 3 and 19 years after primary renal cell carcinoma: case report and review of the literature. J NeurolNeurosurg Psychiatry. 2002;72:257-8.
- Jubelirer SJ. Late solitary cerebral metastasis from renal cell carcinoma: a case report and review of the literature. W V Med J. 1996;92:26-
- 3. McNichols DW, Segura JW, DeWeerd JH. Renal cell carcinoma: long-term survival and late recurrence. J Urol. 1981;126:17-23.
- Harada Y, Nonomura N, Kondo M, et al. Clinical study of brain metastasis of renal cell carcinoma. Eur Urol. 1999;36:230-5.
- Kim SP, Weight CJ, Leibovich BC, et al. Outcomes and clinicopathologic variables associated with late recurrence after nephrectomy for localized renal cell carcinoma. Urology. 2011;78:1101-6.
- Hollingsworth JM, Miller DC, Daignault S, Hollenbeck BK. Five-year survival after surgical treatment for kidney cancer: a population-based competing risk analysis. Cancer. 2007;109:1763-8.
- 7. Frank I, Blute ML, Cheville JC, et al. A multifactorial postoperative surveillance model

- for patients with surgically treated clear cell renal cell carcinoma. J Urol. 2003;170:2225-32.
- 8. Miyao N, Naito S, Ozono S, et al; Japanese Society of Renal Cancer. Late recurrence of renal cell carcinoma: retrospective and collaborative study of the Japanese Society of Renal Cancer. Urology. 2011;77:379-84.
- 9. Nakano E, Fujioka H, Matsuda M, Osafune M, Takaha M, Sonoda T. Late recurrence of renal cell carcinoma after nephrectomy. Eur Urol. 1984;10:347-9.
- Maldazys JD, deKernion JB. Prognostic factors in metastatic renal carcinoma. J Urol. 1986;136:376-9.
- Motzer RJ, Michaelson MD, Redman BG, et al. Activity of SU11248, a multitargeted inhibitor of vascular endothelial growth factor receptor and platelet-derived growth factor receptor, in patients with metastatic renal cell carcinoma. Motzer RJ, J ClinOncol. 2006;24:16-24
- Escudier B, Eisen T, Stadler WM, et al; TARGET Study Group. Sorafenib in advanced clear-cell renal-cell carcinoma.NEngl J Med. 2007;356:125-34
- Adamy A, Chong KT, Chade D, et al. Clinical characteristics and outcomes of patients with recurrence 5 years after nephrectomy for localized renal cell carcinoma. J Urol. 2011;185:433-8

