Committee to Develop Guidelines on the Management of Adults With Congenital Heart Disease). Developed in Collaboration With the American Society of Echocardiography, Heart Rhythm Society, International Society for Adult Congenital Heart Disease, Society for Cardiovascular Angiography and Interventions, and Society of Thoracic Surgeons. J Am Coll Cardiol 2008; 52: e143-263. [CrossRef]

Address for Correspondence: Dr. Karolina Kupczynska, Department of Cardiology, Medical University of Lodz Kniaziewicza 1/5, 91-347 Lodz-*Poland* Phone: +48-42-653-99-09 E-mail: karolinakupczynska@poczta.fm Available Online Date: 22.08.2014



©Copyright 2014 by Turkish Society of Cardiology - Available online at www.anakarder.com

# Percutaneous intervention is not always problem-solving in prosthetic paravalvular leakage

Mohammad Hossein Mandegar, Bahieh Moradi\*, Farideh Roshanali\*, Hossein Nazari Hayano\* Department of Cardiothoracic Surgery and \*Echocardiography,

Department of Cardiotnoracic Surgery and "Echocardiography, Day General Hospital; Tehran-*Iran* 

### Introduction

DOI:10.5152/akd.2014.5246

Many studies have shown the long-term durability and gratifying results of the Cooley-Cutter valve (1, 2). Nonetheless, many of the complications cannot be prevented or predicted despite optimal prosthesis function in the individual patient; so careful clinical follow-up are, therefore, essential. We report the case of a well-functioning Cooley-Cutter prosthetic mitral valve (PMV), complicated almost four decades after implantation.

## **Case Report**

A 54-year-old man with history of mitral valve replacement (MVR) was admitted to Department of Cardiothoracic Surgery, Day General Hospital; Tehran, Iran. The MVR was performed with a caged- disk Cooley-cutter valve for severe rheumatic involvement in 1975. He reported no serious complaint until the last few years. The patient had undergone two percutaneous interventions for paravalvular leak (PVL) in the last two years.

At admission, the patient presented with increasing dyspnea with New York Heart Association functional Class III. His evaluation revealed a systolic murmur, mild hemolytic anemia, increased lactate dehydrogenase (LDH) and negative blood cultures. The International Normalized Ratio was within target range.

Transthoracic echocardiography (TTE) illustrated a PMV with increased mean gradient (12 mm Hg), Doppler velocity index (DVI)=0.4, effective orifice area (EOA)=1 cm<sup>2</sup>, severe pulmonary hypertension (systolic pressure=100 mm Hg), left ventricular ejection fraction about 48%, and moderate tricuspid regurgitation. The detailed transesophageal and real-time three-dimensional echocardiography demonstrated two side-by-side Amplatzer ductal occluder devices (Fig. 1) and confirmed significant stenosis (Video 1) and moderate PVL at the posterior segment of the prosthesis and significant annular calcification.

At operation, the PMV was intact without any dysfunction and no abscess or evidence of endocarditis (Fig. 2). The annulus was heavily

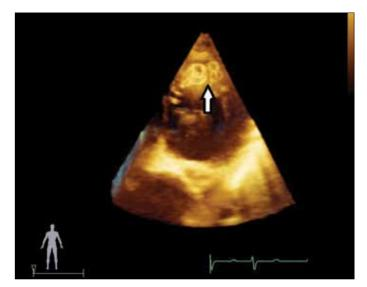

Figure 1. Real-time three-dimensional echocardiography demonstrated two side-by-side Amplatzer ductal occluder devices (white arrow)

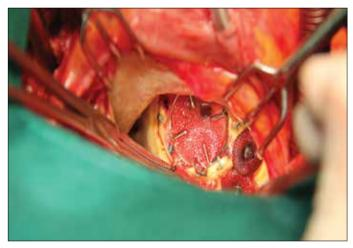

Figure 2. The operational view of mitral prosthesis and two Amplatzer occluder devices

calcified, and the sutures were neither cut nor loosened (Fig. 3A). The valve was replaced with a new mechanical valve and retrieval of the occluder devices was performed (Fig. 3B). The tricuspid valve ring annuloplasty was also performed. On postoperative studying, the PMV had mean gradient of 5 mm Hg, the pressure of the right ventricle decreased to 40 mm Hg and there was no residual PVL. LDH decreased dramatically. The recovery was uneventful, and he was discharged 8 days after surgery.

## Discussion

Most PVLs become apparent in the first half-year after the operation (3, 4), although our patient was complicated with PVL more than 35 years after MVR. The suggested possible causes of late PVLs include long-term degenerative change of the suture site, small tears in the calcified portion, and accumulated stress on the annulus-allowing a small area of detachment and unidentified cured infective process in the remnant valve tissue (4).

The presence of a severely increased gradient cannot be equated with intrinsic prosthesis dysfunction. Hence, a high gradient can be due

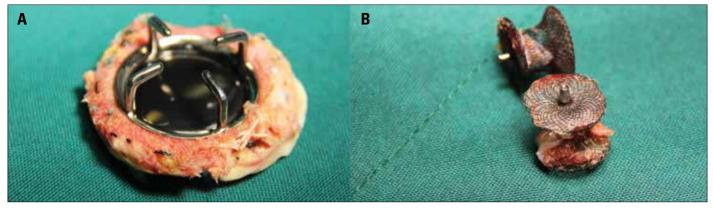

#### Figure 3. A, B. Removed mitral caged-disk (Cooley-cutter) prosthesis (A). Removed Amplatzer occluder devices (B)

to an associated subvalvular obstruction or a high-flow state; such occurrences can be suspected when the DVI is normal (5). Conversely, in this case-the combination of a high valve pressure gradient and a low DVI suggested intrinsic prosthesis dysfunction or prosthesispatient mismatch (PPM); nonetheless, the persistent high transvalvular gradient and high pulmonary pressure before two percutaneous interventions were misinterpreted as PVL. Therefore the best initial treatment could be surgery rather than intervention. Distinction must be made between obstruction resulting from PPM and intrinsic prosthesis dysfunction by calculating the projected indexed EOA of the prosthesis implanted (5). Unfortunately, we could not calculate this index due to unavailable reference values for the old generated patient's prosthesis; consequently, we considered it as obstructive status.

Surgery is regarded as the gold standard of dehiscence repair (6, 7). Recently- percutaneous transcatheter closures of PVLs using a wide array of devices have been reported (6, 8). Such techniques are less invasive and can be employed in most high-risk patients instead of performing repeat surgery (6, 7). The failures of percutaneous procedure in previous studies were mainly attributed either to deployment failure, to the presence of a persistent leak or both (5, 9).

In our case, the pathological fibrous tissue between the sewing cuff and the annulus could conceivably have induced the weakening of the suture sites and produced the PVL. If the PVL is small and the surrounding tissue is clear, direct suture closure or device closure may be possible. If the leak is large or degenerative calcified tissue is present specifically in old generated prosthetic valves, the effective treatment is valve replacement.

## Conclusion

Redo replacement of PMV is the accepted method of care in most complicated prosthesis with PVLs. The device closure of PVLs should be limited to high risk patients and be performed only in the absence of other complications like infective endocarditis, valvular degeneration, and calcification.

Video 1. The transesophageal echocardiography demonstrated two side-by-side devices and confirmed significant stenosis

## References

1. Schoen FJ, Titus JL, Lawrie GM. Durability of pyrolytic carbon-containing heart valve prostheses. J Biomed Mater Res 1982; 16: 559-70. [CrossRef]

- Sandiford M, Cooley DA. A new mitral valve prosthesis (Cooley-Cutter). Experiences on 241 cases of valvular replacement (author's transl). G Ital Cardiol 1976; 6: 43-54.
- Antończyk K, Paluszkiewicz L, Koertke H, Gummert J. Paraprosthetic leak closure 28 years after mitral caged-ball Starr-Edwards implantation. Interact Cardiovasc Thorac Surg 2013; 17: 428-30. [CrossRef]
- Genoni M, Franzen D, Vogt P, Seifert B, Jenni R, Künzli A, et al. Paravalvular leakage after mitral valve replacement: improved long-term survival with aggressive surgery? Eur J Cardiothorac Surg 2000; 17: 14-9. [CrossRef]
- Pibarot P, Dumesnil JG. Prosthetic heart valves; selection of the optimal prosthesis and long-term management. Circulation 2009; 119: 1034-48. [CrossRef]
- Grabowski M, Heretyk H, Demkow M, Hryniewiecki T. Percutaneous closure of prosthetic paravalvular leaks. Rev Cardiovasc Med 2012; 13: e169-75.
- Kennedy JL, Mery CM, Kern JA, Bergin JD. Mitral stenosis caused by an amplatzer occluder device used to treat a paravalvular leak. Ann Thorac Surg 2012; 93: 2058-60. [CrossRef]
- 8. Kim MS, Casserly IP, Garcia JA, Klein AJ, Salcedo EE, Carroll JD. Percutaneous transcatheter closure of prosthetic mitral paravalvular leaks: are we there yet? JACC Cardiovasc Interv 2009; 2: 81-90. [CrossRef]
- Mookadam F, Raslan SF, Jiamsripong P, Jalal U, Murad MH. Percutaneous closure of mitral paravalvular leaks: a systematic review and meta-analysis. J Heart Valve Dis 2012; 21: 208-17.

Address for Correspondence: Dr. Bahieh Moradi, MD, Day General Hospital, ValiAsr Ave., Abbaspour St., Tehran-*Iran* Phone: +98 912-3006601 Fax: +98 21 - 66005214 E-mail: faraviolet@yahoo.com Available Online Date: 22.08.2014



©Copyright 2014 by Turkish Society of Cardiology - Available online at www.anakarder.com D0I:10.5152/akd.2014.5509

## Hereditary thrombophilia (factor V R2-mutation) as a contributing factor in premature myocardial infarction associated with pregnancy

Meral Kayıkçıoğlu, Oğuz Yavuzgil, Zuhal Eroğlu\*, Hüseyin Onay\*\*, Mete Ergenoğlu\*\*\*, Levent Can

Departments of Cardiology, \*Medical Biology, \*\*Medical Genetics, \*\*\*Obstetrics and Gynecology, Faculty of Medicine, Ege University; İzmir-*Turkey*