## Left ventricular myxoma: Hard to see, hard to hunt

This study presents the case of a 60-year-old woman with diplopia of embolic origin. On transthoracic echocardiography, she was diagnosed with a mobile pedunculated mass protruding in the left ventricular outflow tract (Fig. 1a). Parasternal long axis view revealed an intracardiac mass anchored in the postero-inferior interventricular septum close to the mitral tendinous cords without interference of aortic or mitral valve functionality (Fig. 1b). Cardiac tomography confirmed this diagnosis. The in-

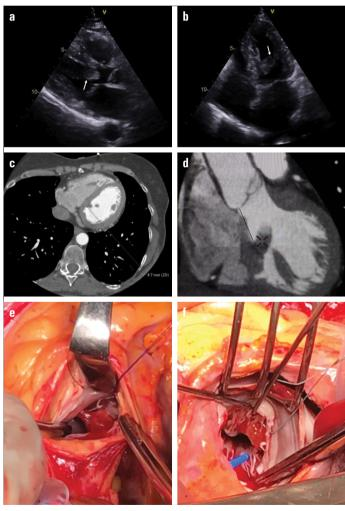

Figure 1. (a) Paraesternal long axis view: intracardiac mass anchored in postero-inferior interventricular septum, close to mitral tendinous cords (white arrow). (b) ETT: a mobile pedunculated mass protruding in left ventricular outflow tract (white arrow). (c, d) TAC: mass measured 20x9x10 mm attached by an 8.7 mm pedicle to the interventricular septum with a distance from aortic annulus to tumoral pedicle (4 cm). (e) Transverse aortotomy: mobile mass and revealed as inadequate access to ressection. (f) Left atrial transeptal approach: pedunculated mass close to mitral subvalvular apparatus

tracardiac mass was located in the left ventricle, anchoring in the posterior part of the interventricular septum. The mass measured 20x9x10 mm (longitudinal, transverse and craniocaudal diameters, respectively) attached by an 8.7 mm pedicle (Fig. 1c and 1d). Cardiac surgery under cardiopulmonary by-pass was performed. Complete excision required a combined approach using aortotomy and transseptal left atriotomy. Initial transverse aortotomy revealed an inadequate access, given that it was difficult to achieve complete excision and safe the surgical resection margin because of the long distance from the aortic annulus to tumoral pedicle (4 cm) (Fig. 1e). Left atrial transseptal approach revealed a pedunculated mass close to the mitral subvalvular apparatus, as seen in the intraoperative image (Fig. 1f). The tumor was completely resected. Diagnosis of left ventricular myxoma was confirmed during intraoperative examination and subsequently by histological analysis. Postoperative course was uneventful. Surgical treatment of left ventricular septal myxomas through combined atrial and aortic approach is infrequent. Distance mayor than 3 cm between aortic annulus or proximity and the mitral subvalvular apparatus may complicate surgical removal from an empty left ventricle.

Bárbara Segura\*,
 Gregorio Laguna\*,
 Kenia Álvarez\*\*,
 Gemma Pastor\*\*,
 Yolanda Carrascal\*
 Departments of \*Cardiovascular Surgery, and \*\*Cardiology,
 Hospital Clínico Universitario de Valladolid;
 Valladolid-Spain

Address for Correspondence: Bárbara Segura, MD,
Department of Cardiovascular Surgery,
Hospital Clínico Universitario de Valladolid;
Avenida Ramón Y Cajal Nº3 47003
Valladolid-Spain
Phone: 00349 8342 0000 Ext. 86377
E-mail: barbaraseg@hotmail.com
@Copyright 2019 by Turkish Society of Cardiology - Available online at www.anatoljcardiol.com
DOI:10.14744/AnatolJCardiol.2019.78068

## Cardiac metastasis mimicking acute STelevation myocardial infarction

A 71-year-old male patient was admitted to our hospital to be operated for humeral metastasis of a left lung non-small-cell carcinoma including squamous cell carcinoma and adenocarcinoma parts. Routine pre-operative electrocardiography (ECG) revealed an abnormal pattern with marked ST-segment elevation in leads II-III-AVF (Fig. 1, Panel A). However, the patient had not suffered from any symptoms such as chest pain or dyspnea. Chest radiography showed a left hilar mass (Fig. 1, Panel B). First, cardiac enhanced computed tomography was performed. Coronary arteries had not been exposed to compression, and they exhibited no significant lesion that could lead to the above mentioned ECG