Percutaneous effective closure of severe aortic prosthetic paravalvular leak using Amplatzer duct occluder device with the guidance of 3D TEE

Üç boyutlu TEE eşliğinde Amplatzer duct occluder kullanılarak şiddetli prostetik aortik paravalvüler leak'in perkütan yolla kapatılması

Introduction

Aortic paravalvular leaks are well-known complications of prosthetic valve replacement. They are asymptomatic and small, but sometimes may cause symptoms due to severe regurgitation or hemolysis. Medical therapy is limited, while operation causes significant mortality. Percutaneous transcatheter closure techniques, potentially offer symptomatic relief. We describe the use of an Amplatzer duct occluder device with the guidance of 3- dimensional transesophageal echocardiography (3DTEE) in a patient with severe aortic prosthetic paravalvular leak resulting in effective closure.

Case Report

A 33-year-old man applied to hospital with shortness of breath. He had previous history of aortic valve replacement due to severe aortic stenosis. We detected diastolic murmur along left sternal border on physical examination. According to blood test results, he had anemia (Hemoglobin 10.9 g/dl) and elevated bilirubin levels. Transthoracic echo-cardiography revealed an increased left ventricular wall thickness (interventricular septum diastolic thickness 13 mm) and normally functioning left ventricle (ejection fraction 58%, diastolic internal diameter 48 mm). However, there was a moderate degree leak related to prosthetic aortic valve, and hence, we decided to perform TEE (Fig. 1). A Philips I33 machine (Andover, USA) equipped with X7-3 probe was used for this purpose, which revealed a posteriorly located moderate to severe aortic paravalvular leak. We measured paravalvular defect diameter as 5 mm by activating 3D zoom and viewing resulting image with grid lines (Fig. 2, 3,

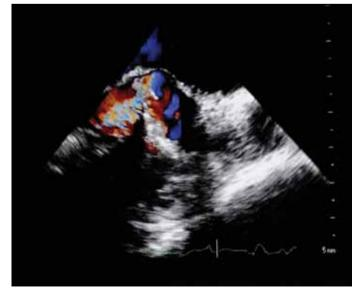

Figure 1. Two-dimensional transesophageal echocardiogram shows the paravalvular leaks

Video 1. See corresponding video/movie images at www.anakarder. com). We tried to explain possible treatment options to the patient. He opted for percutaneous closure. The procedure was undertaken under general anesthesia. An 8 Fr sheath was placed in the right femoral artery, and then the patient was anticoagulated with heparin. A 0.0035 inch wire was placed across the defect into the left ventricle under 3D TEE guidance. Then, the delivery sheath was advanced over the wire and the Amplatzer duct occluder was positioned again with 3D TEE guidance (Fig. 4, Video 2, 3. See corresponding video/movie images at www. anakarder.com). We noticed an immediate decrease in paravalvular leak severity from moderate-severe to mild degree. We also confirmed the absence of any impingement on prosthetic aortic valve prior to release. At the 2- month follow-up, he was free of symptoms and TEE showed occluder in a good position with mild degree residual leakage.

Discussion

Aortic paravalvular leaks are generally due to inadequate apposition between sewing ring and native aortic valve (1). It develops more commonly in patients with heavy annular calcification and localized infections (2, 3). Although majority of paravalvular leaks (PVL) are asymptomatic, clinically significant paravalvular leaks may develop in up to 5% of patients with prosthetic valves (1) which may cause progressive left ventricular dilatation, congestive heart failure and hemolysis. Surgical reoperation is usually required in such a patient but higher operative mortality and morbidity should also be expected (4). As an alternative, experience related to percutaneous closure of paravalvular leaks has

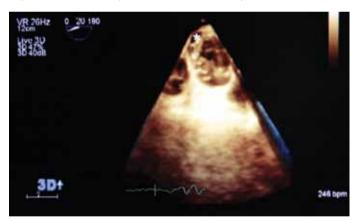

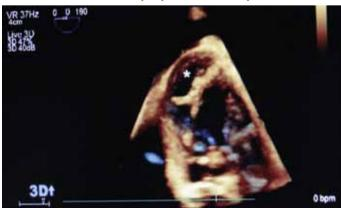

Figure 2. Three-dimensional transesophageal echocardiogram image at the level of short-axis view aortic perspective shows the paravalvular defect

Figure 3. Three-dimensional transesophageal echocardiogram image in zoom modality at the level of short-axis view aortic perspective shows the paravalvular defect

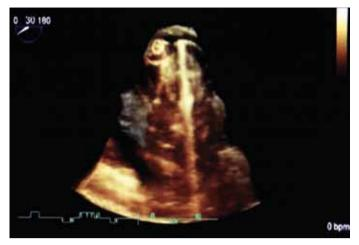

Figure 4. Three-dimensional transesophageal echocardiogram shows closure of paravalvular defect with use of the Amplatzer duct occluder

been increased relatively rapidly over for last two decades (5, 6). Variety of devices actually developed for other indications have been used for PVL percutaneous closure. Therefore, mismatch between defect and occluder shapes may cause persistence of residual leaks. This limitation may be overcome by three-dimensional evaluation of the defect by 3D TEE as in our case. Meticulous care should be given to proper delineation of the defect size and shape in every case; therefore, most appropriate device can be selected with resulting best-fitting device deployment. In this respect, 3D TEE provides invaluable information about both defect properties and successful device deployment

Conclusion

With the increasing numbers of aortic valve replacements, need for PVL intervention will increase. Percutaneous PVL closure should be considered in patients who are deemed to be poor surgical candidates. Real-time 3D TEE is an important modality for diagnosing paravalvular leaks and with the use of this technique procedure results will improve.

Yalçın Gökoğlan, Sait Demirkol, İbrahim Halil Kurt¹, Oben Baysan, Serdar Fırtına, Barış Bugan, Hürkan Kurşaklıoğlu

Clinic of Cardiology, Gülhane Military Medical Academy, Ankara ¹Clinic of Cardiology, Adana Numune Education and Research Hospital, Adana-*Turkey*

References

- Phillips SA, Thompson A, Abu-Halimah A, Crenshaw MH, Zhao DX, Pretorius M. Percutaneous closure of aortic prosthetic paravalvular regurgitation with two Amplatzer septal occluders. Anesth Analg 2009; 108: 437-8. [CrossRef]
- Hein R, Wunderlich N, Robertson G, Wilson N, Sievert H. Catheter closure of paravalvular leak. EuroIntervention 2006; 2: 318-25.
- Hourihan M, Perry SB, Mandell VS, Keane JF, Rome JJ, Bittl JA, et al. Transcatheter umbrella closure of valvular and paravalvular leaks. J Am Coll Cardiol 1992; 20: 1371-7. [CrossRef]
- Miller DL, Morris JJ, Schaff HV, Mullany CJ, Nishimura RA, Orszulak TA. Reoperation for aortic valve periprosthetic leakage: identification of patients at risk and results of operation. J Heart Valve Dis 1995; 4: 160-5.
- Webb JG, Pate GE, Munt BI. Percutaneous closure of an aortic prosthetic paravalvular leak with an Amplatzer duct occluder. Catheter Cardiovasc Interv 2005; 65: 69-72. [CrossRef]
- Pate GE, Thompson CR, Munt BI, Webb JG. Techniques for percutaneous closure of prosthetic paravalvular leaks. Catheter Cardiovasc Interv 2006; 67: 158-66. [CrossRef]

Address for Correspondence/Yazışma Adresi: Dr. İbrahim Halil Kurt, Adana Numune Eğitim ve Araştırma Hastanesi, Kardiyoloji Kliniği, 01330, Adana-*Türkiye* Phone: +90 322 234 99 34 Fax: +90 322 459 51 63 E-mail: ibrahimhalilkurt@gmail.com Available Online Date/Çevrimiçi Yayın Tarihi: 07.02.2012

© Telif Hakkı 2012 AVES Yayıncılık Ltd. Şti. - Makale metnine www.anakarder.com web savfasından ulasılabilir.

©Copyright 2012 by AVES Yayıncılık Ltd. - Available on-line at www.anakarder.com doi:10.5152/akd.2012.046

Acute myocardial infarction associated with Captagon use

Kaptagon kullanımı ile ilişkili akut miyokart enfarktüsü

Introduction

Although acute myocardial infarction (AMI) is usually a disease of older ages, it may be seen in younger ages. In young cases of AMI nonatherosclerotic coronary artery disease (CAD), thrombophilia, illicit drug abuse, premature atherosclerosis must be considered. Illicit drug abuse such as amphetamines and cocaine has been widely recognized as a causative agent in AMI. Abuse of fenethylline as the brand Captagon may also cause AMI. Today, most of the counterfeit Captagon tablets do not contain fenethylline, but combination of substances that mimic the effects of the original molecule.

This report describes a young male who presented with an acute anterior MI after taking a tablet of Captagon and discuss cardiovascular effects of amphetamines and substances that mimic the effects of the amphetamines.

Case Report

A 21-year-old male was admitted to the emergency department of local State Hospital with chest pain. He collapsed during initial examination, and cardiac monitorization showed ventricular fibrillation, and immediate, successful defibrillation was carried out. An electrocardiogram (ECG) showed (Fig. 1) widespread ST segment elevation in anterolateral leads with reciprocal changes in inferior leads confirming AMI. He was given 300 mg acetyl salicylic acid, oxygen, unfractionated heparin bolus (5000 units) and an infusion of heparin was initiated. Then, he was transferred to our center for an emergency Percutaneous Coronary Intervention (PCI). On admission, he was confused with having strange behaviors and acting aggressively. Information about the patient's past medical history was taken from his relatives and revealed no any cardiovascular risk factors except smoking. On physical examination, his blood pressure was 115/70 mmHg, heart rate was 90 beats per minute. Cardiac and respiratory examinations were unremarkable. There were some old self-mutilation scars on his arms and chest wall. A repeated ECG showed normalization of the ST segment changes in anterolateral leads. To evaluate changes in his thinking and behavior, a neurological consultation and cranial computed tomography (CT) scan was performed. Neurological consultation revealed no objective evidence of any disease, and cranial CT was normal. A primary PCI was deferred, so he was agitated and had normalization of ST changes on ECG (Fig. 2).