E-page Original Images *E-19*

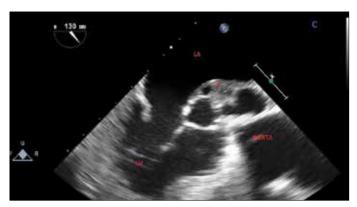

Figure 3. Long-axis view on transesophageal echocardiography (130 degree). Asteriks showed a cystic mass adjacent to the aortic valve in the left atrium

Asteriks - showed multilobuled cystic structure; LA - left atrium; LV - left ventricle

Zeki Yüksel Günaydın, Yusuf Emre Gürel¹, Ahmet Kaya Department of Cardiology, Faculty of Medicine, Ordu University; Ordu-*Turkey*

¹Department of Cardiology, Ordu State Hospital; Ordu-*Turkey*

Video 1. Apical 5 view on two-dimensional (2-D) transthoracic echocardiography and midesophageal short axis view on transesophageal echocardiography (40 degree)

Video 2. Midesophageal long-axis view (130 degree) on 2-D transesophageal echocardiography demonstrated a multilobuled cystic structure with the communication between aorta and left ventricle Video 3. Midesophageal long-axis view (126 degree) color Doppler on 2-D transesophageal echocardiography demonstrated clear systolic jet directed from left ventricle to aorta

Address for Correspondence: Dr. Zeki Yüksel Günaydın,

Ordu Üniversitesi Tıp Fakültesi, Kardiyoloji Anabilim Dalı, 52100, Ordu-Türkiye

Phone: +90 452 223 52 52 Fax: +90 452 223 50 78 E-mail: doktorzeki28@gmail.com Available Online Date: 22.08.2014

@Copyright 2014 by Turkish Society of Cardiology - Available online at www.anakarder.com

DOI:10.5152/akd.2014.5678

Demonstration of coronary artery fistula between the left circumflex coronary artery and right ventricule using echocardiography and multidetector CT

Coronary artery fistula (CAF) consists of a communication between a coronary artery and a cardiac chamber or pulmonary vessel. The incidence of CAF from the left circumflex coronary artery (LCX) is extremely rare.

A 24-year-old female patient admitted to our institution for evaluation of heart murmur etiology. She reported no chest pain or other symptoms. In the parasternal short-axis view at great arteries level, the left main coronary artery and the left circumflex artery was showed dilated by Transthoracic echocardiography (Fig. 1). In the parasternal short-axis view at ventricular level, Doppler echocardiography

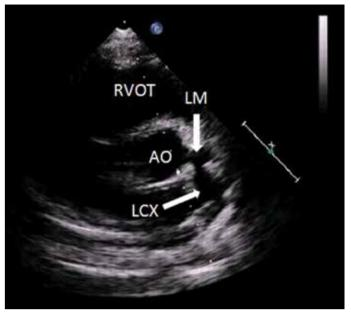

Figure 1. In the parasternal short-axis view at great arteries level transthoracic two-dimensional echocardiography shows the left main coronary artery (LM) and left circumflex artery (LCX) dilated

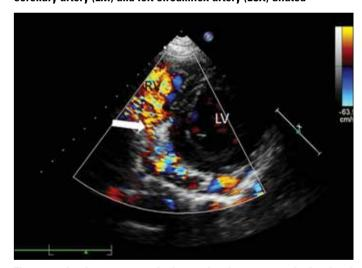

Figure 2. In the parasternal short-axis view at ventricular level Doppler echocardiography shows abnormal mosaic vascular structure flowing via the left atrioventricular groove toward inflow of right ventricle (RV) near tricuspid valve (white arrow)

raphy showed abnormal mosaic vascular structure flowing via the left atrioventricular groove toward inflow of RV near tricuspid valve (Fig. 2). Continuous-wave Doppler echocardiography revealed a high-speed continuous jet with a peak velocity of 476 cm/s at the drainage site, equivalent to a peak pressure gradient of 91 mm Hg (Fig. 3). The abnormal mosaic vascular structure was considered as the tortuous dilated circumflex artery located in the left atrioventricular groove between the left atrium and left ventricle. Coronary computed tomograph angiography showed that segments of the left main coronary artery and LCX was dilated, and LCX was very large and tortuous, traveling in the left atrioventricular groove between the left atrium and left ventricle by three-dimensional computed tomographic vol-

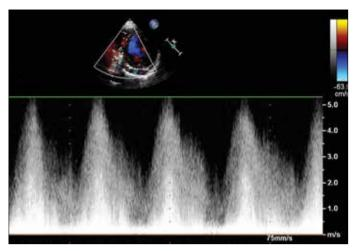

Figure 3. Continuous-wave Doppler echocardiography revealed blood flow spectrum of high-speed continuous at the drainage site

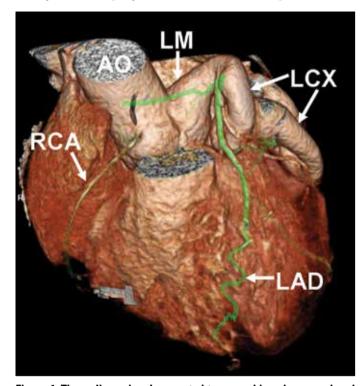

Figure 4. Three-dimensional computed tomographic volume-rendered reformation shows origin of the left main coronary artery (LM) and right coronary artery (RCA) from the aortic sinuses. And it shows a large and tortuous left circumflex coronary artery (LCX), dilated segments of the left main coronary artery (LM) in comparison with the left anterior descending artery (LAD)

ume-rendered reformation (Fig. 4, 5), and contrast material passed from LCX into the right ventricular cavity via a fistula (Fig. 6). The large, hemodynamically significant fistulas should be closed electively at the time of diagnosis. The patient received surgical repair successfully.

Yanguang Shen, Rongjuan Li*, Zhanming Fan, Nan Zhang Departments of Radiology and *Ultrasound, Beijing Anzhen Hospital, Capital Medical University; Beijing-*China*

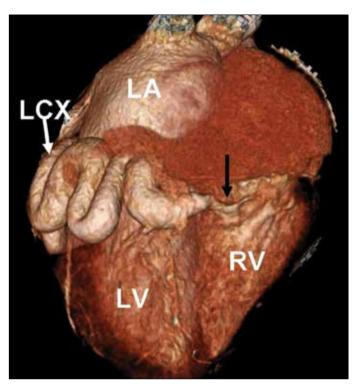

Figure 5. Three-dimensional computed tomographic volume-rendered reformation shows the markedly tortuous and dilated left circumflex coronary artery (LCX, white arrow) traveling in the left atrioventricular groove between the left atrium (LA) and left ventricle (LV). And the coronary artery fistula (CAF, black arrow) is draining into the right ventricle (RV)

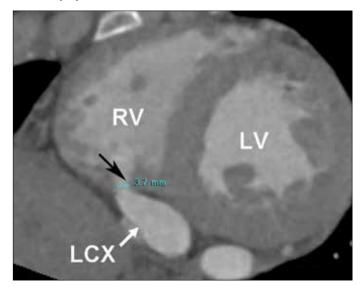

Figure 6. Multi-detector computed tomography demonstrates coronary artery fistula (CAF, black arrow) originating from the dilated left circumflex coronary artery (LCX) to the right ventricle (RV)

Address for Correspondence: Dr. Zhanming Fan, MD, Chaoyang Anzhen Road No.2, Beijing, 100029-*China*

Phone: 8618801328225 E-mail: 302643187@qq.com Available Online Date: 22.08.2014

© Copyright 2014 by Turkish Society of Cardiology - Available online at www.anakarder.com DOI:10.5152/akd.2014.5667