# Balloon test occlusion, device selection, and extracorporeal membrane oxygenation in the transcatheter closure of coronary artery fistula

To the Editor,

We read with a great interest the paper by Zoghi et al. (1) entitled "Coil embolization of iatrogenic coronary-pulmonary arterial fistula after heart transplantation" published in the July issue of the Anatol J Cardiol 2015; 15: 587-8. They presented a successful transcatheter coil embolization of iatrogenic coronary-pulmonary fistula after heart transplantation in a 20-year-old male. We congratulate the authors for the successful intervention and clinical management of the case. However, we have a few technical comments.

Our major concern is that immediately after release of the coil in the coronary artery, some residual flow is expected, which might potentially mask the evaluation of blood flow in the small right coronary artery efferents regard with ischemia. Therefore, we think that the transient balloon test occlusion of the fistula before releasing the device should be performed in such cases (2).

The Amplatzer vascular plug (St. Jude Medical, Austin, TX) device as user-friendly and is attached to a flexible delivery cable that allows us to deliver the device through a smaller delivery catheter. In addition, a single plug is usually enough for the closure of the fistula, and this makes the vascular plug advantageous compared with multiple coil usage, which may result in increased fluoroscopy time, more contrast volume, and higher embolization risk because of high flow in arterial vessels (3, 4).

Recently, the use of extracorporeal membrane oxygenation (ECMO) in elective high-risk complex percutaneous coronary intervention has been reported as an alternative method for hemodynamic support (5). In our opinion, it would be more helpful to be prepared for ECMO in heart-transplanted patients with a low systolic ejection fraction and requiring pacemaker support, as in the patient presented by Zoghi et al. (1).

### Mustafa Gülgün, Muzaffer Kürşat Fidancı, Alparslan Fatih Genç Pediatric Cardiology, Gülhane Military Medical Academy, Ankara-*Turkey*

### References

- Zoghi M, Çınar C, Kurşun M, Nalbantgil S. Coil embolization of iatrogenic coronary-pulmonary arterial fistula after heart transplantation. Anatol J Cardiol 2015; 15: 587-8. [CrossRef]
- Armsby LR, Keane JF, Sherwood MC, Forbess JM, Perry SB, Lock JE. Management of coronary artery fistulae. Patient selection and results of transcatheter closure. J Am Coll Cardiol 2002; 39: 1026-32. [CrossRef]
- Hill SL, Hijazi ZM, Hellenbrand WE, Cheatham JP. Evaluation of the AMPLATZER vascular plug for embolization of peripheral vascular malformations associated with congenital heart disease. Catheter Cardiovasc Interv 2006; 67: 113-9. [CrossRef]
- Wiegand G, Sieverding L, Bocksch W, Hofbeck M. Transcatheter closure of abnormal vessels and arteriovenous fistulas with the Amplatzer vascular plug 4 in patients with congenital heart disease. Pediatr Cardiol 2013; 34: 1668-73. [CrossRef]
- Tomasello SD, Boukhris M, Ganyukov V, Galassi AR, Shukevich D, Haes B, et al. Outcome of extracorporeal membrane oxygenation support for complex high-risk elective percutaneous coronary interventions: A singlecenter experience. Heart Lung 2015; 44: 309-13. [CrossRef]

Address for Correspondence: Dr. Mustafa Gülgün

Gülhane Askeri Tıp Akademisi, Pediyatrik Kardiyoloji Bölümü, 06010 Etlik, Ankara-*Türkiye* Phone: +90 312 304 18 92



E-mail: mustafagulgun@yahoo.com, mgulgun@gata.edu.tr

©Copyright 2015 by Turkish Society of Cardiology - Available online at www.anatoljcardiol.com DOI:10.5152/Anatol.J Cardiol.2015.6735

## **Author's Reply**

To the Editor,

We would like to thank the authors for their interest in our paper and their comments regarding our case report entitled "Coil embolization of iatrogenic coronary-pulmonary arterial fistula after heart transplantation" published in Anatol J Cardiol 2015; 15: 587-8 (1).

The selection of the technique and devices depends on anatomic features and the characteristics of coronary artery fistulas (CAF) such as multiple fistula drainage sites and vessel tortuosity (2). As the authors mentioned, the balloon test occlusion might be performed in selected patients with a small right coronary artery (RCA) (3). However, RCA in our case was > 2 mm in size.

Amplatzer vascular plugs are ideally recommended in extra-cardiac medium to large vessels with high flow and also in closing intracardiac defects including CAF in an off-label fashion (4). Despite the advantages of being safe and cost-effective, the Amplatzer vascular plug was not used in our case on the basis of these reasons. Additionally, one of the indications for the preference of graft stents is coronary fistula sealing following coil embolization, as seen in our case (5).

Hemodynamic extracorporeal membrane oxygenation (ECMO) support is recommended in patients with low systolic ejection fraction undergoing high-risk cardiovascular surgery. However, our patient had normal left and right systolic ejection fractions and underwent low-risk percutaneous cardiovascular intervention. This is the reason why the ECMO support was not used in our patient (6).

## Mustafa Kurşun Departments of Cardiology, Faculty of Medicine, Ege University; İzmir-*Turkey*

### References

- Zoghi M, Çınar C, Kurşun M, Nalbantgil S. Coil embolization of iatrogenic coronary-pulmonary arterial fistula after heart transplantation. Anatol J Cardiol 2015; 15: 587-8. [CrossRef]
- Butera G. Coronary artery fistulas: how to manage them. Catheter Cardiovasc Interv 2008; 71: 577. [CrossRef]
- Armsby LR, Keane JF, Sherwood MC, Forbess JM, Perry SB, Lock JE. Management of coronary artery fistulae. Patient selection and results of transcatheter closure. J Am Coll Cardiol 2002; 39: 1026-32. [CrossRef]
- 4. Ramakrishnan S. Vascular plugs A key companion to interventionists 'Just Plug it'. Indian Heart J 2015; 67: 399-405. [CrossRef]
- Hamid T, Murphy G, Mahadevan VS. Treatment of multiple residual complex coronary to right ventricular fistulae with covered stents following previous coil embolization. Exp Clin Cardiol 2012; 17: 146-7.
- Rihal CS, Naidu SS, Givertz MM, Szeto WY, Burke JA, Kapur NK, et al; Society for Cardiovascular Angiography and Interventions (SCAI); Heart Failure Society of America (HFSA); Society for Thoracic Surgeons (STS); American Heart Association (AHA); American College of Cardiology (ACC). 2015 SCAI/ACC/HFSA/STS Clinical Expert Consensus

1035 Letters to the Editor Anatol J Cardiol 2015; 15: 1034-7

Statement on the Use of Percutaneous Mechanical Circulatory Support Devices in Cardiovascular Care (Endorsed by the American Heart Association, the Cardiological Society of India, and Sociedad Latino Americana de Cardiologia Intervencion; Affirmation of Value by the Canadian Association of Interventional Cardiology-Association Canadienne de Cardiologie d'intervention). J Card Fail 2015; 21: 499-518. [CrossRef]

Address for Correspondence: Dr. Mustafa Kursun

Tepecik Eğitim ve Araştırma Hastanesi, Yenişehir, Gaziler Cad. No: 468, Konak, İzmir-Türkiye

Phone: +90 232 433 06 08

E-mail:mustafakursun35@gmail.com

## Duration after coronary artery bypass graft surgery and saphenous vein graft disease

To the Editor,

We read the article with great interest by Kundi et al. (1), which was recently published online in Anatol J Cardiol 2015 May 5. The authors reported that the platelet-to-lymphocyte ratio (PLR) was found to be an independent predictor of saphenous vein graft disease (SVGD) in patients with stable angina pectoris. Kundi et al. (1) identified the significance of PLR in patients with stable angina after coronary artery bypass graft (CABG) surgery. This study has some major limitations, and the authors mention this situation in the text. However, there are no data about some other important predictors of SVGD. Because of some major flaws in the design of the study, we would like to provide a critique on the findings of the present article.

It is well known that SVGD is not uncommon and increases with time (2). In the present study by Kundi et al. (1), there are no data about the time of performing CABG surgery. Time is one of the most important predictors of SVGD after CABG surgery. The incidence of SVGD is approximately less than 20% one year after CABG surgery (2, 3). However, after ten years of CABG surgery, only approximately half of the saphenous vein grafts are patent, and only a small proportion of patients are free from angiographic arteriosclerotic lesions (4, 5). In this sense, longer time after CABG surgery may be the reason of SVGD independently. Hence, to divide the study population as SVGD positive or negative and to indicate PLR as a predictor of SVGD, the duration after CABG surgery should be taken into consideration. The authors should state the duration after CABG surgery for each group and include it in the statistical analysis.

In conclusion, PLR may play a role in saphenous vein graft failure. However, SVGD increases with time. To define a new predictor for SVGD, the duration after CABG surgery should be taken into consideration.

Mehmet Eyüboğlu, İlhan Koyuncu<sup>1</sup>

Department of Cardiology, Special İzmir Avrupa Medicine Center; İzmir-*Turkey* 

<sup>1</sup>Department of Cardiology, Usak State Hospital; Usak-Turkey

## References

Kundi H, Balun A, Çiçekçioğlu H, Çetin M, Kızıltunç E, Çetin ZG, et al. Association between platelet-to-lymphocyte ratio and saphenous vein graft disease in patients with stable angina pectoris. Anatol J Cardiol 2015 May 5. Epub of ahead of print.

Fitzgibbon GM, Kafka HP, Leach AJ, Keon WJ, Hooper GD, Burton JR. Coronary bypass graft fate and patient outcome: angiographic follow-up of 5,065 grafts related to survival and reoperation in 1,388 patients during 25 years. J Am Coll Cardiol 1996; 28: 616-26. [CrossRef]

- Sabik JF III, Lytle BW, Blackstone EH, Houghtaling PL, Cosgrove DM. Comparison of saphenous vein and internal thoracic artery graft patency by coronary system. Ann Thorac Surg 2005; 79: 544-51. [CrossRef]
- Bourassa MG, Fisher LD, Campeau L, Gillespie MJ, McConney M, Lesperance J. Long-term fate of bypass grafts: the coronary artery surgery study (CASS) and Montreal heart institute experiences. Circulation 1985; 72: V71-8.
- Campeau L, Lesperance J, Hermann J, Corbara F, Grondin CM, Bourassa MG. Loss of the improvement of angina between 1 and 7 years after aortocoronary bypass surgery: correlations with changes in vein grafts and in coronary arteries. Circulation 1979; 60: 1-5. [CrossRef]

Address for Correspondence: Dr. Mehmet Eyüboğlu

Özel İzmir Avrupa Tıp Merkezi, Kardiyoloji Kliniği, Karabağlar

35170, İzmir-Türkiye Phone: +90 232 207 19 99 E-mail: mhmtybgl@gmail.com

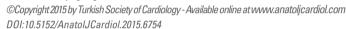



## Author's Reply

To the Editor.

We appreciate the comments of the authors on our article entitled as "Association between platelet-to-lymphocyte ratio and saphenous vein graft disease in patients with stable angina pectoris" published in Anatol J Cardiol 2015 May 5 (1).

The causes of saphenous vein graft failure differ according to the time period after surgery. Thrombosis is the dominant factor in graft failure in the first month after coronary artery bypass graft (CABG). intimal hyperplasia between 1 and 12 months, and atherosclerosis is the main pathogenic insult to venous graft failure 12 months after surgery (2). Therefore, as we mentioned in the discussion section of our paper, we included patients who had CABG surgery >1 year ago to minimize graft failure factors related to the surgery itself.

We believe that further prospective studies would better clarify the correlation of the platelet-to-lymphocyte ratio with the duration between CABG surgery and saphenous vein graft disease.

#### Harun Kundi

Department of Cardiology, Ankara Numune Education and Research Hospital; Ankara-Turkey

### References

- Kundi H, Balun A, Çiçekçioğlu H, Çetin M, Kızıltunç E, Çetin ZG, et al. Association between platelet to lymphocyte ratio and saphenous vein graft disease in patients with stable angina pectoris. Anatol J Cardiol 2015 May 5. Epub of ahead of print.
- Parang P, Arora R. Coronary vein graft disease: pathogenesis and prevention. Can J Cardiol 2009; 25: e57-e62. [CrossRef]

Address for Correspondence: Dr. Harun Kundi

Ankara Numune Eğitim ve Araştırma Hastanesi,

Kardiyoloji Kliniği; Ankara-Türkiye

Phone: +90 312 508 40 00 E-mail: harunkundi@hotmail.com