surgical approach combining antibiotic therapy with transvenous removal. J Chemother 2006; 18: 157-63.

- Victor F, De Place C, Camus C, Le Breton H, Leclercq C, Pavin D, et al. Pacemaker lead infection, echocardiographic features, management, and outcome. Heart 1999; 81: 82-7.
- Kouvosis N, Lazaros AG, Christoforatou EG, Deftereos S, Petropoulou-Milona D, Lelekis M, et al. Acremonium Species pacemaker site infection. Hellenic J Cardiol 2003; 44: 83-7.
- Chamis AL, Peterson GE, Cabell CH, Corey GR, Sorrentino RA, Greenfield RA et al. Staphylococcus aureus bacteremia in patients with permanent pacemakers or implantable cardioverter-defibrillators. Circulation 2001; 104: 1029-33.
- Cacoub P, Leprince P, Nataf P, Hausfater P, Dorent R, Wechsler B, et al. Pacemaker infective endocarditis. Am J Cardiol 1998; 82: 480-4.
- Jassal DS, Weyman AE. Infective endocarditis in the era of intracardiac devices: an echocardiographic perspective. Rev Cardiovasc Med 2006; 7: 119-29.
- Arber N, Copperman Y, Schapiro JM, Schapiro JM, Meiner V, Lossos IS, et al. Pacemaker endocarditis. Report of 44 cases and review of the literature. Medicine 1994; 73: 299-305.
- Karchmer AW, Longworth DL. Infections of intracardiac devices. Cardiol Clin 2003; 21: 253-71.
- Niederhäuser U, von Segesser LK, Carrel TP, Laske A, Bauer E, Schönbeck M, et al. Infected endocardial pacemaker electrodes: successful open intracardiac removal. Pacing Clin Electrophysiol 1993; 16: 303-8.

Operation of coarctation with saccular aneurysm of descending aorta under support of low flow cardiopulmonary bypass

İnen aortanın koarktasyon ve sakküler anevrizma birlikteliğinde düşük akımlı kardiyopulmoner baypas desteğiyle operasyonu

Bilgehan Savaş Öz, Mehmet Yokuşoğlu*, Erkan Kuralay, Harun Tatar

From Departments of Cardiovascular Surgery and *Cardiology, Gülhane Military Medical Academy, Ankara, Turkey

Introduction

Coarctation of aorta has an incidence of 5-8% among all congenital heart diseases and it may be accompanied by many other anomalies. The most frequent concomitant congenital anomaly is bicuspid aorta and the others are aortic aneurysms, double aortic arc, persistent left superior vena cava, pulmonary venous return anomalies and ventricular septal defect (1). Aortic coarctation may cause hypertension, myocardial infarction, heart failure, infective endocarditis, intracranial hemorrhage, aneurysm and dissection-rupture of aorta. Life expectancy of these patients is less than 50 years (2). The most common cause of death for untreated patients is aneurysm and rupture of aorta and its branches. Resection of aneurysmatic segment of aorta is necessary to prevent rupture of aneurysm.

We present our safe surgical intervention under support of low flow cardiopulmonary bypass (CPB) in a case of coarctation which is accompanied by a large saccular aneurysm located at the thoracic aorta.

Case report

A 21-year-old male admitted to our hospital with the complaints of headache and exertional dyspnea. On physical examination, hypertension was detected and his femoral and other distal pulses were nonpalpable. Direct measurement of arterial blood pressure was 205/110 mm Hg and 60/25 mm Hg from left radial and left femoral artery, respectively. On his magnetic resonance angiography a postductal coarctation and an aneurysm with a diameter of 6 cm 2 cm below the coarctation were detected (Fig. 1).

Following anesthesia the patient was intubated by using doublelumen Carlens tube. Right femoral artery and vein were cannulated CPB. After deflation of left lung, 6x4x6 cm sized saccular type true aneurysm attaching to lobes of lung was visualized (Fig. 2). Cardiopulmonary bypass by using centrifugal pump was performed with a low flow (quarter of normal) to supply sufficient perfusion to distal aorta. A 6 cm long no:14 Dacron tube graft interposed to the involved aortic segment (Fig. 3).

The patient's postoperative period was uneventful and patient was discharged on 9th postoperative day with stable hemodynamics, palpable femoral pulses and acceptable blood pressure.

Discussion

Accompanying anomalies play a vital role in surgical planning for aortic coarctation. Progressive hypertension and pressure gradient, secondary to coarctation of aorta, can cause aneurysm at the aortic wall (3). The association between coarctation and aneurysm is a well-known entity and one-stage or two stage surgical interventions can be applied (4).

When an aortic aneurysm is present, resection of the involved aortic segment along with the coarctation is necessary, and continuity can establish with a prosthetic graft. There are some methods to main-

Yazışma Adresi /Address for Correspondence: Dr. Bilgehan Savaş Öz, Gülhane Military Medical Academy, Department of Cardiovascular Surgery, Ankara, Turkey Phone: +90 312 304 52 71 Fax: +90 312 304 52 00 E-mail: bsavoz@yahoo.com

> © Telif Hakkı 2009 AVES Yayıncılık Ltd. Şti. - Makale metnine www.anakarder.com web sayfasından ulaşılabilir. © Copyright 2009 by AVES Yayıncılık Ltd. - Available on-line at www.anakarder.com

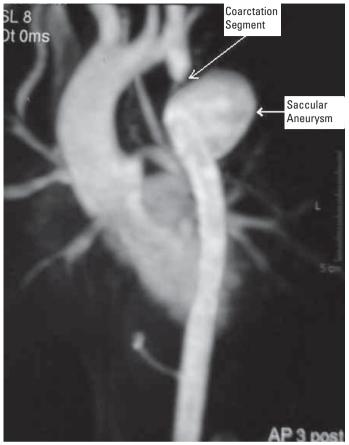

Figure 1. Magnetic resonance imaging of descending aorta

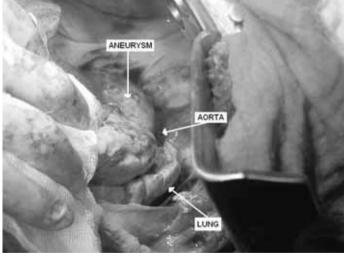

Figure 2. View of saccular aneurysm which has adhesions to left lung and surrounding tissues after left thoracotomy

tain perfusion of brain, distal organs and spine (to prevent paraplegia) and to prevent proximal hypertension and ventricular afterload during clamping of thoracic aortic aneurysm above and below the involved segment (5-8), Some of these methods are deep hypothermic circulatory arrest (DHCA), passive shunts (PS) and active shunts (AS). Surgeons prefer DHCA especially in replacement of aortic arch and situations which proximal aorta is not suitable for clamping (5, 6). In our case proximal thoracic aorta was suitable for clamping. PS technique

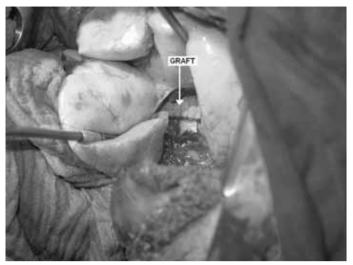

Figure 3. View of interposed Dacron graft in descending aorta

has some disadvantages like its maximal flow rate is low and distal perfusion pressure is lower than PS techniques (6, 7). Active left heart bypass with a centrifugal pump is helpful in the management of blood pressure and may reduce the incidence of ischemic damage to the spine (6, 8). We operated our case by a cannulation via femoral artery and vein under support of low flow CPB at mild hypothermia in order to supply enough blood support to the spinal cord and visceral organs in case of longer durations of cross clamp.

Conclusion

Patients with coarctation at the descending aorta and large saccular aneurysm may be operated more safely under support of low flow cardiopulmonary bypass.

References

- 1. Sarıgül A, Yurdakul Y, İşbir S, Mercan S, Çeliker A. Bicuspid aortic valve and coarctation of aorta. Turk J Pediatr 1997; 39: 429-32.
- Yörükoğlu Y, Yaveri A, Ekici E, Heper G, İkizler C. Aort koarktasyonuna sekonder akut assendan aort anevrizma disseksiyonuna cerrahi yaklaşım. Türk Göğüs Kalp Damar Cer Derg 2000; 8: 734-7.
- Paparella D, Schena S, de Luca Tupputi Schinosa L, Vitale N. One step surgical repair of type II acute aortic dissection and aortic coarctation. Eur J Cardiothorac Surg 1999; 16: 584-6.
- İnan BK, Kurtoğlu T, Uğur M, Us MH, Yılmaz AT. Koarktasyona eşlik eden aort patolojilerinde cerrahi yaklaşım. Anadolu Kardiyol Derg 2007; 7: 331-2.
- Crawford ES, Coselli JS, Safi HJ. Partial cardiopulmonary bypass, hypothermic circulatory arrest, and posterolateral exposure for thoracic aortic aneurysm operation. J Thorac Cardiovasc Surg 1987; 94: 824-7.
- Svensson LG, Crawford ES, Hess KR, Coselli JS, Safi HJ. Experience with 1509 patients undergoing thoracoabdominal aortic operations. J Vasc Surg 1993; 17: 357-68.
- Kaplan DK, Atsumi N, D'Ambra MN, Vlahakes GJ. Distal circulatory support for thoracic aortic operations: effects of intracranial pressure. Ann Thorac Surg 1995; 59: 448-52.
- Simon DM, Oyarzun JR, Donahoo JS. Repair of aneurysmal aortic coarctation in an octogenarian. Ann Thorac Surg 2001; 72: 913-5.