hypertension, trombophilia, anemia, diabetes mellitus, smoking and preeclampsia.

Conclusion

Acute MI during pregnancy has high maternal and fetal mortality rates and in most cases vasospasm, hypercoagulable state and additional exogenous factors (e.g. progestogens and smoking) may be the underlying mechanism.

References

- 1. Hankins GD, Wendel GD Jr, Leveno KJ, Stoneham J. Myocardial infarction during pregnancy: a review. Obstet Gynecol 1985; 65: 139-46.
- 2. Roth A, Elkayam U. Acute myocardial infarction associated with pregnancy. Ann Intern Med 1996; 125: 751-62.
- Koh CL, Viegas OA, Yuen R, Chua SE, NG BL, Ratnam SS. Plasminogen activators and inhibitors in normal late pregnancy, postpartum and in the postnatal period. Int J Gynaecol Obstet 1992; 38: 9-18.

- 4. Badui E, Enciso R. Acute myocardial infarction during pregnancy and puerperium: a review. Angiology 1996; 47: 739-56.
- 5. Kulka PJ, Scheu C, Tryba M, Grünewald R, Wiebalck A, Oberheiden R. Myocardial infarction during pregnancy. Anaesthesist 2001; 50: 280-4.
- Nakagawa T, Yasuno M, Tanahashi H, Ohnishi S, Nishino M, Yamada Y, et al. A case of acute myocardial infarction. Intracoronary thrombosis in two major coronary arteries due to hormone therapy. Angiology 1994; 45: 333-8.
- Seeger H, Wallwiener D, Mueck AO. Effect of medroxyprogesterone acetate and norethisterone on serum-stimulated and estradiol inhibited proliferation of human coronary artery smooth muscle cells. Menopause 2001; 8: 5-9.
- WHO World Health Organization Collaborative Study of Cardiovascular Disease and Steroid Hormone Contraception. Cardiovascular disease and use of oral and injectable progestogen-only contraceptives and combined injectable contraceptives. Contraception 1998; 57: 315-24.
- Ladner HE, Danielsen B, Gilbert WM.Acute myocardial infarction in pregnancy and the puerperium: A population-based study. Obstet Gynecol 2005; 105: 480-4.
- James AH, Jamison MG, Biswas MS, Brancazio LR, Swamy GK, Myers ER. Acute myocardial infarction in pregnancy: a United States population – based study. Circulation 2006; 113: 1564-71.

Hepatopulmonary syndrome associated with Budd-Chiari syndrome

Budd-Chiari sendromu ile birliktelik gösteren hepatopulmoner sendrom

F. Ayşenur Paç, Deniz N. Çağdaş, Meral Akdoğan*, Neslihan İnci Zengin**, Nurgül Şaşmaz*

From Departments of Pediatric Cardiology, and Internal Medicine *Section of Gastroenterology, ** Section of Pathology, Yüksek İhtisas Education and Research Hospital, Ankara, Turkey

Introduction

Budd-Chiari Syndrome (BCS) is a rare cause of portal hypertension. Occlusion of inferior vena cava (IVC) or hepatic vein (HV) causes BCS and leads to centrilobular congestion and necrosis of liver. We present a cyanotic patient with BCS associating with hepatopulmonary syndrome (HPS).

Case Report

A 15-year-old girl admitted with dyspnea and cyanosis. She was referred to our clinic with the prediagnosis of congenital heart disease. On examination, there was cyanosis of the skin and mucosa; clubbing of the fingers and toes (Fig.1) and a grade 2/6 systolic murmur. Electrocardiography showed right axis deviation. Chest X-ray and thoracal computed tomography findings are presented in Figure 2. The pulmonary veins in the lower parts of the lungs were prominent and enlarged.

Her laboratory results revealed; hemoglobin, 17.9 g/dl; platelets, 120000/mm³, white blood cell count, 5000/mm³. Blood glucose level was 73 mg/dl, alanine aminotransferase, 29 U/L; aspartate aminotransfer-

ase, 38 U/L; gamma-glutamyl transferase, 52 U/L; alkaline phosphatase, 490 U/L; total protein, 7.6 mg/dl; albumin, 3.9 mg/dl; total bilirubin, 3.32 mg/dl; direct bilirubin, 1.02 mg/dl. Arterial blood gas analysis revealed;

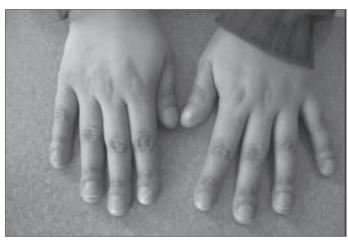

Figure 1. Cyanosis and clubbing of the fingers are shown in the figure

Address for Correspondence/Yazışma Adresi: Dr. Deniz N. Çağdaş, Department of Pediatric Cardiology, Yüksek İhtisas Education and Research Hospital Ankara, Turkey Phone: +90 312 306 17 24 Fax: +90 312 312 41 20 E-mail: cagdasdenizna@yahoo.com © Telif Hakkı 2010 AVES Yavıncılık Ltd. Sti. - Makale metnine www.anakarder.com web savfasından ulasılabilir.

© Telif Hakki 2010 AVES Yayıncılık Ltd. Şti. - Makale metnine www.anakarder.com web sayfasından ulaşılabilir. ©Copyright 2010 by AVES Yayıncılık Ltd. - Available on-line at www.anakarder.com doi:10.5152/akd.2010.073 pH, 7.403; PC02, 30.9 mmHg; P02, 31.1 mmHg; S02, 54.9%; HC03, 18.9 mmol/L; MetHb, 0.9 %. Hepatitis A, B and C, cytomegalovirus and toxoplasma antibodies were negative. Paroxysmal nocturnal hemoglobinuria panel, α 1-antitrypsin, blood copper, ceruloplasmin, sweat test, protein C and S, antithrombin III were in normal limits. Factor V Leiden mutation, prothrombin 20210A mutation were negative.

After echocardiography revealed normal findings, contrastenhanced echocardiography was performed. Contrast medium, seen as micro bubbles, after appeared in right chambers, appeared in left heart in a period of 4-6 heart beats.

Oxygen saturation by digital pulse oximetry was 72-74%. With O_2 (2lt/min, nasal cannula), it was 78%. It was 65-69 % in upright position and 50-55 % with exertion.

Pulmonary angiography showed dilated capillaries (Fig. 3). On abdominal ultrasound and CT (Fig. 4a), multiple large nodules in liver and splenomegaly were seen (vertical length: 150 mm). Esophagogastroduodenoscopy revealed esophageal varicose veins. Doppler ultrasound showed normal course of IVC. Liver biopsy revealed prominent dilatation of sinusoids around central veins (Fig. 5) which was compatible with venous outflow obstruction. Vena cavography and hepatic venography showed that there was not a web in IVC and the course of right HV and its branches were abnormal (Fig. 4b). Partial liver transplantation was planned for patient.

Discussion

For patients with cyanosis, intracardiac and intrapulmonary shunts should be considered. Contrast-enhanced echocardiography is useful for discrimination (1).

Differential diagnosis of intrapulmonary shunts includes two conditions: pulmonary arteriovenous malformations (PAVM) and HPS (2). PAVM are characterized by abnormal communications between the pulmonary arteries and veins (3). Approximately two thirds of PAVM occur in hereditary hemorrhagic teleangiectasia (2).

The triad of 'HPS' are liver disease, hypoxemia with a Pa02<70 mmHg while breathing room air and evidence of intrapulmonary vascular dilatations (4). Patients with HPS can present with either hepatic (80%) or pulmonary symptoms (20%) (5). Most common pulmonary symptom is dyspnea, which may accompany platypnea, and/or orthodeoxia. Platypnea and orthodeoxia are not pathognomonic for HPS. But, association with liver dysfunction strongly suggests HPS.

Hepatopulmonary syndrome (HPS) is associated with many types of liver diseases. Association with BCS is rare (6). Budd-Chiari Syndrome (BCS) which is due to hepatic outflow obstruction, occur in a variety of conditions, particularly prothrombotic states. Occlusion of a single HV is usually silent (7). Overt BCS generally requires the occlusion of at least two HV. Enlargement of the caudate lobe is common because blood is shunted through it directly into IVC. Large nodules in liver have been described in literature as benign regenerative nodules associated with BCS (8). In our patient, symptoms of HPS were dominant. BCS showed a severe and chronic course because of insidious progress of HPS. Caudate lobe hypertrophy, large nodules in the liver, hepatic venographic findings and liver biopsy were compatible with BCS.

In series of Gentil-Kocher et al. (9), all children with BCS had hepatomegaly and 3 children had acute refractory ascites. Liver function tests were normal in most of them. Dilawari et al. (10) suggested that children usually do not have acute BCS, and chronic BCS in children and adolescents is similar to BCS in adults.

Figure 2. a) Chest radiogram b) Chest tomography of the basal segment

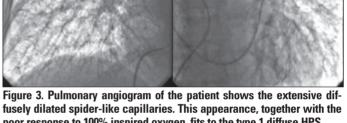

poor response to 100% inspired oxygen, fits to the type 1 diffuse HPS HPS - hepatopulmonary syndrome

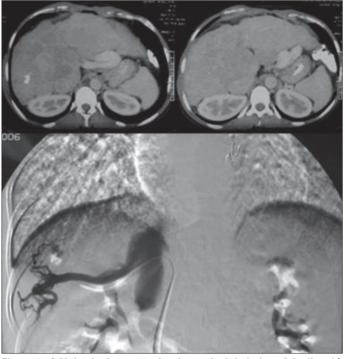

Figure 4. a) Abdominal tomography shows the lobulation of the liver b) Hepatic venography: the course of the right hepatic vein is abnormal, and the middle and the left hepatic veins are not seen



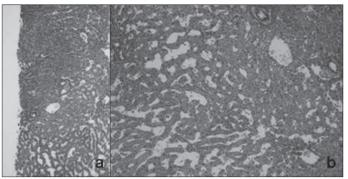

Figure 5. Dilatations of sinusoids around the central veins (Trichrome stain, a. x40 and b. x100)

Conclusion

This is a rare case of BCS that showed clinical features of HPS before clinical findings of liver dysfunction. Because of her deep cyanosis due to HPS, differential diagnosis with cyanotic congenital heart diseases, Eisenmenger syndrome and pulmonary hypertension was required.

References

- Hopkins WE, Waggoner AD, Barzilai B. Frequency and significance of intrapulmonary right-to-left shunting in end stage liver disease. Am J Cardiol 1992; 70: 516-9.
- 2. Gossage JR, Kanj G. Pulmonary arteriovenous malformations: a state of the art review. Am J Respir Crit Care Med 1998; 158: 643-61.
- 3. Churton T. Multiple aneurysms of the pulmonary artery. BMJ 1897; 1: 1223-5.
- Kennedy TC, Knudson RJ. Exercise-aggravated hypoxemia and orthodeoxia in cirrhosis. Chest 1977; 72: 305-9.
- Lange PA, Stoller JK. The hepatopulmonary syndrome. Ann Intern Med 1995; 122: 521-9.
- De BK, Sen S, Biswas PK, Mandal SK, Das D, Das U, et al. Occurrence of hepatopulmonary syndrome in Budd-Chiari syndrome and the role of venous decompression. Gastroenterology 2002; 122: 897-903.
- Al-Damegh S. Budd-Chiari syndrome: a short radiological review. J Gastroenterol Hepatol 1999; 14: 1057-61.
- Wanless IR. Regenerative nodules in Budd-Chiari syndrome. Hepatology 1994; 19: 1391.
- Gentil-Kocher S, Bernard O, Brunelle F, Hadchouel M, Maillard JN, Valayer J, et al. Budd-Chiari syndrome in children: report of 22 cases. J Pediatr 1988; 113: 30-8.
- Dilawari JB, Bambery P, Chawla Y, Kaur U, Bhusnurmath SR, Malhotra HS, et al. Hepatic outflow obstruction (Budd- Chiari Syndrome). Experience with 177 patients and a review of the literature. Medicine 1994; 73: 21-36.

Late onset LIMA first branch steal syndrome after coronary artery bypass surgery

Koroner arter baypas cerrahisi sonrası geç ortaya çıkan LIMA ilk dal çalma sendromu

Hakan Bingöl, Nurkay Katrancıoğlu, Emre Özker, Celalettin Günay, Faruk Cingöz, Harun Tatar

Department of Cardiovascular Surgery, Faculty of Medicine, Gülhane Military Medical Academy, Ankara, Turkey

Introduction

Left internal mammarian artery (LIMA) use for left anterior descending artery (LAD) in coronary artery bypass surgery (CABG) has been accepted as the first choice of graft due to its long term high patency rate (1). Histologically, the artery has a strong elastic membrane, which helps the vessel resist the atherosclerotic process (2). On the other hand, postoperative angina is not always related to arteriosclerotic coronary stenosis. Occasionally, an untied LIMA branch may redirect the blood flow toward the thoracic wall and can cause angina pectoris (3).

In this report, we present a patient who presented with late onset of angina pectoris related to the untied first branch of LIMA after CABG operation. The patient was operated using a minimally invasive technique.

Case report

A 71-year-old-male was admitted to our clinic with new onset of effort related angina pectoris. The patient had known hypertension, hyperlipidemia and coronary artery disease with a two-vessel coronary artery bypass surgery done (LIMA to left anterior descending artery (LAD), saphenous vein graft (SVG) to the second marginal branch (OM2)) 2 years ago. Reversible ST segment elevation in the anterior precordial leads was detected on exercise treadmill test electrocardiogram (ECG). The ejection fraction was 55% with no wall motion abnormalities noted. On control coronary angiography, new coronary artery lesions were not observed and LIMA-LAD, SVG-OM2 grafts were seen to be patent.

©Copyright 2010 by AVES Yayıncılık Ltd. - Available on-line at www.anakarder.com

Address for Correspondence/Yazışma Adresi: Emre Özker, MD, Gülhane Military Medical School, Faculty of Medicine, Department of Cardiovascular Surgery, Ankara, Turkey Phone: +90 312 304 20 00 Fax: +90 312 304 27 00 E-mail: dremreozker@yahoo.com

[©] Telif Hakkı 2010 AVES Yayıncılık Ltd. Şti. - Makale metnine www.anakarder.com web sayfasından ulaşılabilir.

doi:10.5152/akd.2010.074