Unexpected complication of diaphragmatic hernia: Compression of the heart by liver **a**

A 51-year-old female patient was admitted to our hospital with complaints of shortness of breath and chest pain since 3 months. Her history revealed dual mesh repair for a large diaphragmatic hernia defect because of the compression of the right heart chambers by liver hernia 11 years ago and hypertension. Physical examination revealed elevated jugular venous pressure, hepatomegaly, and mild lower-extremity edema. Electrocardiography revealed sinus rhythm with negative T waves in DIII and aVF derivations. Chest X-ray revealed an elevated right-sided hemidiaphragm (Fig. 1). Two-dimensional transthoracic echocardiography demonstrated hepatic compression of the right atrium and right ventricle (Fig. 2a and 2b, Video 1). Doppler flow pattern across the tricuspid valve gradient (maximum gradient: 34 mm Hg; mean gradient: 16 mm Hg) was also noted (Fig. 2c). Left ventricular ejection fraction was 60%. Chest computed tomography identified the mass as a large transdiaphragmatic herniation of the left liver lobe protruding through a defect and hepatic compression of the right atrium and right ventricle (Fig. 2d-2f). As a definitive treatment, we recommended dual mesh repair for the diaphragmatic hernia defect, but the patient refused to get operated.

In most cases, diaphragmatic eventration is asymptomatic, with incidental discovery on chest radiography or may present with dyspnea, chest infection, and gastrointestinal symptoms.

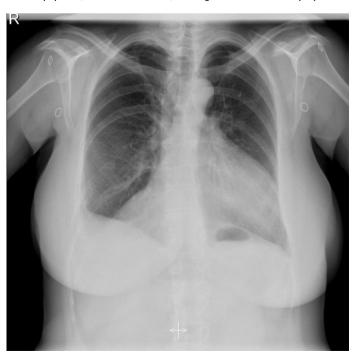

Figure 1. Chest radiography (anteroposterior) showing an elevated rightsided hemidiaphragm

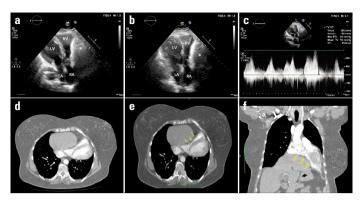

Figure 2. Two-dimensional transthoracic echocardiography showing hepatic compression of the right atrium and right ventricle (apical views of the four chambers) (a and b) and Doppler flow pattern showing the tricuspid valve gradient (c); Computed tomography of the chest showing the mass as a large transdiaphragmatic herniation of the left liver lobe protruding through a defect and hepatic compression of the right atrium and right ventricle from axial (d and e) and coronal (f) views

Cardiac compression is a rare presentation of diaphragmatic eventration and has been reported in a few cases in association with other pathological processes predisposing to compression. Right atrial compression with the obstruction of the systemic venous drainage is a very rare presentation of diaphragmatic eventration; however, significant hepatic compression of both the right atrium and right ventricle has not been previously reported.

Yalçın Velibey, Sinan Şahin*, Tolga Sinan Güvenç,
Hakan Barutca*, Size Güzelburç
Departments of Cardiology and *Radiology, Siyami Ersek Thoracic and Cardiovascular Surgery Center, Training and Research Hospital;
İstanbul-Turkey

Video 1. Two-dimensional transthoracic echocardiography showing hepatic compression of the right atrium and right ventricle and Doppler flow pattern showing tricuspid valve gradient.

Address for Correspondence: Dr. Yalçın Velibey, İstanbul Dr. Siyami Ersek Göğüs Kalp ve Damar Cerrahisi, Eğitim ve Araştırma Hastanesi, Tibbiye Sok. No:13, Üsküdar, İstanbul-*Türkiye*Phone: +90 216 444 52 57
Fax: +90 216 337 97 19
E-mail: dr_yalchin_dr@yahoo.com.tr
@Copyright 2018 by Turkish Society of Cardiology - Available online at www.anatoljcardiol.com
DOI:10.14744/AnatolJCardiol.2018.05014

Giant atrial septal aneurysm prolapsing into the right ventricle in an asymptomatic infant **a**

A 10-month-old girl was referred to the pediatric cardiology clinic due to a cardiac murmur. On initial physical examination,