LETTERS TO THE EDITOR

Turk J Hematol 2023;40:68-81

Management of Relapsed Hodgkin Lymphoma During the Second Trimester of Pregnancy: Case Report

Gebeliğin İkinci Trimesterinde Nüks Eden Hodgkin Lenfomanın Yönetimi: Olgu Sunumu

₱ Fatih Yaman, ₱ Neslihan Andıç, ₱ Nur Oğuz Davutoğlu, ₱ Hava Üsküdar Teke, ₱ Eren Gündüz

Eskişehir Osmangazi Faculty of Medicine, Department of Hematology, Eskişehir, Türkiye

To the Editor.

Hodgkin lymphoma (HL) is the most common hematological malignancy in pregnancy with an incidence among pregnant women of 1/1000 to 1/3000 [1]. Its course in pregnancy is similar to that seen among non-pregnant patients [2]. However, management of these cases poses medical and ethical challenges when there are indications for treatment. In the literature, there are different suggested treatment protocols upon the initial diagnosis of these patients. Doxorubicin, bleomycin, vinblastine, and dacarbazine (ABVD) is the most commonly used treatment option in first-line therapy [3]. Involved-field radiotherapy can also be given as a first-line treatment option in suitable early-stage cases, but it is generally not preferred because it may harm the fetus. Meanwhile, data on second-line therapies for relapsed patients are limited [4,5].

A 27-year-old female patient received six cycles of ABVD with a diagnosis of nodular sclerosing HL. Positron emission tomography-computerized tomography (PET-CT) scans after two and six cycles were negative. Twelve months after the completion of the initial therapy, she presented with a complaint of dyspnea at 21 weeks of pregnancy with twins. A lesion of 13.5x9x16.5 cm extending from the anterior mediastinum to the left hemithorax and pleural effusion of 11 cm in the left hemithorax were detected by computerized tomography (CT) (Figure 1). Biopsy of the mediastinal mass resulted in a diagnosis of nodular sclerosing HL. Ann Arbor staging could not be done because we could not perform abdomen CT, but the case was at least bulky stage IIA. Ifosfamide, carboplatin, and etoposide (ICE) chemotherapy was given to the patient. Due to the onset of preterm labor after two cycles of ICE treatment, a cesarean delivery was performed at 28+5 weeks of pregnancy. No problems were detected in the infants beyond the problems caused by prematurity. The patient had a negative PET-CT scan with a Deauville score of 1 after two further cycles of ICE treatment (Figure 2). Stem cell mobilization was performed with the third cycle of ICE. Autologous stem cell transplantation was performed with the carmustine, etoposide, cytarabine, and melphalan (BEAM) preparation regimen. The patient achieved complete remission in the 6th month of follow-up after the transplant and the babies were alive and healthy at 9 months.

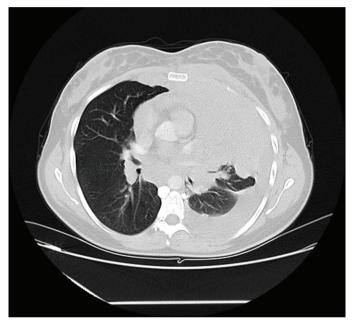

Figure 1. Computerized tomography scan at the time of diagnosis.



Figure 2. Positron emission tomography scan after treatment.

Turk J Hematol 2023;40:68-81 LETTERS TO THE EDITOR

Cases of relapsed HL during pregnancy are very rare. Therefore, limited data are available on salvage chemotherapy combinations in HL during pregnancy. Considering that ABVD is relatively safe in the second trimester, ABVD re-treatment may be considered, especially if the previous exposure involved two to four courses and relapse occurred at least 6 months after completing the first-line therapy [6]. Attention should be paid to not exceeding the cumulative toxic dose of doxorubicin. Our patient relapsed 12 months after the first-line therapy, but disease progression was very fast. Therefore, we considered dexamethasone, cisplatin, and cytarabine (DHAP) and ICE as salvage treatments. Some studies have shown that platinum and gemcitabine-based regimens can be used after the first trimester [6,7]. Based on data for other cancers, we found positive reports about etoposide, doxorubicin, and ifosfamide [8,9]. A case series of pregnant patients with melanoma receiving immunotherapy showed increased incidence of obstetric complications such as prematurity and low birth weight, and administration of these regimens is not recommended during gestation [10]. Brentuximab vedotin is also not recommended as it is teratogenic based on animal studies [11].

Our patient relapsed in the 12th month after completion of the initial therapy. This might be considered a high-risk feature. However, since there were no other high-risk features and the patient did not want to receive further treatment, we did not prescribe brentuximab maintenance.

Low birth weight and preterm delivery have been reported in cases of HL patients receiving chemotherapy during pregnancy [7]. Our patient also gave birth prematurely, but considering that she was pregnant with twins, we cannot say that it was due to chemotherapy alone.

Here we have reported a patient with a twin pregnancy who experienced relapsed HL during the second trimester and was treated with ICE salvage chemotherapy without any serious fetal or pregnancy complications.

Keywords: Hodgkin lymphoma, Relapse, Pregnancy, Chemotherapy

Anahtar Sözcükler: Hodgkin lenfoma, Relaps, Gebelik, Kemoterapi

Ethics

Informed Consent: Obtained.

Authorship Contributions

Concept: F.Y., N.A., N.O.D., H.Ü.T., E.G.; Design: F.Y., N.A., N.O.D., H.Ü.T., E.G.; Data Collection or Processing: F.Y., N.A., N.O.D., H.Ü.T., E.G.; Analysis or Interpretation: F.Y., N.A., N.O.D., H.Ü.T., E.G.; Literature Search: F.Y., N.A., N.O.D., H.Ü.T., E.G.; Writing: F.Y., N.A., N.O.D., H.Ü.T., E.G.

Conflict of Interest: No conflict of interest was declared by the authors.

Financial Disclosure: The authors declared that this study received no financial support.

References

- Smith LH, Danielsen B, Allen ME, Cress R. Cancer associated with obstetric delivery: results of linkage with the California Cancer Registry. Am J Obstet Gynecol 2003;189:1128–1135.
- Connors JM. Clinical manifestations and natural history of Hodgkin's lymphoma. Cancer J 2009;15:124–128.
- Kroll-Balcerzak R, Baranska M, Gil L, Kazmierczak M, Balcerzak A, Izycki D. Hodgkin lymphoma in pregnancy—current management practice based on case report series. Ginekol Pol 2019;90:233–234.
- 4. Bachanova V, Connors JM. How is Hodgkin lymphoma in pregnancy best treated? Hematology Am Soc Hematol Educ Program 2008;2008:33-34.
- Eyre TA, Lau IJ, Mackillop L, Collins GP. Management and controversies of classical Hodgkin lymphoma in pregnancy. Br J Haematol 2015;169:613–630.
- 6. Moshe Y, Bentur OS, Lishner M, Avivi I. The management of Hodgkin lymphomas in pregnancies. Eur J Haematol 2017;99:385–391.
- Maggen C, Dierickx D, Lugtenburg P, Laenen A, Cardonick E, Shmakov RG, Bellido M, Cabrera-Garcia A, Gziri MM, Halaska MJ, Ottevanger PB, Van Calsteren K, O'Laughlin A, Polushkina E, Van Dam L, Avivi I, Vandenberghe P, Woei-A-Jin FJSH, Amant F; International Network on Cancer, Infertility and Pregnancy. Obstetric and maternal outcomes in patients diagnosed with Hodgkin lymphoma during pregnancy: a multicentre, retrospective, cohort study. Lancet Haematol 2019;6:e551-e561.
- 8. Danet C, Araujo M, Bos-Thompson MA, Portolan G, Gautier S, Vanlemmens L, Bonenfant S, Jonville-Béra AP, Cottin J, Vial T, Bavoux F, Montastruc JL, Damase-Michel C, Benevent J, Bourgeois-Mondon I, Lacroix I. Pregnancy outcomes in women exposed to cancer chemotherapy. Pharmacoepidemiol Drug Saf 2018;27:1302–1308.
- 9. Mir O, Berrada N, Domont J, Cioffi A, Boulet B, Terrier P, Bonvalot S, Trichot C, Lokiec F, Le Cesne A. Doxorubicin and ifosfamide for high-grade sarcoma during pregnancy. Cancer Chemother Pharmacol 2012;69:357-367.
- Andrikopoulou A, Korakiti AM, Apostolidou K, Dimopoulos MA, Zagouri F. Immune checkpoint inhibitor administration during pregnancy: a case series. ESMO Open 2021;6:100262.
- 11. de Claro RA, McGinn K, Kwitkowski V, Bullock J, Khandelwal A, Habtemariam B, Ouyang Y, Saber H, Lee K, Koti K, Rothmann M, Shapiro M, Borrego F, Clouse K, Chen XH, Brown J, Akinsanya L, Kane R, Kaminskas E, Farrell A, Pazdur R. U.S. Food and Drug Administration approval summary: brentuximab vedotin for the treatment of relapsed Hodgkin lymphoma or relapsed systemic anaplastic large-cell lymphoma. Clin Cancer Res 2012;18:5845-5849.

©Copyright 2023 by Turkish Society of Hematology Turkish Journal of Hematology, Published by Galenos Publishing House

