Journal of Multiple Sclerosis Research 2023;3(1):1-8

Content of this journal is licensed under a Creative Commons Attribution-NonCommercial-NoDerivatives 4.0 International License.



# Association of Trigeminal Neuralgia with Multiple Sclerosis: A Comprehensive Review of Neuropathic Pain Treatment

Chrysoula Petrou<sup>1</sup>, Anestakis Doxakis<sup>2</sup>, Marissa A. Barrera<sup>3</sup>, Polyanthi Konstantinidou<sup>4</sup>

<sup>1</sup>Aristotle University of Thessaloniki, Thessaloniki, Greece

<sup>2</sup>University of Cyprus Faculty of Medicine, Department of Pathology, Nicosia, Cyprus

<sup>3</sup>Yeshiva University, Katz School of Science and Health, New York, United States

<sup>4</sup>Forensic Medical Service of Thessaloniki, Laboratory of Pathology, Thessaloniki, Greece

## Abstract

This comprehensive review aimed to evaluate the association between trigeminal neuralgia and multiple sclerosis (MS). Neuropathic pain was analyzed, and trigeminal neuralgia and MS were compared. Pharmacological and surgical treatments for trigeminal neuralgia in patients with MS were explored in detail. The inclusion criteria were as follows: (1) studies of (2) adult participants with trigeminal neuralgia caused by MS, (3) employing pharmacological or surgical interventions and (4) evaluating outcomes related to pain reduction. Carbamazepine or oxcarbazepine is the first-line drug, and lamotrigine, baclofen, gabapentin, and pregabalin are second-line drugs. If the drug cannot control the pain, surgical options must be considered. The surgical procedures include surgical removal of peripheral lesions that are distal to the ganglion, percutaneous gasserian ganglion surgery, stereotactic radiosurgery, and microvascular decompression in the posterior fossa. Owing to the scarcity of data, medical treatment of a patient with MS-related trigeminal neuralgia is challenging. Initiating pharmacological therapy, followed by surgery, is recommended.

Keywords: Multiple sclerosis, neuropathic pain, pharmacological treatment, trigeminal neuralgia

## Introduction

Multiple sclerosis (MS) is a disorder that affects the central nervous system, which is characterized by volatile elaboration and contrasting clinical instantiations. Even if pain is one of the most frequent complications of MS, the existence of trigeminal neuralgia (TN) is rare. This review aimed to evaluate the association between TN and MS. Although analogous studies have been conducted in recent times, it is precious to note new data on remedial and clinical approaches as the wisdom is fleetly evolving.

### MS

MS is a degenerative disease that causes nerve fiber demyelination and axonal damage (1). The progression of damaged lesions and plaques in the brain leads to not only motor but also sensory and cognitive-communication impairments (2).

In 2013, 2.3 million people were living with MS globally, whereas in 2020, 2.8 million cases were reported (3). MS has four subtypes: relapsing-remitting (RR), secondary progressive, primary progressive, and progressive-remitting types (4). RRMS occurs in approximately 85% of cases. In addition, >50 signs are related to MS. These symptoms can vary not only in duration but also in severity (4,5). Common symptoms include numbness or weakness in one or more limbs, usually occurring on one side of the body at a time, tingling, electric shock sensation that occurs with certain neck movements, especially when the neck is bent forward (Lhermitte sign), lack of coordination, unsteady gait or inability to walk, and blurred vision. The most prominent signs of MS include intense exhaustion; unhappiness; deficits in bladder, bowel, and sexual function; insensibility and/or sensory excitement in the hands and legs; aches; dizziness; increased muscle tone; agitation; and visual, cognitive, speech, and swallowing problems (4,6,7).

Address for Correspondence: Chrysoula Petrou, Aristotle University of Thessaloniki, Thessaloniki, Greece E-mail: petrousyla@gmail.com ORCID-ID: orcid.org/0000-0002-4401-424X Received: 25.01.2023 Accepted: 07.04.2023

©Copyright 2023 by Multiple Sclerosis Research Association. Journal of Multiple Sclerosis Research, published by Galenos Publishing House.

Journal of Multiple Sclerosis Research 2023;3(1):1-8

Many MS-related signs may be managed with medical remedies and multidisciplinary care from a team consisting of neurologists, psychologists, physical, occupational, and speech-language therapists (5). Interferons (IFNs) and glatiramer acetate, which are the first approved treatments, are widely used drugs that relatively reduce the frequency of MS relapses (8). Commonly used complaint-modifying curative agents for MS include ocrelizumab, natalizumab, dimethyl fumarate, teriflunomide, IFN- $\beta$ , and glatiramer acetate. Mitoxantrone (9) is one of the rarely used complaint-modifying treatments for RMS in recent times, whereas alemtuzumab (10-12) and cladribine (13) are recently approved treatment options and are increasingly used.

#### **Neuropathic Pain**

According to the International Association for the Study of Pain, neuropathic pain results from a deficit in the somatosensory nervous system (14). The frequency of habitual pain ranges from 3-17. The prevalence ranges from 3.9 to 42.0/100,000 person-times in patients with post-herpetic neuralgia, from 12.6 to 28.9/100,000 person-times in patients with TN, from 15.3 to 72.3/100,000 person-times in patients with diabetic neuralgia, and from 0.2 to 0.4/100,000 person-times for patients with lingual pharyngeal neuralgia. In addition, neuropathic pain was more common in women (60.5% of cases), peaked at the age of 50-64 years, and was more constantly reported by workers and people from pastoral areas (15).

According to Finnerup en al. (16), the vast majority of patients diagnosed with neuropathic pain complain of continuous or sporadic impulsive pain. Neuropathic pain is often characterized as flaming, shooting, stabbing, pressing, or freezing pain (17,18). Neuropathic pain is typically categorized according to its causative condition. The latest ICD 11<sup>th</sup> edition classified neuropathic pain into peripheral and central neuropathic pain according to the state of damage or condition, which may be located in the peripheral or central somatosensory nervous system (19).

Tricyclic antidepressants, gabapentin, pregabalin, and serotonin-norepinephrine reuptake inhibitors (duloxetine, and venlafaxine) are the first-line medications. Capsaicin patches, lidocaine patches, and subcutaneous botulinum toxin type A injections are recommended only for peripheral neuropathic pain with mild severity (20). Tramadol and opioids are quite tolerable drugs; however, in general, they are not prescribed to patients with chronic pain (21,22). Most medical treatments often have side effects. Thus, many cases do not progress in the pain scale when receiving these medicines at tolerated doses (20). When monotherapy is partially effective, physicians proceed to combination treatment.

#### ΤN

The trigeminal nerve is the fifth cranial nerve. Its main function is to innervate sensory and motor sensations in the face. TN is described as a one-sided, abrupt, shock-like pain in one or more parts of areas innervated by the trigeminal nerve are touched.

TN is divided into classic TN and secondary TN (23). The incidence of TN ranges from 0.03 to 0.3 (24-27). In addition, 2-4% of patients with MS (pwMS) may present with trigeminal symptoms and may be the main feature of the disease in 1-5% of patients. By contrast, 2-14% of patients with TN are also diagnosed with MS (23,24,28-36).

The origin of pain is the trigeminal nerve or the region around it. In 80-90% of cases, the pain is caused by vessels that compress the nerve root in the posterior fossa (37-39). Other conditions may also cause pain, for example, MS causes pain in the root entry zone (REZ) of the trigeminal nerve (40). Initial treatment of TN includes drug treatment with anticonvulsants [carbamazepine (CBZ), oxcarbazepine (OXC), phenytoin, fosphenytoin, baclofen, lamotrigine, pimozide, levetiracetam, gabapentin, pregabalin, clonazepam, valproate, and misoprostol]. If drug treatment fails, the pain persists, or the side effects are unacceptable, the physician needs to consider percutaneous radiation therapy or open surgery (Figure 1). In essence, percutaneous, radiosurgical, and open incisional treatments are more effective in patients with TN type 1. Compared with patients with type 1 TN, those with TN type 2 are more likely to have pain recurrence and a shorter pain-free interval. Patients with secondary AI (e.g., tumors) should be treated for underlying pathology (e.g., resection and tumor decompression) to be relieved from pain. In patients who are not candidates for surgery, drug treatment of secondary TN may be offered for symptom control (41).

#### MS, TN, and Neuropathic Pain

According to the International Classification of Headache Disorders (42) and the TN classification as presented by the Special Interest Group on Neuropathic Pain, classic TN, caused by vascular contraction leading to morphological acclimation in the trigeminal root, is distinguished by secondary TN, due to an identifiable underpinning neurological complaint and idiopathic TN (43).

Over 15% of cases with TN are classified as secondary TN (44-46) and are analyzed in the presence of anatomical abnormalities stirring the trigeminal nerve in addition to vascular compression, in conjunction with plaques caused by MS, tumors, and cranial base abnormalities. The most commonly comprehensible anomalies are plaques caused by MS. PwMS are 20 times more likely to develop TN (32). This neuropathic pain status is observed in 1.9-4.9% of pwMS (47-51), regardless of the MS type. By contrast, only 2-14% of patients with TN are also diagnosed with MS (49).

Secondary TN caused by MS, like classic and idiopathic traumatic brain injury, presents with abrupt, usually one-sided, sharp, or electric shock-like recurrent pain, which is distributed in one or more branches of the trigeminal nerve. The rough attacks,

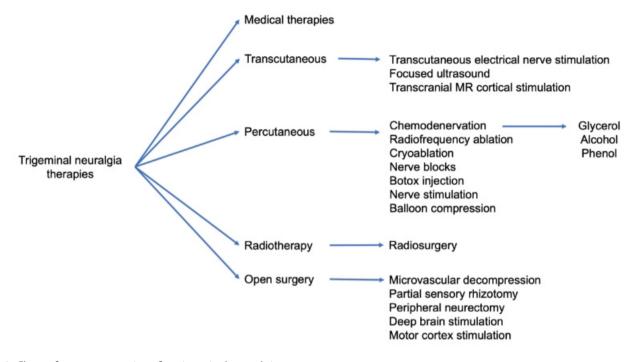

Figure 1. Chart of treatment options for trigeminal neuralgia

which may last from a fraction of a second to 2 min, are usually caused by stimulation of cutaneous or mucosal areas of the trigeminal ganglion called fire chambers.

MS-related TN mostly affects women more than men and mostly on the right side than on the left side (36,52). Still, MS-related TN occurs at a young age in pwMS, with the age of onset between 40 and 50 years (36,52). In MS-related TN, only the first branch may be affected, although the alternate and/or third branch may be affected in approximately 90% of patients (45,46,52). Although signs of MS-related TN resemble those of classic TN, pwMS more often experience bilateral pain. In particular, 18% of pwMS exhibit bilateral TN (36,52). Clinical preferences in sensitive places, which are clear locations of secondary TN, were observed in 37 patients with secondary TN (45,47). Although a younger age and trigeminal sensitivity are related to a high risk of secondary TN and should be regarded as helpful in differentiating secondary TN from classic TN, the lack of these clinical signs does not count TN secondary to MS (53,47). Secondary TN in MS is considered associated with murine demyelinating plaque.

#### Methods

This review addressed the question of whether pharmacological or surgical treatment is more beneficial in pwMS and TN. Fiftyseven studies were included (17 focused on pharmacological treatment and 40 on surgical treatment). Literature studies were searched in PubMed, Springer Link, Neurology.org, JAMA Neurology, and Journal of Neurosurgery databases. Data recorded between 1966 and 2022 were collected, and the following keywords were also used in the search: neuropathic pain, MS, medications for TN, and surgeries for TN.

Sofar, no placebo-controlled trials have been conducted. Current studies include small, open-label trials focused on therapies with gabapentin, topiramate, CBZ, misoprostol, lamotrigine, or their combination (23,24,30,32,54-66). These reported cases imply the efficacy of lamotrigine as monotherapy or in combination with gabapentin or CBZ, topiramate, and gabapentin (32). Initial treatment, as in classical and idiopathic TN, is grounded on the use of sodium-channel blockers, namely, CBZ and OXC (67,68).

For pwMS in whom pharmacologic therapy failed, percutaneous, surgical, and radiosurgical options are available. Surgical procedures include surgical removal of peripheral lesions distal to the ganglion, percutaneous techniques at the gasserian ganglion, stereotactic radiosurgery (SRS), and microvascular decompression (MVD) in the posterior fossa (69-71). The main surgical methods include surgical removal of peripheral lesions of the terminal trigeminal nerves at their exit from the facial bones: neurectomy, alcohol injection, radiofrequency thermocoagulation (RFT), or cryosurgery. Transcutaneous ganglion lesions include RFT, chemical lesions by injection of highly concentrated glycerol, and mechanical compression by balloon inflation. Several studies with more than 1 year of follow-up have examined the role of surgical procedures in repairing damage to the gasserian ganglion. The procedures were performed chemically with glycerol injections (72-75), mechanically with balloon compression (76-79), or thermally

with RFT (70,80-82). Although most of the patients reported complete acute pain relief after the lesion procedures, the recurrence rate during follow-up and the incidence of adverse events varied widely.

In the case series by Mohammad-Mohammadi et al. (83), 96 patients underwent 277 procedures to treat TN secondary to MS, including percutaneous glycerin infusion, balloon compression, SRS, RFT, and MVD. Symptoms recurred in 66% of the patients, and 181 procedures were performed for symptom recurrence. Balloon compression was the first procedure to have the highest initial pain-free rate and the longest median pain-free interval, followed by glycerin infusion (83).

Other studies with more than 1 year of follow-up examined the role of SRS in patients with TN of secondary MS (71,84-87). The likelihood of remaining pain-free without resorting to medication after 5 years and the incidence of adverse events are still unclear (32).

In a case series of patients with TN and MS who underwent SRS, only 38% of the patients were still pain-free without medication after 5 years. The incidence of complications, consisting of sensory disturbances of the trigeminal nerve, ranged from 5% to 57% (88). A recent retrospective review of long-term outcomes in 42 patients showed that the incidence rates of cases with pain relief after SRS were 62%, 29%, 22%, and 13% after 1, 3, 5, and 7 years, respectively (89). Retrospective studies have compared the efficacy of SRS with gasserian ganglion surgery (74-90). These studies have shown that patients who underwent gasserian ganglion surgery experience immediate pain relief and no longer need to resort to AI therapies than patients treated with SRS.

In a recent study of a small sample of cases, RFT and SRS originally provided pain relief in 71 cases. Over time, further interventions were needed to achieve satisfactory pain relief in 60 and 29 of the cases with RFT and SRS, respectively (91). MS has long been considered a contraindication of MVD because it affects demyelinating pillars in the central trigeminal pathways (92) or in the REZ of the trigeminal pathway (93).

In the literature, only a few pwMS had undergone MVD for TN, and the results are inconsistent (94,95).

In one series, 5 of 10 patients fared well at a follow-up of 12-39 months. Although the small series and short follow-up time do not allow definitive conclusions, the results suggest that it may be worthwhile not to withhold potential treatment from pwMS (69).

Truini et al. (36) screened 1628 pwMS and found that the incidence of neurovascular compression and its association with demyelinating pontine plaques were higher on the affected side than on the unaffected side (54% vs 0%, p=0.0001). The authors suggested that neurovascular compression with

murine demyelinating plaques in combination may represent a dual mechanism underlying the pathophysiology of TN in pwMS.

Some studies support vascular contraction in MS (69,96,97). Neurovascular contraction may act as an attendant medium leading to focal demyelination of primary afferents near the entrance of the trigeminal root into the pons. This thesis is supported by the finding that severe neurovascular contraction in the trigeminal REZ is noted in most cases during surgery (50-100 of cases with TN secondary to MS) (98-100).

MVD in patients with classic TN results in immediate pain relief in most patients. However, this technique is generally described as less effective in patients with MS-related TN than in patients with classic TN. After 5 years, <50% of patients in the case series described by Broggi et al. (69) and 15% in the case series described by Aria et al. (99) were still pain-free compared with approximately 80% of patients who were pain-free after surgery for classic TN. The rate of adverse events during MVD is very low. In the above two case series, only one patient suffered long-term morbidity (facial nerve palsy). Two studies (100,69) reported issues after MVD and one after partial sensory rhizotomy (PSR) (101) in an aggregate of 77 pwTNMS. After MVD, 73% of cases reported pain relief, whereas in one PSR study, 87% reported pain relief, and the rush rates were 39% after MVD and 21.7% after PSR. Impassiveness occurred in 22/23 cases after PSR, including one with dolorosa anesthesia, and this also occurred in 2/105 cases in the MVD group. Hearing impairment was observed in two cases after MVD.

In six studies (74,83,86-88,102), an aggregate of 180 pwTNMS had undergone SRS. The mean age of 60 years was significantly advanced when compared with that of patients with MVD/ PSR (52 years). Pain was relieved in 83.6% of cases after the procedure; however, 51.1% experienced recurrence during the follow-up period. Facial numbness, loss of sensation, and paresthesias were reported in 11.7% of the patients.

Eight studies have reported the use of percutaneous glycerol rhizotomy in 299 pwTNMS whose mean age was 51 years (73,76,83,103-105). The standard follow-up time was 42 months, 77.3% of the patients had good pain relief after the treatment, and 53.4% experienced recurrence during the follow-up period. In these patients, the median time to recurrence was 20.3 months, which was significantly shorter than that in patients who underwent SRS (30.4 months).

A total of 74 pwTNMS had undergone balloon microcompression (BC) (78,79,83,106), and 58 had undergone RFT (70,81,92,107), with 86.4% of those who underwent BC and 97.8% of those who underwent RFT reporting good pain relief. However, those who underwent BC reported the highest recurrence rate of 67.0%, whereas those who underwent RFT reported the lowest recurrence rate of 27.5%. For all procedures, recurrence

Journal of Multiple Sclerosis Research 2023;3(1):1-8 Petrou et a

was reported in 50% of pwTNMS after 2.5 years, and studies providing comparative data with non-pwTNMS showed better outcomes for the latter. The only non-destructive procedure was MVD, an important neurosurgical procedure for which studies are limited. Destructive (ablative) procedures were frequently reported either in the REZ or at the gasserian ganglion.

Deep-brain stimulation of the posterior hypothalamus can be appraised as an ancillary procedure for resistant first-division TN (108), principally in MS (109). TN after failed MVD, significant medical multimorbidity, and MS are generally recommended to undergo gamma knife radiosurgery (110).

## Results

Owing to the lack of data, the medical treatment of a patient with pwTNMS is burdensome. It is widely recommended to start with pharmacological therapy and then proceed to surgery. Pharmacological treatment of MS-related TN is demanding because of indigent drug tolerance and lack of evidence-based information (96). CBZ or OXC is the first-line drug, and second-line drugs include lamotrigine, baclofen, gabapentin, and pregabalin (111,112).

If medications cannot control the pain, the physician should consider surgical options. Surgical procedures include surgical removal of peripheral lesions distal to the ganglion, percutaneous gasserian ganglion surgery, SRS, and MVD in the posterior fossa (69-71). These procedures are usually well tolerated; however, none of these methods have ever been supported by studies adequately (113).

Studies of surgical procedures in patients with MS-related TN did not describe in detail short-term and long-term outcomes. In general, both percutaneous and surgical interventions are less effective in terms of postoperative pain enhancement and sustained pain relief rates (23,24,32,83,36).

# Discussion

MS is one of the most common chronic neurological conditions; however, its cause is unknown, and its course is unpredictable (114).

TN is characterized by unilateral, touch-induced, brief, ferocious shock-like pain in one or more parts of the trigeminal nerve. Secondary TN in MS is characterized, like classical and idiopathic TN, by unforeseen, generally unilateral, brief, knife- or electric shock-induced, recurrent pain with a distribution consistent with one or more parts of the fifth cranial nerve (43). Established knowledge assumes that MS-related TN is associated with demyelinating pontine plaques.

Initiating pharmacological therapy, followed by surgery, is widely recommended. CBZ or OXC is the first-line drug, and second-line drugs include lamotrigine, baclofen, gabapentin, and pregabalin (111,112). The drugs should be administered slowly, the dosage should be increased gradually, and the patient should be monitored for side effects and possible worsening of existing MS symptoms (115). If medications cannot control the pain, the physician should consider surgical options. Surgical procedures include surgical removal of peripheral lesions distal to the ganglion, percutaneous gasserian ganglion surgery, SRS, and MVD in the posterior fossa (69-71). These procedures are usually well tolerated; however, none of these methods have ever been supported by adequate studies (113).

### Ethics

Peer-review: Externally and internally peer-reviewed.

### **Authorship Contributions**

Concept: C.P., A.D., Design: C.P., A.D., M.A.B., K.P., Data Collection or Processing: C.P., M.A.B., K.P., Analysis or Interpretation: C.P., Literature Search: C.P., Writing: C.P.

Conflict of Interest: The authors declare no conflict of interest.

**Financial Disclosure:** The authors declared that this study received no financial support.

## REFERENCES

- Bjartmar C, Trapp BD. Axonal and neuronal degeneration in multiple sclerosis: mechanisms and functional consequences. Curr Opin Neurol 2001;14:271-278.
- Yorkson KM, Klanser ER, Swanson KM. Qualitative Study of the Experiences on Individuals with Multiple Sclerosis. American Journal of Speech-Language Pathology. 2001;10:126-137.
- 3. Wallin MT, Wilken JA, Kane R. Cognitive dysfunction in multiple sclerosis: Assessment, imaging, and risk factors. J Rehabil Res Dev 2006;43:63-72.
- 4. Murray TJ. Multiple sclerosis: The history of a disease. New York, NY: Demos Medical Publishing, 2004.
- 5. National Multiple Sclerosis Society. (n.d.). Fact sheet on multiple sclerosis. Available from: http://www.nationalmssociety.org/What-is-MS/MS-FAQ-s
- Cook S D. (Ed). Handbook of multiple sclerosis. 4th edition, New York, NY: Marcel Dekker, 2006.
- Lumsden CE. The neuropathology of multiple sclerosis. In Vinken PJ, Bruyn GW (Eds.), Handbook of clinical neurology (Vol. 9, Multiple sclerosis and other demyelinating diseases (pp. 217–309). New York, NY: Elsevier.
- Galetta SL, Markowitz C, Lee AG. Immunomodulatory agents for the treatment of relapsing multiple sclerosis: a systematic review. Arch Intern Med 2002;162:2161-2169.
- Goodin DS, Arnason BG, Coyle PK, Frohman EM, Paty DW; Therapeutics and Technology Assessment Subcommittee of the American Academy of Neurology. The use of mitoxantrone (Novantrone) for the treatment of multiple sclerosis: report of the Therapeutics and Technology Assessment Subcommittee of the American Academy of Neurology. Neurology 2003;61:1332-1338.
- CAMMS223 Trial Investigators; Coles AJ, Compston DA, Selmaj KW, Lake SL, Moran S, Margolin DH, Norris K, Tandon PK. Alemtuzumab vs. interferon beta-1a in early multiple sclerosis. N Engl J Med 2008;359:1786-1801.
- Cohen JA, Coles AJ, Arnold DL, Confavreux C, Fox EJ, Hartung HP, Havrdova E, Selmaj KW, Weiner HL, Fisher E, Brinar VV, Giovannoni G, Stojanovic M, Ertik BI, Lake SL, Margolin DH, Panzara MA, Compston DA; CARE-MS I investigators. Alemtuzumab versus interferon beta 1a as first-line treatment for patients with relapsing-remitting multiple sclerosis: a randomised controlled phase 3 trial. Lancet 2012;380:1819-1828.

- Coles AJ, Twyman CL, Arnold DL, Cohen JA, Confavreux C, Fox EJ, Hartung HP, Havrdova E, Selmaj KW, Weiner HL, Miller T, Fisher E, Sandbrink R, Lake SL, Margolin DH, Oyuela P, Panzara MA, Compston DA; CARE-MS II investigators. Alemtuzumab for patients with relapsing multiple sclerosis after disease-modifying therapy: a randomised controlled phase 3 trial. Lancet 2012;380:1829-1839.
- Giovannoni G, Comi G, Cook S, Rammohan K, Rieckmann P, Soelberg Sørensen P, Vermersch P, Chang P, Hamlett A, Musch B, Greenberg SJ; CLARITY Study Group. A placebo-controlled trial of oral cladribine for relapsing multiple sclerosis. N Engl J Med 2010;362:416-426.
- 14. IASP. IASP taxonomy. Available from: https://www.iasp-pain.org/ terminology?navItemNumber=576. 2019.
- van Hecke O, Austin SK, Khan RA, Smith BH, Torrance N. Neuropathic pain in the general population: a systematic review of epidemiological studies. Pain 2014;155:654-662.
- 16. Finnerup NB, Kuner R, Jensen TS. Neuropathic Pain: From Mechanisms to Treatment. Physiol Rev 2021;101:259-301.
- Baron R, Tölle TR, Gockel U, Brosz M, Freynhagen R. A cross-sectional cohort survey in 2100 patients with painful diabetic neuropathy and postherpetic neuralgia: Differences in demographic data and sensory symptoms. Pain 2009;146:34-40.
- Bouhassira D, Attal N, Fermanian J, Alchaar H, Gautron M, Masquelier E, Rostaing S, Lanteri-Minet M, Collin E, Grisart J, Boureau F. Development and validation of the Neuropathic Pain Symptom Inventory. Pain 2004;108:248-257.
- Scholz J, Finnerup NB, Attal N, Aziz Q, Baron R, Bennett MI, Benoliel R, Cohen M, Cruccu G, Davis KD, Evers S, First M, Giamberardino MA, Hansson P, Kaasa S, Korwisi B, Kosek E, Lavand'homme P, Nicholas M, Nurmikko T, Perrot S, Raja SN, Rice ASC, Rowbotham MC, Schug S, Simpson DM, Smith BH, Svensson P, Vlaeyen JWS, Wang SJ, Barke A, Rief W, Treede RD; Classification Committee of the Neuropathic Pain Special Interest Group (NeuPSIG). The IASP classification of chronic pain for ICD-11: chronic neuropathic pain. Pain 2019;160:53-59.
- Finnerup NB, Attal N, Haroutounian S, McNicol E, Baron R, Dworkin RH, Gilron I, Haanpää M, Hansson P, Jensen TS, Kamerman PR, Lund K, Moore A, Raja SN, Rice AS, Rowbotham M, Sena E, Siddall P, Smith BH, Wallace M. Pharmacotherapy for neuropathic pain in adults: a systematic review and meta-analysis. Lancet Neurol 2015;14:162-173.
- 21. Attal N, Bouhassira D. Translational neuropathic pain research. Pain 2019;160 Suppl 1:S23-S28.
- 22. Finnerup NB. Nonnarcotic Methods of Pain Management. N Engl J Med 2019;380:2440-2448.
- 23. Maarbjerg S, Di Stefano G, Bendtsen L, Cruccu G. Trigeminal neuralgia diagnosis and treatment. Cephalalgia 2017;37:648-657.
- 24. Foley PL, Vesterinen HM, Laird BJ, Sena ES, Colvin LA, Chandran S, MacLeod MR, Fallon MT. Prevalence and natural history of pain in adults with multiple sclerosis: systematic review and meta-analysis. Pain 2013;154:632-642.
- Gatchel RJ, Peng YB, Peters ML, Fuchs PN, Turk DC. The biopsychosocial approach to chronic pain: scientific advances and future directions. Psychol Bull 2007;133:581-624.
- Katusic S, Beard CM, Bergstralh E, Kurland LT. Incidence and clinical features of trigeminal neuralgia, Rochester, Minnesota, 1945-1984. Ann Neurol 1990;27:89-95.
- MacDonald BK, Cockerell OC, Sander JW, Shorvon SD. The incidence and lifetime prevalence of neurological disorders in a prospective communitybased study in the UK. Brain 2000;123:665-676.
- 28. Eller JL, Raslan AM, Burchiel KJ. Trigeminal neuralgia: definition and classification. Neurosurg Focus 2005;18:E3.
- 29. Katusic S, Williams DB, Beard CM, Bergstralh EJ, Kurland LT. Epidemiology and clinical features of idiopathic trigeminal neuralgia and glossopharyngeal neuralgia: similarities and differences, Rochester, Minnesota, 1945-1984. Neuroepidemiology 1991;10:276-281.

- Amatya B, Young J, Khan F. Non-pharmacological interventions for chronic pain in multiple sclerosis. Cochrane Database Syst Rev 2018;12:CD012622.
- Comi G, Filippi M, Rovaris M, Leocani L, Medaglini S, Locatelli T. Clinical, neurophysiological, and magnetic resonance imaging correlations in multiple sclerosis. J Neurol Neurosurg Psychiatry 1998;64(Suppl 1):S21-S25.
- Di Stefano G, Maarbjerg S, Truini A. Trigeminal neuralgia secondary to multiple sclerosis: from the clinical picture to the treatment options. J Headache Pain 2019;20:20.
- Fields HL. Treatment of trigeminal neuralgia. N Engl J Med. 1996;334:1125-1126.
- 34. Love S, Coakham HB. Trigeminal neuralgia: pathology and pathogenesis. Brain 2001;124:2347-2360. Erratum in: Brain 2002;125:687.
- 35. McMillan R. Trigeminal Neuralgia A Debilitating Facial Pain. Rev Pain 2011;5:26-34.
- Truini A, Prosperini L, Calistri V, Fiorelli M, Pozzilli C, Millefiorini E, Frontoni M, Cortese A, Caramia F, Cruccu G. A dual concurrent mechanism explains trigeminal neuralgia in patients with multiple sclerosis. Neurology 2016;86:2094-2099.
- Obermann M. Recent advances in understanding/managing trigeminal neuralgia. F1000Res 2019;8:F1000 Faculty Rev-505.
- Jones MR, Urits I, Ehrhardt KP, Cefalu JN, Kendrick JB, Park DJ, Cornett EM, Kaye AD, Viswanath O. A Comprehensive Review of Trigeminal Neuralgia. Curr Pain Headache Rep 2019;23:74.
- Spina A, Mortini P, Alemanno F, Houdayer E, Iannaccone S. Trigeminal Neuralgia: Toward a Multimodal Approach. World Neurosurg 2017;103:220-230.
- 40. Godazandeh K, Martinez Sosa S, Wu J, Zakrzewska JM. Trigeminal neuralgia: Comparison of characteristics and impact in patients with or without multiple sclerosis. Mult Scler Relat Disord 2019;34:41-46.
- 41. Xu R, Xie ME, Jackson CM. Trigeminal Neuralgia: Current Approaches and Emerging Interventions. J Pain Res 2021;14:3437-3463.
- Headache Classification Committee of the International Headache Society (IHS). The International Classification of Headache Disorders, 3rd edition (beta version). Cephalalgia 2013;33:629-808.
- Cruccu G, Finnerup NB, Jensen TS, Scholz J, Sindou M, Svensson P, Treede RD, Zakrzewska JM, Nurmikko T. Trigeminal neuralgia: New classification and diagnostic grading for practice and research. Neurology 2016;87:220-228.
- Maarbjerg S, Gozalov A, Olesen J, Bendtsen L. Trigeminal neuralgia--a prospective systematic study of clinical characteristics in 158 patients. Headache 2014;54:1574-1582.
- Cruccu G, Biasiotta A, Galeotti F, Iannetti GD, Truini A, Gronseth G. Diagnostic accuracy of trigeminal reflex testing in trigeminal neuralgia. Neurology 2006;66:139-141.
- Di Stefano G, Maarbjerg S, Nurmikko T, Truini A, Cruccu G. Triggering trigeminal neuralgia. Cephalalgia 2018;38:1049-1056.
- Hooge JP, Redekop WK. Trigeminal neuralgia in multiple sclerosis Neurology 1995;45:1294-1296.
- Jensen TS, Rasmussen P, Reske-Nielsen E. Association of trigeminal neuralgia with multiple sclerosis: clinical and pathological features. Acta Neurol Scand 1982;65:182-189.
- Solaro C, Brichetto G, Amato MP, Cocco E, Colombo B, D'Aleo G, Gasperini C, Ghezzi A, Martinelli V, Milanese C, Patti F, Trojano M, Verdun E, Mancardi GL; PalMS Study Group. The prevalence of pain in multiple sclerosis: a multicenter cross-sectional study. Neurology 2004;63:919-921.
- Martinelli Boneschi F, Colombo B, Annovazzi P, Martinelli V, Bernasconi L, Solaro C, Comi G. Lifetime and actual prevalence of pain and headache in multiple sclerosis. Mult Scler 2008;14:514-521.
- Solaro C, Cella M, Signori A, Martinelli V, Radaelli M, Centonze D, Sica F, Grasso MG, Clemenzi A, Bonavita S, Esposito S, Patti F, D'Amico E, Cruccu G, Truini A; Neuropathic Pain Special Interest Group of the Italian Neurological

Society. Identifying neuropathic pain in patients with multiple sclerosis: a cross-sectional multicenter study using highly specific criteria. J Neurol 2018;265:828-835.

- Cruccu G, Biasiotta A, Di Rezze S, Fiorelli M, Galeotti F, Innocenti P, Mameli S, Millefiorini E, Truini A. Trigeminal neuralgia and pain related to multiple sclerosis. Pain 2009;143:186-191.
- Cruccu G, Gronseth G, Alksne J, Argoff C, Brainin M, Burchiel K, Nurmikko T, Zakrzewska JM; American Academy of Neurology Society; European Federation of Neurological Society. AAN-EFNS guidelines on trigeminal neuralgia management. Eur J Neurol 2008;15:1013-1028.
- D'Aleo G, Sessa E, Di Bella P, Rifici C, Restivo DA, Bramanti P. Topiramate modulation of R3 nociceptive reflex in multiple sclerosis patients suffering paroxysmal symptoms. J Neurol 2001;248:996-999.
- 55. DMKG study group. Misoprostol in the treatment of trigeminal neuralgia associated with multiple sclerosis. J Neurol 2003;250:542-545.
- Espir ML, Millac P. Treatment of paroxysmal disorders in multiple sclerosis with carbamazepine (Tegretol). J Neurol Neurosurg Psychiatry 1970;33:528-531.
- Leandri M, Lundardi G, Inglese M, Messmer-Uccelli M, Mancardi GL, Gottlieb A, Solaro C. Lamotrigine in trigeminal neuralgia secondary to multiple sclerosis. J Neurol 2000;247:556-558.
- Lunardi G, Leandri M, Albano C, Cultrera S, Fracassi M, Rubino V, Favale E. Clinical effectiveness of lamotrigine and plasma levels in essential and symptomatic trigeminal neuralgia. Neurology 1997;48:1714-1717.
- Pfau G, Brinkers M, Treuheit T, Kretzschmar M, Sentürk M, Hachenberg T. Misoprostol as a therapeutic option for trigeminal neuralgia in patients with multiple sclerosis. Pain Med 2012;13:1377-1378.
- 60. Ramsaransing G, Zwanikken C, De Keyser J. Worsening of symptoms of multiple sclerosis associated with carbamazepine. BMJ 2000;320:1113.
- 61. Reder AT, Arnason BG. Trigeminal neuralgia in multiple sclerosis relieved by a prostaglandin E analogue. Neurology 1995;45:1097-1100.
- 62. Solaro C, Boehmker M, Tanganelli P. Pregabalin for treating paroxysmal painful symptoms in multiple sclerosis: a pilot study. J Neurol 2009;256:1773-1774.
- Solaro C, Lunardi GL, Capello E, Inglese M, Messmer Uccelli M, Uccelli A, Mancardi GL. An open-label trial of gabapentin treatment of paroxysmal symptoms in multiple sclerosis patients. Neurology 1998;51:609-611.
- 64. Solaro C, Messmer Uccelli M, Uccelli A, Leandri M, Mancardi GL. Low-dose gabapentin combined with either lamotrigine or carbamazepine can be useful therapies for trigeminal neuralgia in multiple sclerosis. Eur Neurol 2000;44:45-48.
- Solaro CM, Ferriero G. Refactory Trigeminal Neuralgia successfully treated by combination therapy (Pregabalin plus Lamotrigine). Mult Scler Relat Disord 2018;25:165-166.
- Zvartau-Hind M, Din MU, Gilani A, Lisak RP, Khan OA. Topiramate relieves refractory trigeminal neuralgia in MS patients. Neurology 2000;55:1587-1588.
- Attal N, Cruccu G, Baron R, Haanpää M, Hansson P, Jensen TS, Nurmikko T. EFNS guidelines on the pharmacological treatment of neuropathic pain: 2010 revision. Eur J Neurol 2010;17:1113-e1188.
- 68. Pöllmann W, Feneberg W. Current management of pain associated with multiple sclerosis. CNS Drugs 2008;22:291-324.
- Broggi G, Ferroli P, Franzini A, Nazzi V, Farina L, La Mantia L, Milanese C. Operative findings and outcomes of microvascular decompression for trigeminal neuralgia in 35 patients affected by multiple sclerosis. Neurosurgery 2004;55:830-838; discussion 838-839.
- Berk C, Constantoyannis C, Honey CR. The treatment of trigeminal neuralgia in patients with multiple sclerosis using percutaneous radiofrequency rhizotomy. Can J Neurol Sci 2003;30:220-223.
- Rogers CL, Shetter AG, Ponce FA, Fiedler JA, Smith KA, Speiser BL. Gamma knife radiosurgery for trigeminal neuralgia associated with multiple sclerosis. J Neurosurg 2002;97:529-532.

- 72. Dieckmann G, Veras G, Sogabe K. Retrogasserian glycerol injection or percutaneous stimulation in the treatment of typical and atypical trigeminal pain. Neurol Res 1987;9:48-49.
- Kondziolka D, Lunsford LD, Bissonette DJ. Long-term results after glycerol rhizotomy for multiple sclerosis-related trigeminal neuralgia. Can J Neurol Sci 1994;21:137-140.
- Mathieu D, Effendi K, Blanchard J, Séguin M. Comparative study of Gamma Knife surgery and percutaneous retrogasserian glycerol rhizotomy for trigeminal neuralgia in patients with multiple sclerosis. J Neurosurg 2012;117 Suppl:175-180.
- Pickett GE, Bisnaire D, Ferguson GG. Percutaneous retrogasserian glycerol rhizotomy in the treatment of tic douloureux associated with multiple sclerosis. Neurosurgery 2005;56:537-545; discussion 537-545.
- Bender MT, Pradilla G, Batra S, See AP, James C, Pardo CA, Carson BS, Lim M. Glycerol rhizotomy and radiofrequency thermocoagulation for trigeminal neuralgia in multiple sclerosis. J Neurosurg 2013;118:329-336.
- Kouzounias K, Schechtmann G, Lind G, Winter J, Linderoth B. Factors that influence outcome of percutaneous balloon compression in the treatment of trigeminal neuralgia. Neurosurgery 2010;67:925-934; discussion 934.
- Martin S, Teo M, Suttner N. The effectiveness of percutaneous balloon compression in the treatment of trigeminal neuralgia in patients with multiple sclerosis. J Neurosurg 2015 Dec;123:1507-1511.
- Montano N, Papacci F, Cioni B, Di Bonaventura R, Meglio M. Percutaneous balloon compression for the treatment of trigeminal neuralgia in patients with multiple sclerosis. Analysis of the potentially prognostic factors. Acta Neurochir (Wien) 2012;154:779-783.
- 80. Broggi G, Franzini A. Radiofrequency trigeminal rhizotomy in treatment of symptomatic non-neoplastic facial pain. J Neurosurg 1982;57:483-486.
- Kanpolat Y, Berk C, Savas A, Bekar A. Percutaneous controlled radiofrequency rhizotomy in the management of patients with trigeminal neuralgia due to multiple sclerosis. Acta Neurochir (Wien) 2000;142:685-689; discussion 689-690.
- Tyurnikov VM, Peresedova AV, Gushcha AO, Koval' KV. Experience in the use of high-frequency selective percutaneous rhizotomy in trigeminal neuralgia associated with multiple sclerosis. Zh Vopr Neirokhir Im N N Burdenko 2015;79:34-42.
- Mohammad-Mohammadi A, Recinos PF, Lee JH, Elson P, Barnett GH. Surgical outcomes of trigeminal neuralgia in patients with multiple sclerosis. Neurosurgery 2013;73:941-950; discussion 950.
- Conti A, Pontoriero A, latì G, Esposito F, Siniscalchi EN, Crimi S, Vinci S, Brogna A, De Ponte F, Germanò A, Pergolizzi S, Tomasello F. Frameless Stereotactic Radiosurgery for Treatment of Multiple Sclerosis-Related Trigeminal Neuralgia. World Neurosurg 2017;103:702-712.
- Huang E, Teh BS, Zeck O, Woo SY, Lu HH, Chiu JK, Butler EB, Gormley WB, Carpenter LS. Gamma knife radiosurgery for treatment of trigeminal neuralgia in multiple sclerosis patients. Stereotact Funct Neurosurg 2002;79:44-50.
- Weller M, Marshall K, Lovato JF, Bourland JD, deGuzman AF, Munley MT, Shaw EG, Tatter SB, Chan MD. Single-institution retrospective series of gamma knife radiosurgery in the treatment of multiple sclerosis-related trigeminal neuralgia: factors that predict efficacy. Stereotact Funct Neurosurg 2014;92:53-58.
- Zorro O, Lobato-Polo J, Kano H, Flickinger JC, Lunsford LD, Kondziolka D. Gamma knife radiosurgery for multiple sclerosis-related trigeminal neuralgia. Neurology 2009;73:1149-1154.
- Tuleasca C, Carron R, Resseguier N, Donnet A, Roussel P, Gaudart J, Levivier M, Régis J. Multiple sclerosis-related trigeminal neuralgia: a prospective series of 43 patients treated with gamma knife surgery with more than one year of follow-up. Stereotact Funct Neurosurg 2014;92:203-210.
- Przybylowski CJ, Cole TS, Baranoski JF, Little AS, Smith KA, Shetter AG. Radiosurgery for multiple sclerosis-related trigeminal neuralgia: retrospective review of long-term outcomes. J Neurosurg 2019;131:1583-1590.

- Alvarez-Pinzon AM, Wolf AL, Swedberg HN, Barkley KA, Cucalon J, Curia L, Valerio JE. Comparison of Percutaneous Retrogasserian Balloon Compression and Gamma Knife Radiosurgery for the Treatment of Trigeminal Neuralgia in Multiple Sclerosis. World Neurosurg 2017;97:590-594.
- Holland MT, Teferi N, Noeller J, Swenson A, Smith M, Buatti J, Hitchon PW. Stereotactic radio surgery and radio frequency rhizotomy for trigeminal neuralgia in multiple sclerosis: A single institution experience. Clin Neurol Neurosurg 2017;162:80-84.
- Brisman R. Trigeminal neuralgia and multiple sclerosis. Archives of neurology 1987;44:379-381.
- Lazar ML, Kirkpatrick JB. Trigeminal neuralgia and multiple sclerosis: demonstration of the plaque in an operative case. Neurosurgery 1979;5:711-717.
- Meaney JF, Watt JW, Eldridge PR, Whitehouse GH, Wells JC, Miles JB. Association between trigeminal neuralgia and multiple sclerosis: role of magnetic resonance imaging. J Neurol Neurosurg Psychiatry 1995;59:253-259.
- Resnick DK, Jannetta PJ, Lunsford LD, Bissonette DJ. Microvascular decompression for trigeminal neuralgia in patients with multiple sclerosis. Surg Neurol 1996;46:358-361; discussion 361-362.
- Athanasiou TC, Patel NK, Renowden SA, Coakham HB. Some patients with multiple sclerosis have neurovascular compression causing their trigeminal neuralgia and can be treated effectively with MVD: report of five cases. Br J Neurosurg 2005;19:463-468.
- Eldridge PR, Sinha AK, Javadpour M, Littlechild P, Varma TR. Microvascular decompression for trigeminal neuralgia in patients with multiple sclerosis. Stereotact Funct Neurosurg 2003;81:57-64.
- 98. Truini A, Barbanti P, Pozzilli C, Cruccu G. A mechanism-based classification of pain in multiple sclerosis. J Neurol 2013;260:351-367.
- 99. Ariai MS, Mallory GW, Pollock BE. Outcomes after microvascular decompression for patients with trigeminal neuralgia and suspected multiple sclerosis. World Neurosurg 2014;81:599-603.
- 100. Sandell T, Eide PK. The effect of microvascular decompression in patients with multiple sclerosis and trigeminal neuralgia. Neurosurgery 2010;67:749-753; discussion 753-754.
- 101. Abhinav K, Love S, Kalantzis G, Coakham HB, Patel NK. Clinicopathological review of patients with and without multiple sclerosis treated by partial sensory rhizotomy for medically refractory trigeminal neuralgia: a 12-year retrospective study. Clin Neurol Neurosurg 2012;114:361-365.
- Taich ZJ, Goetsch SJ, Monaco E, Carter BS, Ott K, Alksne JF, Chen CC. Stereotactic Radiosurgery Treatment of Trigeminal Neuralgia: Clinical Outcomes and Prognostic Factors. World Neurosurg 2016;90:604-612.e11.

- Dieckmann G, Bockermann V, Heyer C, Henning J, Roesen M. Five-and-ahalf years' experience with percutaneous retrogasserian glycerol rhizotomy in treatment of trigeminal neuralgia. Appl Neurophysiol 1987;50:401-413.
- Linderoth B, Håkanson S. Paroxysmal facial pain in disseminated sclerosis treated by retrogasserian glycerol injection. Acta Neurol Scand 1989;80:341-346.
- 105. Mallory GW, Atkinson JL, Stien KJ, Keegan BM, Pollock BE. Outcomes after percutaneous surgery for patients with multiple sclerosis-related trigeminal neuralgia. Neurosurgery 2012;71:581-586; discussion 586.
- Teo MK, Suttner NJ. Effective management of lower divisional pain in trigeminal neuralgia using balloon traction. Br J Neurosurg 2015;29:343-346.
- 107. Fraioli B, Esposito V, Guidetti B, Cruccu G, Manfredi M. Treatment of trigeminal neuralgia by thermocoagulation, glycerolization, and percutaneous compression of the gasserian ganglion and/or retrogasserian rootlets: long-term results and therapeutic protocol. Neurosurgery 1989;24:239-245.
- 108. Cordella R, Franzini A, La Mantia L, Marras C, Erbetta A, Broggi G. Hypothalamic stimulation for trigeminal neuralgia in multiple sclerosis patients: efficacy on the paroxysmal ophthalmic pain. Mult Scler 2009;15:1322-1328.
- 109. Franzini A, Messina G, Cordella R, Marras C, Broggi G. Deep brain stimulation of the posteromedial hypothalamus: indications, long-term results, and neurophysiological considerations. Neurosurg Focus 2010;29:E13.
- 110. Pollock BE. Surgical management of medically refractory trigeminal neuralgia. Curr Neurol Neurosci Rep 2012;12:5-131.
- 111. Zakrzewska JM, Linskey ME. Trigeminal neuralgia. BMJ 2015;350:h1238.
- 112. Yang XS, Li ST, Zhong J, Zhu J, Du Q, Zhou QM, Jiao W, Guan HX. Microvascular decompression on patients with trigeminal neuralgia caused by ectatic vertebrobasilar artery complex: technique notes. Acta Neurochir (Wien) 2012;154:793-797; discussion 797.
- 113. Leandri M. Therapy of trigeminal neuralgia secondary to multiple sclerosis. Expert Rev Neurother 2003;3:661-671.
- 114. Barrera MA. The effect of a single bout of physical exertion on expressive language and word finding in individuals with Multiple Sclerosis. City University of New York 2017.
- 115. Zakrzewska JM, Wu J, Brathwaite TS. A Systematic Review of the Management of Trigeminal Neuralgia in Patients with Multiple Sclerosis. World Neurosurg 2018;111:291-306.